#### **Musculoskeletal Infections Update**

Patty W. Wright, MD, FIDSA Professor of Medicine, Division of Infectious Diseases Chief of Staff for Adult Ambulatory Services for Davidson County Vanderbilt University School of Medicine

September 2021



 To discuss recent research in the treatment, diagnosis, and prevention of musculoskeletal infections

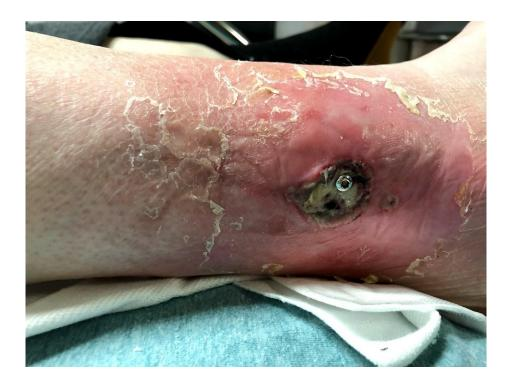



- Musculoskeletal infections are unfortunately common
- Range from mild to life and limb threatening
- Place an immense burden on healthcare resources
- Result in loss of function and productivity
- Often require multidisciplinary team to treat effectively

# Outline

#### Pediatrics

- Osteoarticular Infections
- Kingella kingae
- Hand
  - Flexor Tenosynovitis
  - Deep Infections
  - Open Fractures
  - Surgical Site Infection (SSI)
- Trauma
  - Open Fractures

#### Spine

- Native Spine
- SSI
- Total Joint Arthroplasty
  - PJI Diagnosis, Treatment, Prevention

## **Pediatrics**

- Metaphysis of children uniquely susceptible to hematogenous seeding
- 30% report history of trauma
- Staph aureus most common organism
- Missed or delayed diagnosis can have devastating long term sequalae

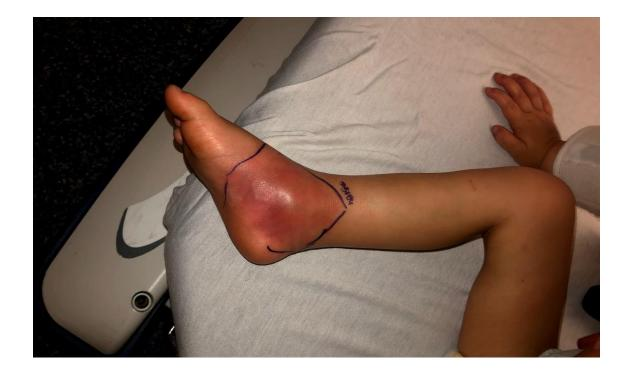

#### **Pediatrics**

- Osteoarticular infections
  - MRSA associated with more surgical procedures, more complications, longer hospital stays, and more ICU admissions when compared to MSSA
  - Patients discharged on PO antibiotics not more likely to have complications related to infections than those discharged on IV
    - In this study those discharged on PO less likely to have MRSA
  - Admissions for osteoarticular infections at one hospital decreased by 35% since introduction of pneumococcal vaccination
    - Decreased by 87% for osteoarticular disease caused by vaccine serotypes

## **Pediatrics**

- Kingella kingae is an emerging pathogen in patients 6 months – 4 years old
- Children with K. kingae osteoarticular infection 38 times more likely to have oropharyngeal carriage of K. kingae
- Risk for K. kingae associated with presence of rhinovirus

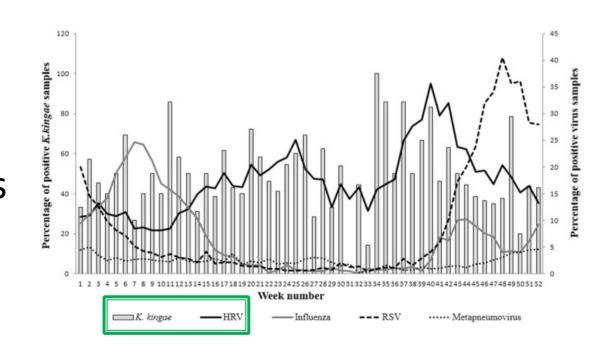

#### Hand

- Flexor Tenosynovitis
- Deep Infections
- Surgical Site Infections
- Open Fractures

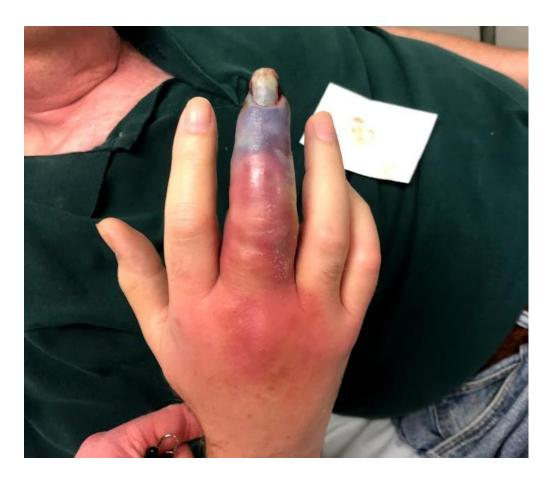

#### **Flexor Tenosynovitis**

- Deep infection of flexor tendon sheath
- Kanavels Signs
  - Fusiform swelling
  - Tenderness over flexor tendon sheath
  - Pain with passive extension
  - Digit held in flexed posture
- Kanavels signs are sensitive (71%) but not specific
- Can be polymicrobial, but most common pathogens are Staphylococcus and Streptococcus

### **Flexor Tenosynovitis**

- Treatment for flexor tenosynovitis includes antibiotic therapy and surgical debridement
- Delay in antibiotic therapy or infection due to Staph aureus associated with worse outcomes
  - Treat hospitalized patients with IV Vancomycin plus PO Quinolone or IV Ceftriaxone
    - Use Ceftriaxone if suspect gonorrhea
- 90% of patients with flexor tenosynovitis will require more than one debridement

#### Hand Deep Infection

- Can be caused by common pathogens like Staph/Strep
- Atypical infections such as *Mycobacterium tuberculosis* (TB), nontuberculous mycobacteria, and fungi also seen
  - Associated with delayed diagnosis
    - Delay of greater than 4 months associated with treatment failure
  - Some studies show that half of cases occur in healthy individuals with no obvious portal of entry or causative event
  - Treat with antimicrobials and surgery
  - Ultimately outcomes similar between immunocompromised and immunocompetent patients

# **Hand Deep Infection**

- Order AFB cultures if...
  - Significant immunosuppression
  - Chronic or indolent infections
  - Infection not responding to antibacterials
  - Prior history of mycobacterial infection

- Consider fungal cultures if...
  - Prior open trauma
  - Significant immunosuppression
  - Chronic or indolent infections
  - Infection not responding to antibacterials
  - A prior history of fungal infections

### **Hand Deep Infection**

- Patients with poorly controlled diabetes more likely to have deep infections and at risk for:
  - Requiring repeat debridement
  - Amputations
  - Osteomyelitis
  - Septic arthritis
  - Necrotizing fasciitis
  - Polymicrobial infections

## Hand Surgical Site Infection

- SSI after Carpal Tunnel Surgery has been shown to be .4% regardless of where performed
  - Equivalent infection rates if done in ED, office, procedure room, or OR
- Risk Factors for SSI include: young age, male sex, BMI >30, tobacco and alcohol use, peripheral vascular disease, chronic disease of kidney, liver, or lung, depression, and poorly controlled diabetes

### Hand Surgical Site Infection

- Werner, et. al
  - Retrospective study
  - 7958 pts with diabetes who underwent open Carpal Tunnel Release (CTR)
  - Patients with an Hbg A1c > 8 at a significantly increased risk of SSI (p<.001)</li>

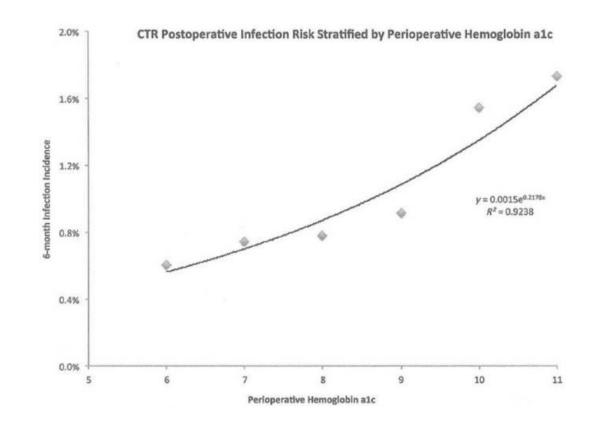

#### **Hand Open Fractures**

- Open hand fractures not associated with greater 30-day infection risk compared with closed fracture
- Operative management of open hand fractures >1 day from presentation not associated with increased risk of infection
- Early antibiotic prophylaxis remains mainstay of open hand fractures
- Data supports decisions to delay debridement and fixation beyond traditionally held 6 hours

#### Trauma

- Open fracture treatment has dominated recent literature
- Often result of high energy trauma
- Signifies extensive soft tissue injury
- Gustillo Classification helps guide treatment and prognosis
- Type 1 infections <1% compared to as high as 30% in Type III

Gustilo classification	Description
Туре І	An open fracture with a wound <1 cm long and clean.
Type II	An open fracture with a laceration >1 cm long without extensive soft tissue damage, flaps, or avulsions.
Type III	Massive soft tissue damage, compromised vascularity, severe wound contamination, marked fracture instability.
Type IIIA	Adequate soft tissue coverage of fracture despite extensive soft tissue laceration or flaps, or high- energy trauma irrespective of the size of the wound.
Type IIIB	Extensive soft tissue injury loss with periosteal strippingand bone exposure; usually associated with massive contamination.
Type IIIC	Open fracture associated with arterial injury requiring repair.

#### Long Bone Open Fractures

- Treatment of open fractures evolving paradigm
- Treatment begins as soon as patient presents to ED
- Early antibiotic administration important especially for severe open injuries
- 24-48hr antibiotic regimens equivalent outcomes to >72hr antibiotic regimens

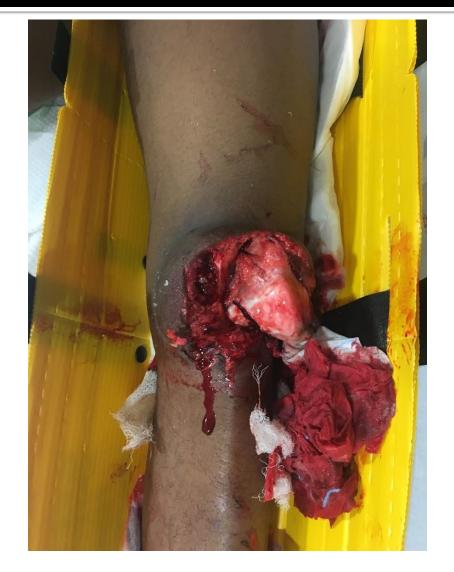

#### **Open Long Bone Fractures**

- Debridement essential for open fractures
- Low pressure irrigation results in lower infection rates compared to pulsatile lavage
- Hydrojet or ultrasonic devices have been demonstrated to scatter over operative field
- New data favors early closure of wounds over delayed closure
- Coverage by 7 days results in better outcomes

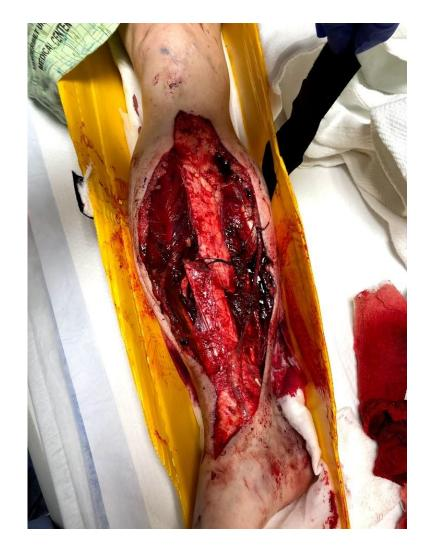

#### A Word on Negative Pressure Wound Therapy

- Grant-Freemantle, et al
  - Level 1 Meta-Analysis
  - Compared NPWT with conventional dressing
  - Primary outcome of interest was deep infection
  - 9 studies and 1095 patients
  - Found significantly decreased rates of deep infection in patients with open fractures treated with NPWT
    - Decreased rates of flap failure due to infection

### **Local Antibiotics**

- Renewed interest in using local abx in open fracture treatment
- Can consider combination systemic and local antibiotics in a carrier like polymethylmethacrylate or calcium sulfate beads, gels, or aqueous solutions
- Antibiotics can also be placed directly in the wound via Vancomycin or Tobramycin powder
  - Use topical Tobramycin with caution in patients with renal insufficiency
- Standardized use in open fractures still needs further investigation

#### Vancomycin Powder

- Commonly used local antibiotic
- Extensive spine literature demonstrating its effectiveness at decreasing rates of infection
- In rat models: very high levels in local tissue initially, but undetectable at 96hrs after administration

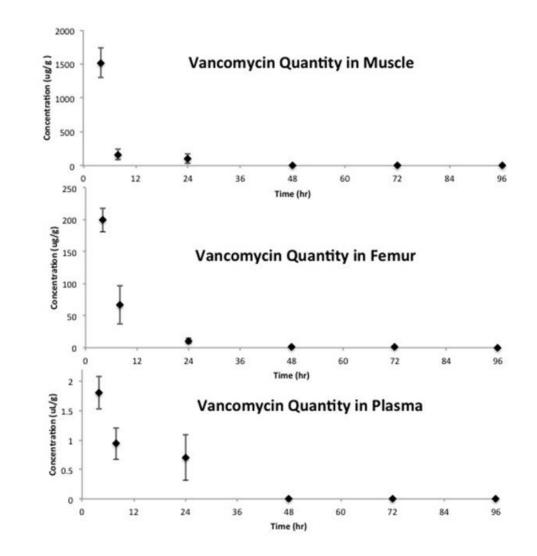

#### Vancomycin Powder

Patients who received intraoperative vancomycin more likely to have gram negative or polymicrobial SSI Increased risk of culturenegative fluid collection No increased risk of vancomycin resistant organisms

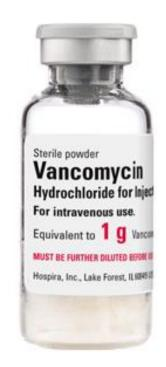

#### Vancomycin Powder

- Questionable benefits outside of spine
- No benefit in acetabulum ORIF
- Studies show decreased risk of PJI after total knee arthroplasty, however:
  - Questions about confounding variable
  - Possible increase in sterile wound complications
  - Authors agree that more study is needed to determine efficacy in preventing PJI

## Spine

- Both native spine infections and surgical site infections can cause neurologic deficits and life-long sequelae
- Current research focusing on prevention, diagnosis, and treatment

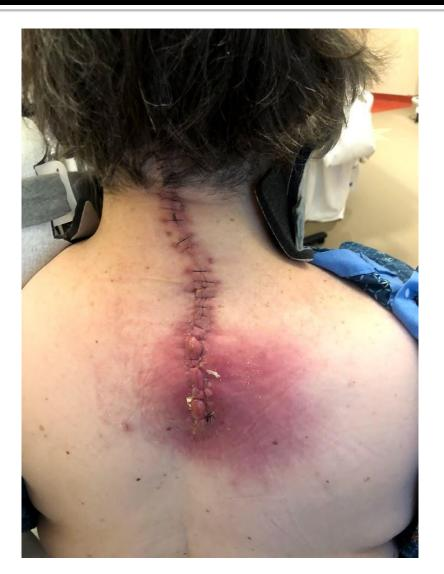

## **Native Spine Infections**

- MRI remains gold standard but new data suggests PET may have similar sensitivity/specificity and can help identify other areas of infection
- Identification of organism very important
- CT guided biopsy identified pathogen in only 33% of cases
  - Open biopsy much better yield (91%)
- High degree of concordance between blood cultures and spine biopsy cultures
- Debate over treatment
  - Some new evidence suggests that antibiotics + surgery to drain epidural or paravertebral abscess are protective against pain and disability at 12 months

# **Post-op Spine Infections**

- Usually occur within 3 months of index procedure
- Infection increases risk of failure of fusion up to 12 fold
- Retention of implants and MRSA infection independent risk factors for treatment failure
  - Use of rifampin when hardware retained protective against failure

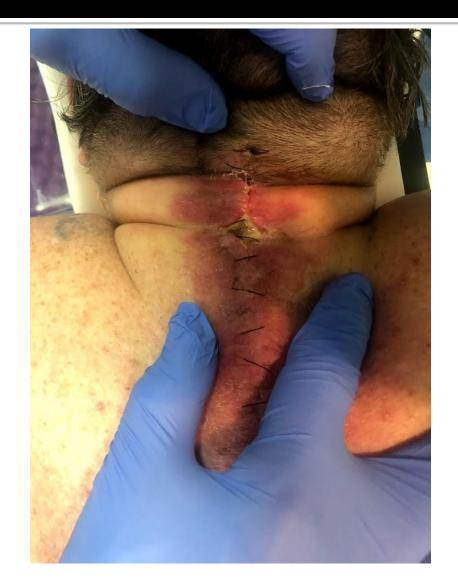

#### **Post-op Spine Infections**

- Prevention is key
- Recent study identified 5 preventative techniques:
  - Intrawound vancomycin powder
  - Dilute betadine irrigation
  - Preoperative chlorhexidine scrubs
  - Preoperative nasal screening and decolonization of S. aureus
  - Perioperative antibiotic administration

#### **Post-op Spine Infections**

#### Tomov, et al

- Single center study implemented 5 techniques
- Saw a decrease in surgical site infections for laminectomy and fusions
- Authors argue that trend of decreasing infections demonstrates that these simple, cost-effective interventions can decrease the rate of spine infections

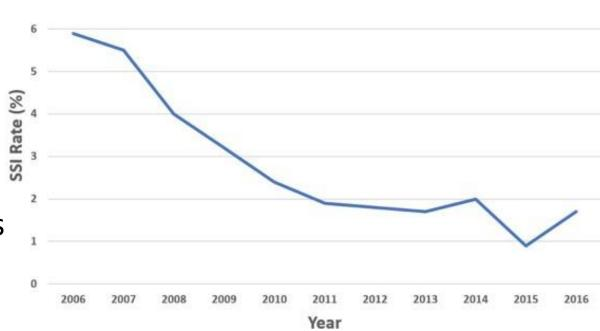

## **Prosthetic Joint Infection (PJI)**

- Increasingly important as number of total joint replacements continues to rise precipitously and with it associated costs
  - Predicted 1.26M TKA and 635K THA by 2030
  - Cost of PJI approaching 2 billion yearly
- Presents a huge burden on the healthcare system and patients

#### **Prosthetic Joint Infection**

- Rate of PJI remains largely unchanged over last 15 years
- Important to discern between acute and chronic infection, which present and are treated differently

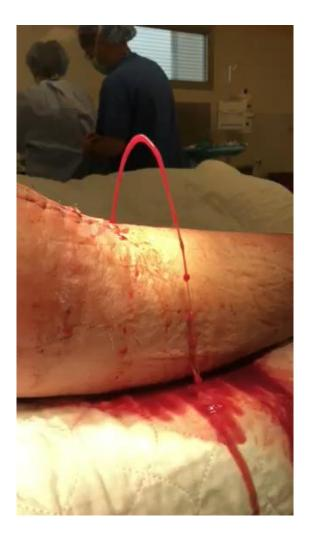

## **Acute Prosthetic Joint Infection**

- Defined as <90 days post op by CDC</p>
- Confined to joint space
- No bone-implant interface invasion
- Stereotypical red, hot, swollen knee
  - Fevers, increasing erythema, wound drainage
- No biofilm formation

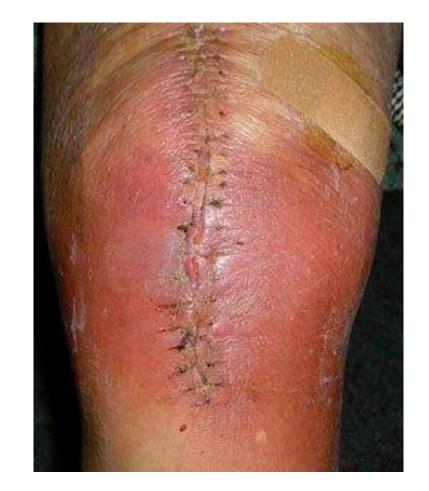

### Acute Hematogenous PJI

- Similar presentation to acute PJI
- Same diagnostic criteria
- Can occur anytime post op
- Symptoms present <10-14 days</p>
  - Fevers, chills, rapidly progressive pain/inability to bear weight
- No biofilm formation

# **Chronic PJI**

- Greater than 3 months post op
- Longer duration of symptoms
  - >2-4 weeks
- Biofilm has formed
- Invasion of bone/implant interface

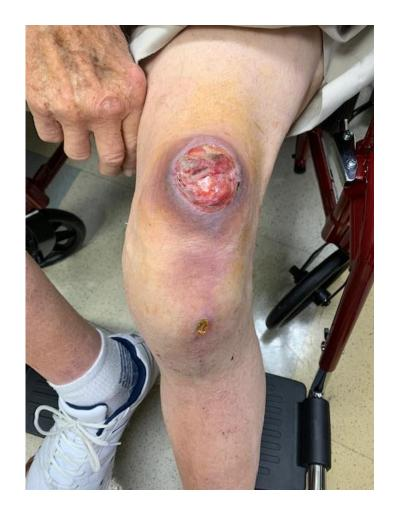

# **Diagnosing PJI**

#### Evaluation

- Acute post-op infection
  - Fevers, increasing erythema, prolonged wound drainage
- Acute hematogenous infection
  - Fevers, chills, rapidly progressive pain/inability to bear weight
- Chronic
  - Draining sinus
  - Pain, recurrent effusions, refractory stiffness
  - Component loosening/dislocation on x-ray

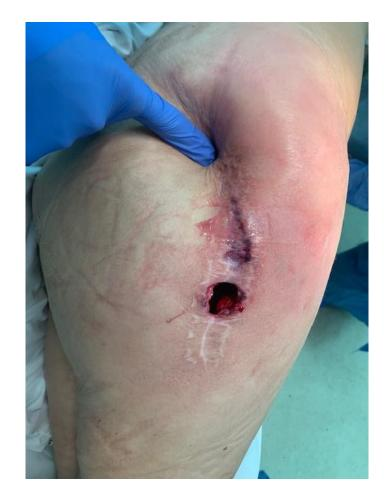

# **Diagnosing PJI**

- Work has been done to develop better yield from cultures as well as develop biomarkers for diagnosis
- Alpha Defensin has been shown to be the most accurate biomarker currently available
  - 90% sensitivity and 95% specificity
- Use of saline solution lavage has been demonstrated to be beneficial in dry taps
  - Both for cultures and %PMN's

# **Current Criteria for Diagnosing PJI**

- 2018 ICM/MSIS Criteria
- Simplified thresholds from previous criteria
  - 3000 PMN's on aspirate for chronic
  - 10,000 PMN's for acute infection (first 6 weeks)
  - CRP >1 mg/dl, ESR >30,
    %PMN>80%
- Added Alpha Defensin as criterion

Major criteria (at least one of the following)	Decision	ď
Two positive cultures of the same organism		
Sinus tract with evidence of communication to the joint or visualization of the prosthesis	Infected	

		Minor Criteria	Score	Decision
Serum	Ę	Elevated CRP or D-Dimer	2	≥6 Infected 2-5 Possibly Infected*
	5	Elevated ESR	1	
	1	Elevated Synovial WBC or LE (++)	3	
Synovial	Mal	Positive Alpha-defensin	3	
	Syno	Elevated Synovial PMN %	2	0-1 Not Infected
	1	Elevated Synovial CRP	1	

	*Inconclusive pre-op score <u>or</u> dry tap	Score	Decision
Postoperative Diagnosis	Preoperative score		≥6 Infected
	Positive Histology	3	
	Positive Purulence	3	4-5 Inconclusive**
	Positive Single Culture	2	≤3 Not Infected

\* For patients with inconclusive minor criteria, operative criteria can also be used to fulfill definition for PJI for PJI.

\*\*Consider further molecular diagnostics such as Next-generation sequencing.

#### <u>Fig. 2</u>

The 2018 validated and score-based ICM definition for PJI [15] (Reprinted with permission from "The 2018 Definition of Periprosthetic Hip and Knee Infection: An Evidence-Based and Validated Criteria." The Journal of Arthroplasty. Elsevier; 2018; License Number 4332741333898)

#### **PJI Treatment**

- Acute Post-op/Acute Hematogenous
  - Irrigation and debridement with liner exchange
  - Targeted IV antibiotic therapy
  - Course of oral antibiotics
- Chronic
  - Gold Standard is 2 stage revision
  - Stage 1 is removal, extensive debridement and irrigation, placement of antibiotic spacer
  - Treat with 6 weeks IV abx, followed by 2 week antibiotic holiday and confirmation of infection free knee by ESR/CRP and aspiration
  - Stage 2: reimplantation
  - Follow reimplantation with 3 months of oral prophylaxis

#### **PJI Future Treatment**

- 1 stage revision for chronic
  PJI a major focus right now
- Done in Europe
- Combines 2 stages into one
  OR day
- Randomized control trial currently underway in the United States

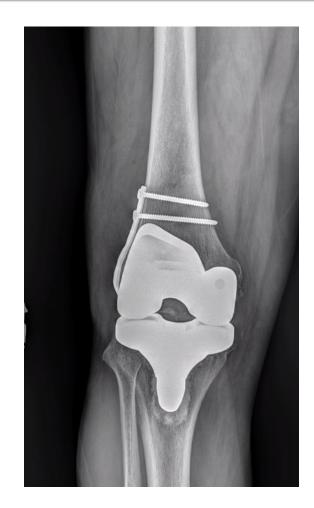

# **1** Stage Revision for PJI

- Involves 2 OR set ups
- Establish culture and sensitivity pre-op
- Step 1 first OR setup
  - Removal of hardware and I&D of soft tissue and bone
  - Intensive irrigation protocol involving 9L of NaCl, H2O2, and dilute betadine
  - Close over a betadine soaked lap
  - Take down drapes and remove first setup

# **1** Stage Revision for PJI

#### Step 2

- Completely new set up with new instruments
- Re-prep and re-drape
- Implant new implants
- Irrigate again with 3L NaCl, H2O2, dilute betadine
- Antibiotic course based on pre-op culture and sensitivity

# **1** Stage Revision for PJI

- Multicenter RCT is ongoing comparing 1 and 2 stage revisions
- Other studies have shown positive results for 1 stage revisions
  - Ji et al showed 89.2% of patients infection free at 58 month follow up
  - Zahra et al showed 10yr infection free survival of 94% of patients
  - Abdelaziz et al showed 89% of patients infection free at mean follow up of 4 years
- Risk factors for failure include
  - Previous revision for PJI
  - Streptococcus and Enterococcus species

# **Risk Factors for PJI**

- Huge body of literature dedicated to identifying risk factors for PJI
  - Increased BMI
  - Uncontrolled diabetes
  - Lower socioeconomic status
  - Pre-op albumin below 3.5mg/dl
  - Previous PJI in a different joint
  - Transfusion
  - Longer surgical time
  - Foley catheter use

- Equally large body of work gone into preventing infection
- Changing patient modifiable risk factors
- Studies show long term glycemic control important
- Perioperative dexamethasone has been shown to have a significant increase in postoperative glucose levels in diabetics
  - Has not yet been tied to increased rates of infection

- A great deal of effort has gone into studying irrigants
  - One study compared providone-iodine, chlorhexidine, H2O2, Dakins, and chlorine dioxide and their effectiveness in reducing *S. aureus* colonies on common orthopaedic materials
    - Found that H2O2 and providence indine were most effective, removing 97% and 98% of colonies respectively
  - Other studies have shown that chlorhexidine, dilute providene-iodine, and saline solution were effective and safe for infection prevention
  - Real world data on the efficacy of additives, especially dilute providoneiodine, is mixed

- Data supports use of preoperative antibiotics
  - Strong recommendation for pre-op antibiotics
  - Post operative antibiotics not recommended
  - Tan et. Al
    - Large scale metanalysis shows one dose of preop antibiotics as effective as 24 hrs of perioperative antibiotics

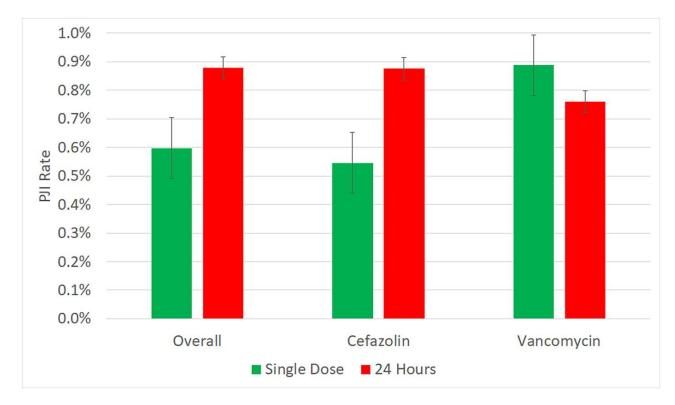

- Multiple studies show that increased length of surgery associated with increased rates of PJI
- Low rates of bacterial burden on OR field in cases less than 120 minutes
- Cases over 90 minutes associated with increased rate of PJI
- Wang et al suggests 25% increase in PJI risk for every 20 additional minutes of OR time

- Data suggest that antibiotic cement is effective for decreasing infection after revision but is mixed on its utility during primary TJA
- Use of a joints hood has no effect on rates of PJI
- Tranexamic acid, which reduces blood loss and transfusion requirements, has been shown to reduce rates of PJI



# Conclusion

- Despite advances, musculoskeletal infections continue to be a burden on patients and the health care system
- Altering modifiable risk factors, strict sterile technique, correct diagnosis, thorough debridement, and appropriate antibiotic selection are essential to combating infection

#### Many Thanks to Dr. Thomas Freeman!



Chief Resident, Vanderbilt Orthopaedic Surgery

#### **Questions?**



#### **References: Pediatrics**

- Davis WT, Gilbert SR. Comparison of methicillin-resistant versus susceptible Staphylococcus aureus pediatric osteomyelitis. J Pediatr Orthop. 2018 May/Jun;38(5):e285-91.
- McNeil JC, Kaplan SL, Vallejo JG. The influence of the route of antibiotic administration, methicillin susceptibility, vancomycin duration and serum trough concentration on outcomes of pediatric Staphylococcus aureus bacteremic osteoarticular infection. Pediatr Infect Dis J. 2017 Jun;36(6):572-7.
- Olarte L, Romero J, Barson W, Bradley J, Lin PL, Givner L, Tan T, Hoffman J, Hultén KG, Mason EÓ, Kaplan SL. Osteoarticular infections caused by Streptococcus pneumoniae in children in the postpneumococcal conjugate vaccine era. Pediatr Infect Dis J. 2017 Dec;36(12):1201-4.
- Gravel J, Ceroni D, Lacroix L, Renaud C, Grimard G, Samara E, Cherkaoui A, Renzi G, Schrenzel J, Manzano S. Association between oropharyngeal carriage of *Kingella kingae* and osteoarticular infection in young children: a case-control study. CMAJ. 2017 Sep 5;189(35):E1107-11.
- Droz N, Enouf V, Bidet P, Mohamed D, Behillil S, Simon AL, Bachy M, Caseris M, Bonacorsi S, Basmaci R. Temporal association between rhinovirus activity and Kingella kingae osteoarticular infections. J Pediatr. 2018 Jan;192:234-239.e2.

## **References: Hand**

- Born TR, Wagner ER, Kakar S. Comparison of open drainage versus closed catheter irrigation for treatment of suppurative flexor tenosynovitis. Hand (N Y). 2017 Nov;12(6):579-84. Epub 2016 Oct 25.
- Mamane W, Lippmann S, Israel D, Ramdhian-Wihlm R, Temam M, Mas V, Pierrart J, Masmejean EH. Infectious flexor hand tenosynovitis: state of knowledge. A study of 120 cases. J Orthop. 2018 May 12;15(2):701-6.
- Kazmers NH, Fryhofer GW, Gittings D, Bozentka DJ, Steinberg DR, Gray BL. Acute deep infections of the upper extremity: the utility of obtaining atypical cultures in the presence of purulence. J Hand Surg Am. 2017 Aug;42(8):663.e1-8. Epub 2017 May 25.
- Sotello D, Garner HW, Heckman MG, Diehl NN, Murray PM, Alvarez S. Nontuberculous mycobacterial infections of the upper extremity: 15-year experience at a tertiary care medical center. J Hand Surg Am. 2018 Apr;43(4):387.e1-8. Epub 2017 Dec 6.
- Sharma K, Pan D, Friedman J, Yu JL, Mull A, Moore AM. Quantifying the effect of diabetes on surgical hand and forearm infections. J Hand Surg Am. 2018 Feb;43(2):105-14. Epub 2017 Dec 12.
- Jagodzinski NA, Ibish S, Furniss D. Surgical site infection after hand surgery outside the operating theatre: a systematic review. J Hand Surg Eur Vol. 2017 Mar;42(3):289-94. Epub 2016 Dec 22.
- Werner BC, Teran VA, Cancienne J, Deal DN. The association of perioperative glycemic control with postoperative surgical site infection following open carpal tunnel release in patients with diabetes. Hand (N Y). 2017 Dec 1;1558944717743594:1558944717743594. Epub 2017 Dec 1.
- Minhas SV, Catalano LW 3rd. Comparison of open and closed hand fractures and the effect of urgent operative intervention. J Hand Surg Am. 2019 Jan;44(1):65.e1-7. Epub 2018 Jun 13.
- Ketonis C, Dwyer J, Ilyas AM. Timing of debridement and infection rates in open fractures of the hand: a systematic review. Hand (N Y). 2017 Mar;12(2):119-26. Epub 2016 Jul 8.

#### **References:** Trauma

- Messner J, Papakostidis C, Giannoudis PV, Kanakaris NK. Duration of administration of antibiotic agents for open fractures: meta-analysis of the existing evidence. Surg Infect (Larchmt). 2017 Nov/Dec;18(8):854-67. Epub 2017 Sep 28.
- Declercq P, Zalavras C, Nijssen A, Mertens B, Mesure J, Quintens J, De Ridder T, Belmans A, Nijs S, Spriet I, Metsemakers WJ. Impact of duration of perioperative antibiotic prophylaxis on development of fracturerelated infection in open fractures. Arch Orthop Trauma Surg. 2021 Feb;141(2):235-43. Epub 2020 May 14.
- Kortram K, Bezstarosti H, Metsemakers WJ, Raschke MJ, Van Lieshout EMM, Verhofstad MHJ. Risk factors for infectious complications after open fractures; a systematic review and meta-analysis. Int Orthop. 2017 Oct;41(10):1965-82. Epub 2017 Jul 25.
- Granick M, Rubinsky L, Parthiban C, Shanmugam M, Ramasubbu N. Dispersion risk associated with surgical debridement devices. Wounds. 2017 Oct;29(10):E88-91.
- Cherubino M, Valdatta L, Tos P, D'Arpa S, Troisi L, Igor P, Corradi F, Khan U. Role of negative pressure therapy as damage control in soft tissue reconstruction for open tibial fractures. J Reconstr Microsurg. 2017 Oct; 33(S 01):S08-13. Epub 2017 Oct 6
- Grant-Freemantle MC, Ryan ÉJ, Flynn SO, Moloney DP, Kelly MA, Coveney EI, O'Daly BJ, Quinlan JF. The effectiveness of negative pressure wound therapy versus conventional dressing in the treatment of open fractures: a systematic review and meta-analysis. J Orthop Trauma. 2020 May; 34(5):223-30. Carver DC, Kuehn SB, Weinlein JC. Role of systemic and local antibiotics in the treatment of open fractures.
- Orthop Clin North Am. 2017 Apr; 48(2):137-53. Epub 2017 Jan 30.

# **References: Vancomycin Powder**

- Working ZM, Frederiksen H, Drew A, Loc-Carrillo C, Kubiak EN. Bone penetrance of locally administered vancomycin powder in a rat femur fracture model. Injury. 2017 Jul;48(7):1459-65. Epub 2017 Apr 21.
- Chotai S, Wright PW, Hale AT, Jones WA, McGirt MJ, Patt JC, Devin CJ. Does intrawound vancomycin application during spine surgery create vancomycin-resistant organism? Neurosurgery. 2017 May 1;80(5):746-53
- Adogwa O, Elsamadicy AA, Sergesketter A, Vuong VD, Mehta AI, Vasquez RA, Cheng J, Bagley CA, Karikari IO. Prophylactic use of intraoperative vancomycin powder and postoperative infection: an analysis of microbiological patterns in 1200 consecutive surgical cases. J Neurosurg Spine. 2017 Sep;27(3):328-34. Epub 2017 Jun 30.
- Patel NN, Guild GN 3rd, Kumar AR. Intrawound vancomycin in primary hip and knee arthroplasty: a safe and cost-effective means to decrease early periprosthetic joint infection. Arthroplast Today. 2018 Sep18;4(4):479-83.
- Winkler C, Dennison J, Wooldridge A, Larumbe E, Caroom C, Jenkins M, Brindley G. Do local antibiotics reduce periprosthetic joint infections? A retrospective review of 744 cases. J Clin Orthop Trauma. 2018 Mar;9(Suppl 1):S34-9. Epub 2017 Aug 24.
- Dial BL, Lampley AJ, Green CL, Hallows R. Intrawound vancomycin powder in primary total hip arthroplasty increases rate of sterile wound complications. Hip Pelvis. 2018 Mar;30(1):37-44. Epub 2018 Mar 5.

# **References: Spine**

- Kouijzer IJE, Scheper H, de Rooy JWJ, Bloem JL, Janssen MJR, van den Hoven L, Hosman AJF, Visser LG, Oyen WJG, Bleeker-Rovers CP, de Geus-Oei LF. The diagnostic value of 18F-FDG-PET/CT and MRI in suspected vertebral osteomyelitis a prospective study. Eur J Nucl Med Mol Imaging. 2018 May;45(5):798-805. Epub 2017 Dec 19.
- Sertic M, Parkes L, Mattiassi S, Pritzker K, Gardam M, Murphy K. The efficacy of computed tomographyguided percutaneous spine biopsies in determining a causative organism in cases of suspected infection: a systematic review. Can Assoc Radiol J. 2019 Feb;70(1):96-103.
- Bae JY, Kim CJ, Kim UJ, Song KH, Kim ES, Kang SJ, Oh MD, Park KH, Kim NJ. Concordance of results of blood and tissue cultures from patients with pyogenic spondylitis: a retrospective cohort study. Clin Microbiol Infect. 2018 Mar;24(3):279-82. Epub 2017 Jul 8.
- Lee YM, Cho OH, Park SY, Moon C, Chong YP, Kim SH, Lee SO, Choi SH, Lee MS, Bae IG, Kim YS, Woo JH, Kang KC, Lee JH, Park KH. Factors associated with sequelae after treatment of hematogenous pyogenic vertebral osteomyelitis. Diagn Microbiol Infect Dis. 2019 May;94(1):66-72. Epub 2018 Dec 4.
- Cho OH, Bae IG, Moon SM, Park SY, Kwak YG, Kim BN, Yu SN, Jeon MH, Kim T, Choo EJ, Lee EJ, Kim TH, Choi SH, Chung JW, Kang KC, Lee JH, Lee YM, Lee MS, Park KH. Therapeutic outcome of spinal implant infections caused by Staphylococcus aureus: a retrospective observational study. Medicine (Baltimore). 2018 Oct;97(40):e1262
- Tomov M, Wanderman N, Berbari E, Currier B, Yaszemski M, Nassr A, Huddleston P, Bydon M, Freedman B. An empiric analysis of 5 counter measures against surgical site infections following spine surgery-a pragmatic approach and review of the literature. Spine J. 2019 Feb;19(2):267-75. Epub 2018 Jun 2.

#### **References: Total Joint**

- Deirmengian, Carl MD1,2; Madigan, John MD2; Kallur Mallikarjuna, Sujith MSRS, MIM2; Conway, Janet MD3; Higuera, Carlos MD4; Patel, Robin MD5 Validation of the Alpha Defensin Lateral Flow Test for Periprosthetic Joint Infection, The Journal of Bone and Joint Surgery: January 20, 2021 - Volume 103 - Issue 2 - p 115-122
- Heckmann ND, Nahhas CR, Yang J, Della Valle CJ, Yi PH, Culvern CN, Gerlinger TL, Nam D. Saline lavage after a "dry tap". Bone Joint J. 2020 Jun;102-B(6\_Supple\_A):138-44.
- Li R, Lu Q, Chai W, Hao LB, Lu SB, Chen JY. Saline solution lavage and reaspiration for culture with a blood culture system is a feasible method for diagnosing periprosthetic joint infection in patients with insufficient synovial fluid. J Bone Joint Surg Am. 2019 Jun 5;101(11):1004-9.
- Ji B, Wahafu T, Li G, Zhang X, Wang Y, Momin M, Cao L. Single-stage treatment of chronically infected total hip arthroplasty with cementless reconstruction: results in 126 patients with broad inclusion criteria. Bone Joint J. 2019 Apr;101-B(4):396-402.
- Zahar A, Klaber I, Gerken AM, Gehrke T, Gebauer M, Lausmann C, Citak M. Ten-year results following one-stage septic hip exchange in the management of periprosthetic joint infection. J Arthroplasty. 2019 Jun;34(6):1221-6. Epub 2019 Feb 20.
- Abdelaziz H, Biewald P, Anastasiadis Ž, Haasper C, Gehrke T, Hawi N, Citak M. Midterm results after tantalum cones in 1-stage knee exchange for periprosthetic joint infection: a single-center study. J Arthroplasty. 2020 Apr;35(4):1084-9. Epub 2019 Nov 15.
- Citak M, Friedenstab J, Abdelaziz H, Suero EM, Zahar A, Salber J, Gehrke T. Risk factors for failure after 1-stage exchange total knee arthroplasty in the management of periprosthetic joint infection. J Bone Joint Surg Am. 2019 Jun 19;101(12):1061-9.
- O'Connell RS, Clinger BN, Donahue EE, Celi FS, Golladay GJ. Dexamethasone and postoperative hyperglycemia in diabetics undergoing elective hip or knee arthroplasty: a case control study in 238 patients. Patient Saf Surg. 2018 Nov 5;12:30
- Godshaw BM, Mehl AE, Shaffer JG, Meyer MS, Thomas LC, Chimento GF. The effects of peri-operative dexamethasone on patients undergoing total hip or knee arthroplasty: is it safe for diabetics? J Arthroplasty. 2019 Apr;34(4):645-9. Epub 2018 Dec 18.

#### **References: Total Joint**

- Ernest EP, Machi AS, Karolcik BA, LaSala PR, Dietz MJ. Topical adjuvants incompletely remove adherent Staphylococcus aureus from implant materials. J Orthop Res. 2018 Jun;36(6):1599-604. Epub 2017 Nov 30.
- Calkins TE, Culvern C, Nam D, Gerlinger TL, Levine BR, Sporer SM, Della Valle CJ. Dilute Betadine lavage reduces the risk of acute postoperative periprosthetic joint infection in aseptic revision total knee and hip arthroplasty: a randomized controlled trial. J Arthroplasty. 2020 Feb;35(2):538-543.e1. Epub 2019 Sep 12.
- Hart A, Hernandez NM, Abdel MP, Mabry TM, Hanssen AD, Perry KI. Povidone-iodine wound lavage to prevent infection after revision total hip and knee arthroplasty: an analysis of 2,884 cases. J Bone Joint Surg Am. 2019 Jul 3;101(13):1151-9.
- Hernandez NM, Hart A, Taunton MJ, Osmon DR, Mabry TM, Abdel MP, Perry KI. Use of povidone-iodine irrigation prior to wound closure in primary total hip and knee arthroplasty: an analysis of 11,738 cases. J Bone Joint Surg Am. 2019 Jul 3;101(13):1144-50.
- Kim CH, Kim H, Lee SJ, Yoon JY, Moon JK, Lee S, Yoon PW. The effect of povidone-iodine lavage in preventing infection after total hip and knee arthroplasties: systematic review and meta-analysis. J Arthroplasty. 2020 Aug;35(8):2267-73. Epub 2020 Mar 7.
- Tan TL, Shohat N, Rondon AJ, Foltz C, Goswami K, Ryan SP, Seyler TM, Parvizi J. Perioperative antibiotic prophylaxis in total joint arthroplasty: a single dose is as effective as multiple doses. J Bone Joint Surg Am. 2019 Mar 6;101(5):429-37.
- Teo BJX, Yeo W, Chong HC, Tan AHC. Surgical site infection after primary total knee arthroplasty is associated with a longer duration of surgery. J Orthop Surg (Hong Kong). 2018 May-Aug;26(2):2309499018785647.
- Anis HK, Sodhi N, Klika AK, Mont MA, Barsoum WK, Higuera CA, Molloy RM. Is operative time a predictor for post-operative infection in primary total knee arthroplasty? J Arthroplasty. 2018 Nov 22:So883-5403(18)31150-1. [Epub ahead of print].
- Wang Q, Goswami K, Shohat N, Aalirezaie A, Manrique J, Parvizi J. Longer operative time results in a higher rate of subsequent periprosthetic joint infection in patients undergoing primary joint arthroplasty. J Arthroplasty. 2019 May;34(5):947-53. Epub 2019 Jan 18.
- King JD, Hamilton DH, Jacobs CA, Duncan ST. The hidden cost of commercial antibiotic-loaded bone cement: a systematic review of clinical results and cost implications following total knee arthroplasty. J Arthroplasty. 2018 Dec;33(12):3789-92. Epub 2018 Aug 13.
- Yazdi H, Klement MR, Hammad M, Inoue D, Xu C, Goswami K, Parvizi J. Tranexamic acid is associated with reduced periprosthetic joint infection after primary total joint arthroplasty. J Arthroplasty. 2020 Mar;35(3):840-4. Epub 2019 Oct 22.