Imaging of Shoulder Trauma

Gregg W. Bean, M.D.
Associate Professor
Director of Emergency Radiology
Department of Radiology
UT Health San Antonio



• I have no financial disclosures.

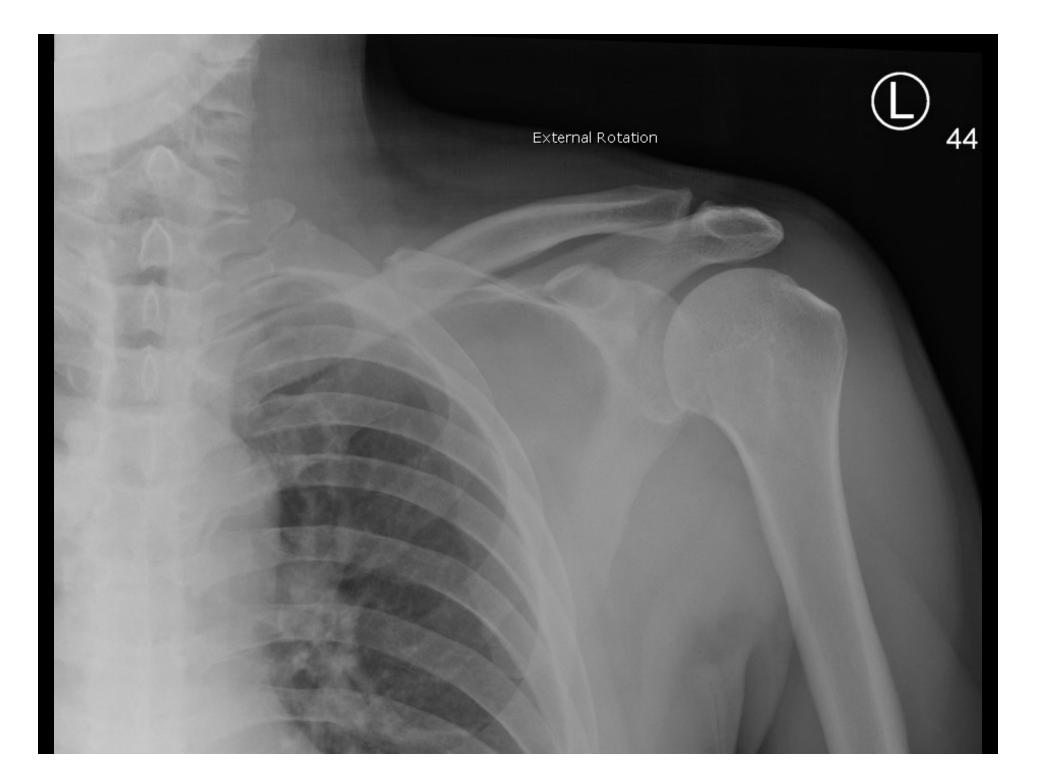

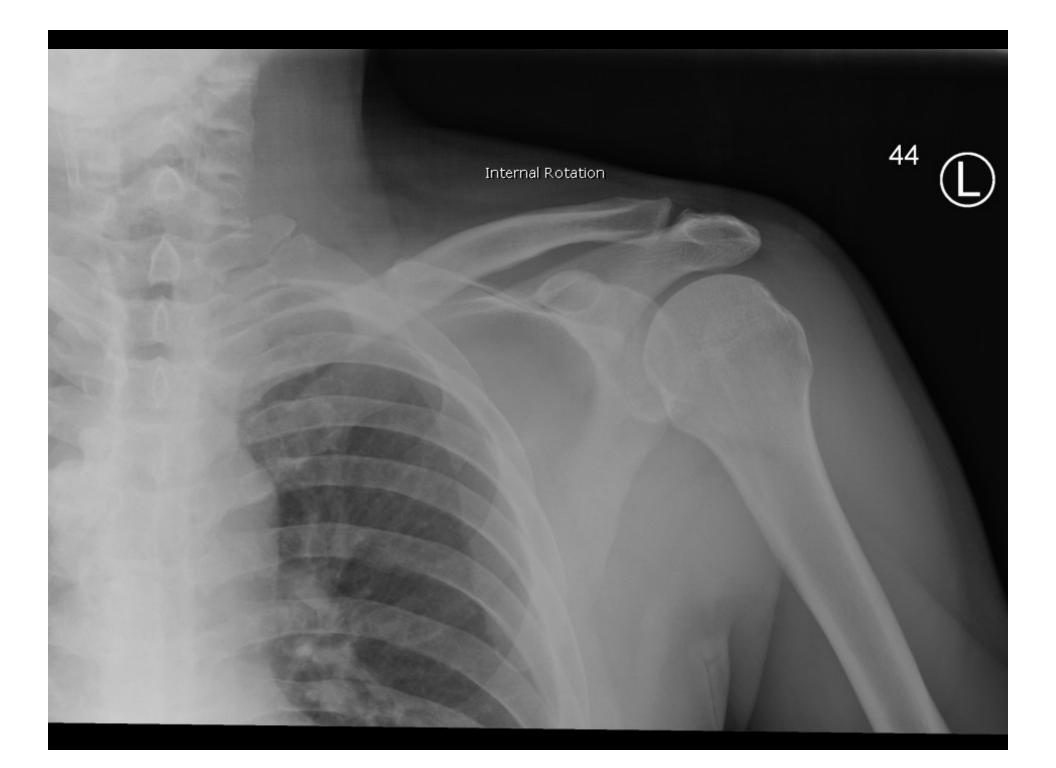

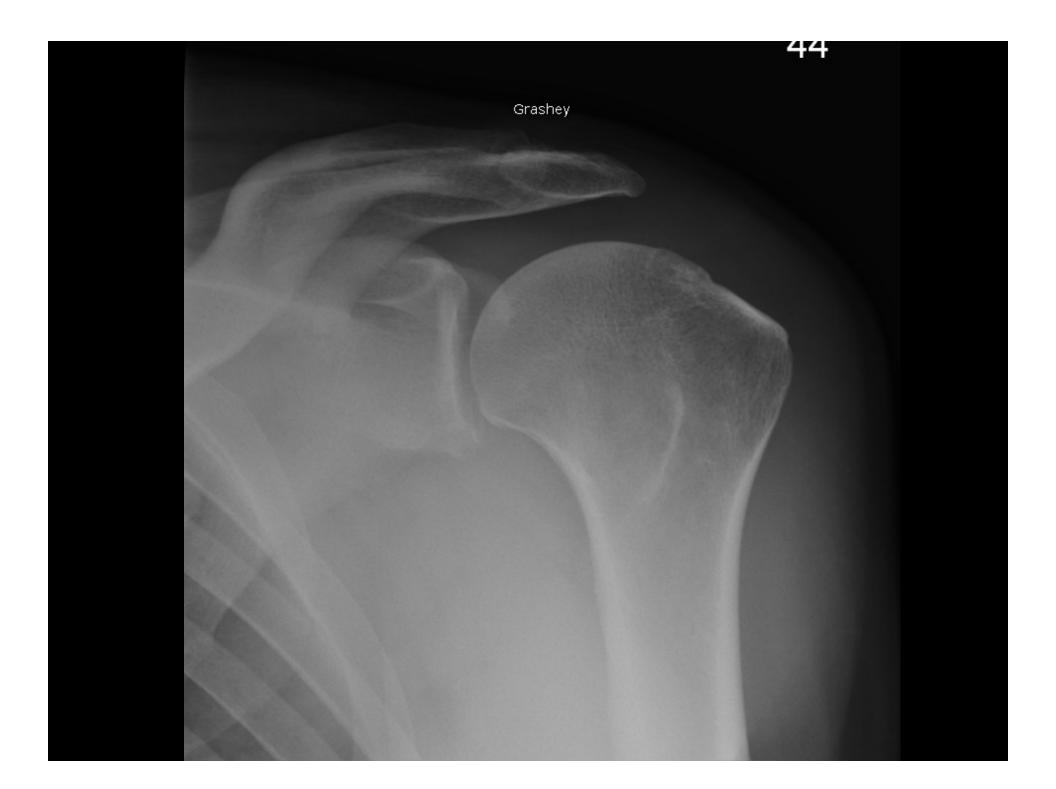

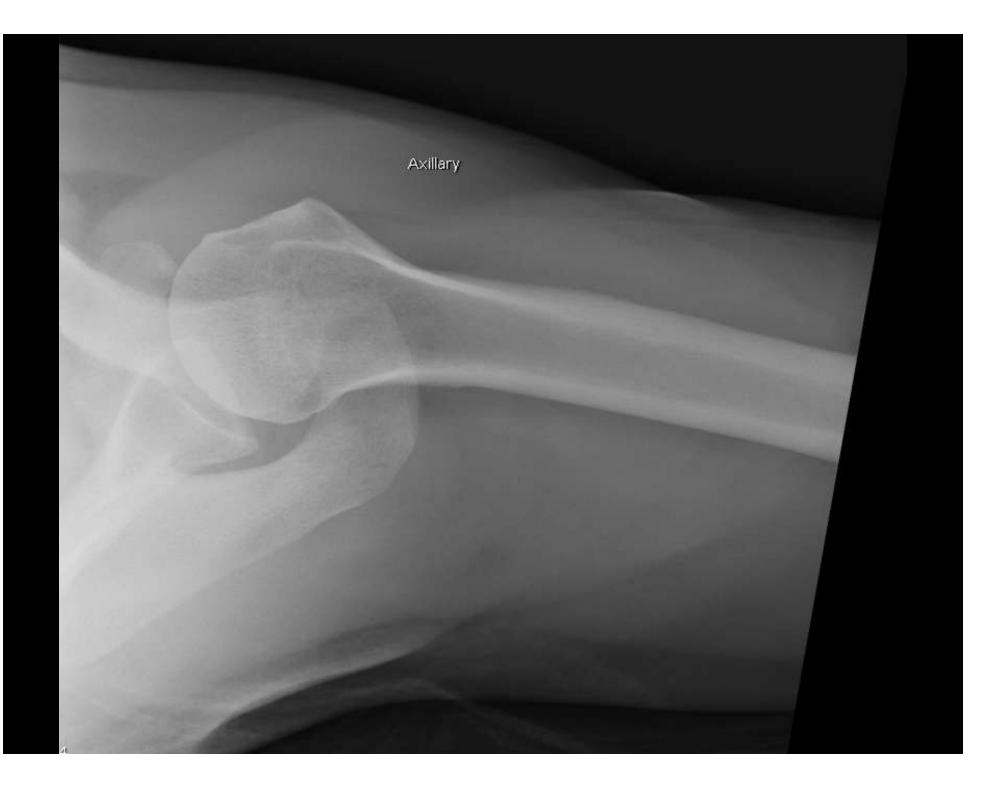

Imaging Evaluation

- Radiographs, radiographs, radiographs
- All starts with the chest radiograph
- Special views (ie. Serendipity)
- CT
- History helpful to improve sensitivity
- "shoulder pain" vs "TTP of clavicular head" or "absent pulses in left arm"
- Patient's story

Mechanism of Injury

- Direct impact
- Lever/Torque
- Avulsion
- Avulsion injury

Direct Impact

Fractures

- Clavicle
- Proximal humerus
- Scapula

Dislocation

Posterior glenohumeral

Clavicle

- Direct blow, fall, FOOSH, MVC
- Midshaft > distal third > medial third
- Medial third often occult or difficult to identify

Medial Clavicle Fx

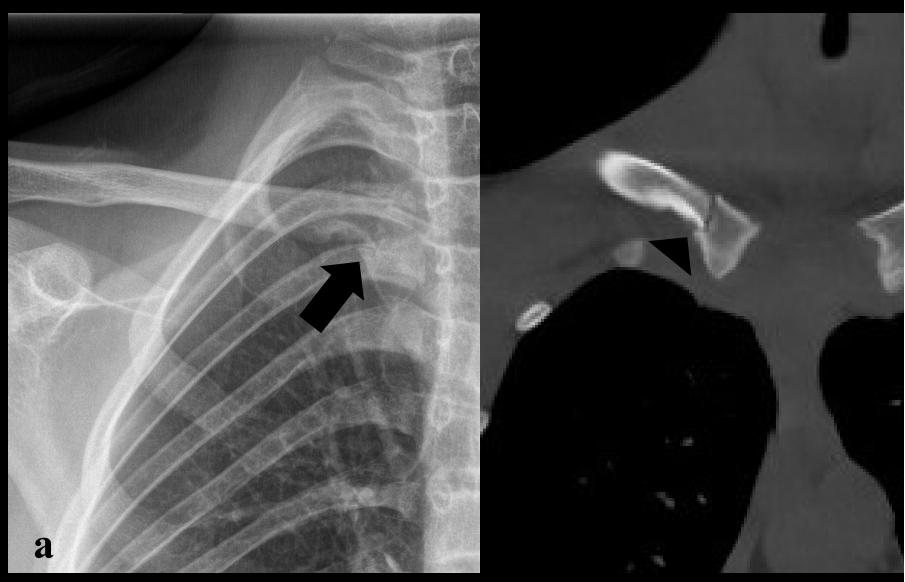

With permission from Nicholas Beckmann



Proximal Humerus

- Fall, direct impact
- Osteoporotic
- Neer-2, 3, and 4 part fractures only if there is greater than 1cm displacement or 45 degrees of angulation

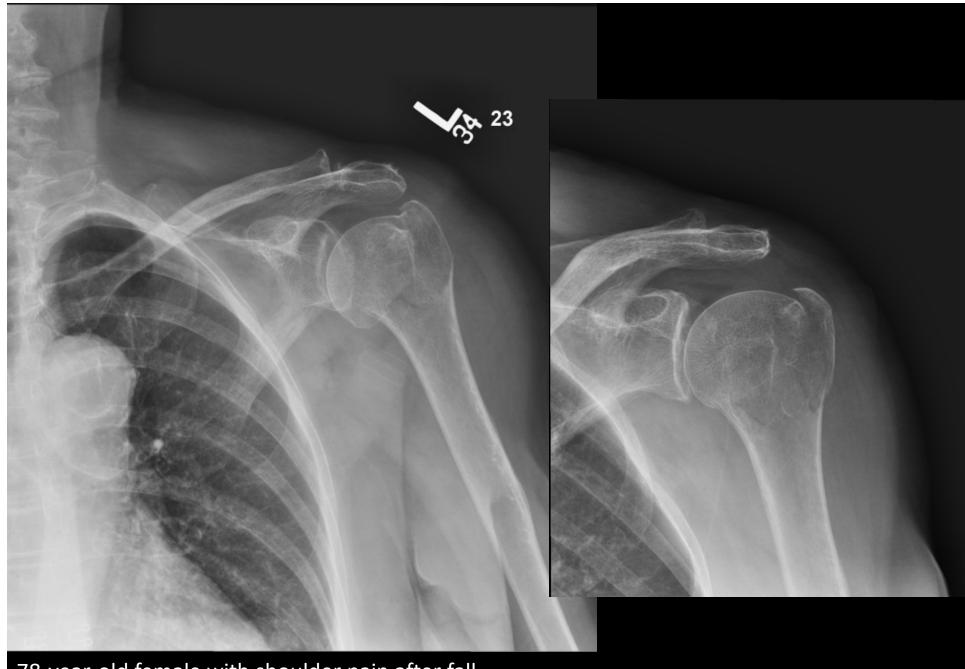

78-year-old female with shoulder pain after fall

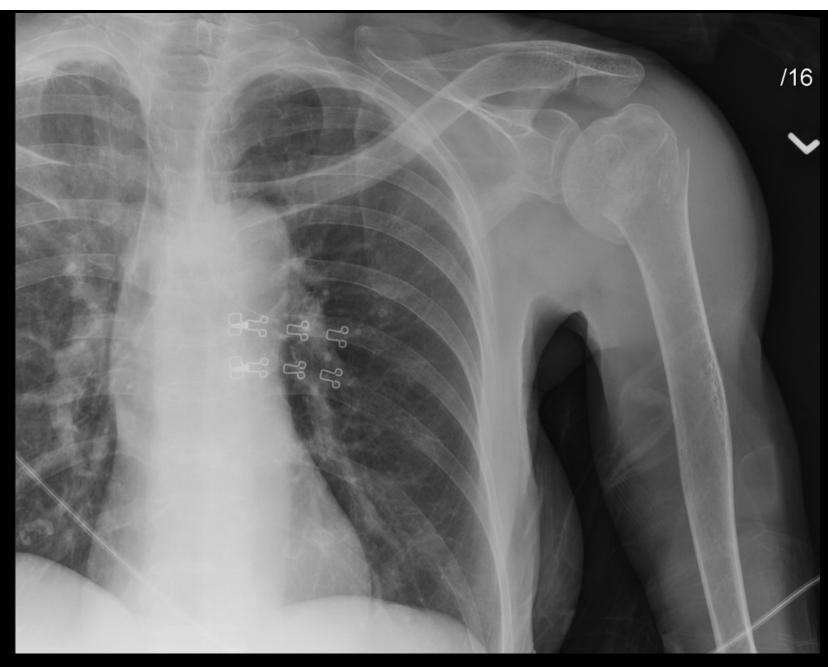

79 year-old female s/p fall from standing

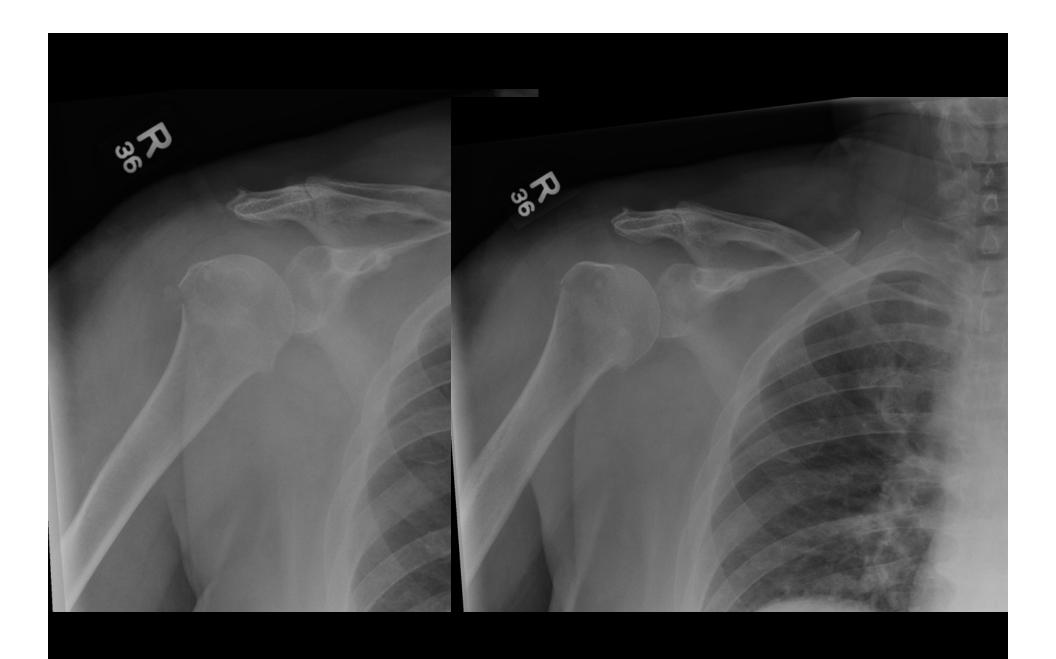

61 year-old female with humeral neck fracture after tripping and fall; fragility fracture

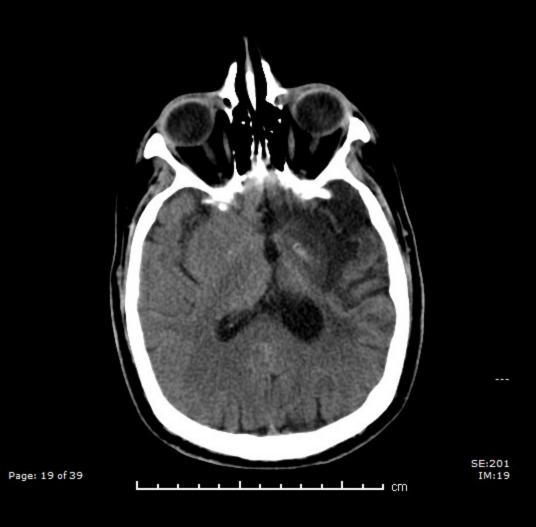

45 year-old male with a history of HSV encephalitis with bilateral humeral neck fractures

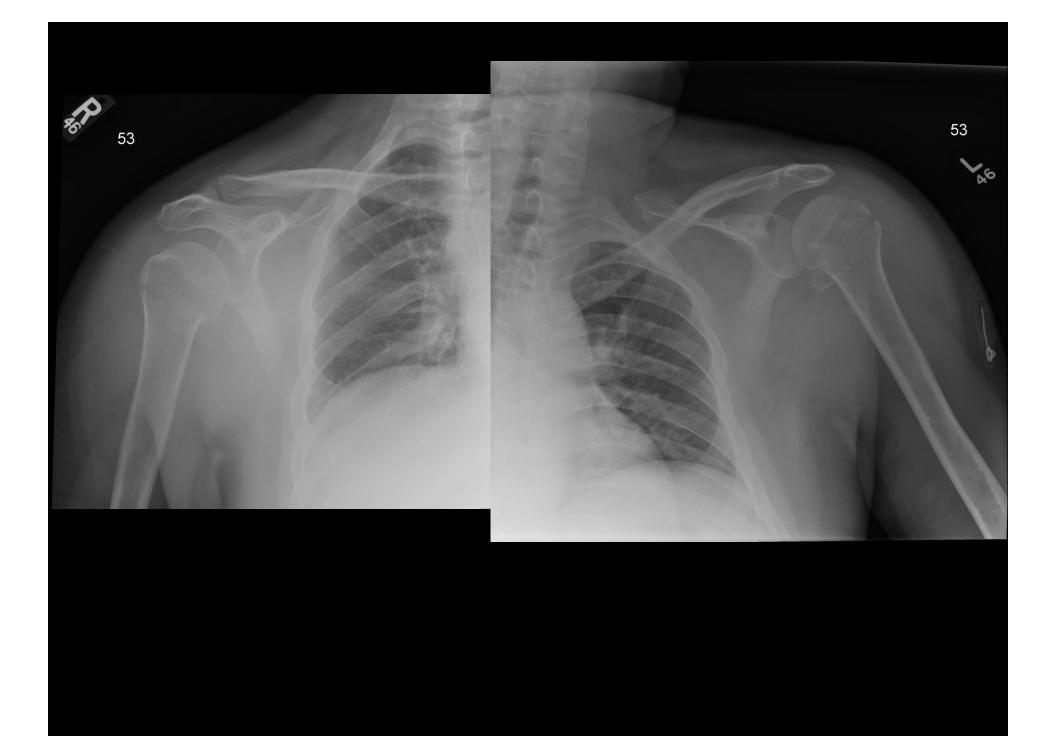

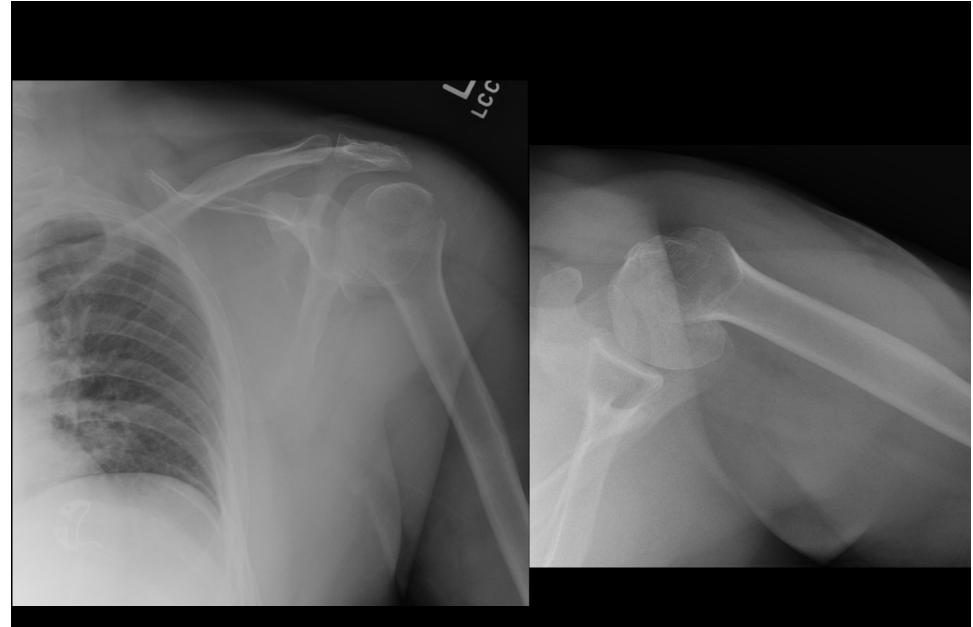

Neer 4-part fracture

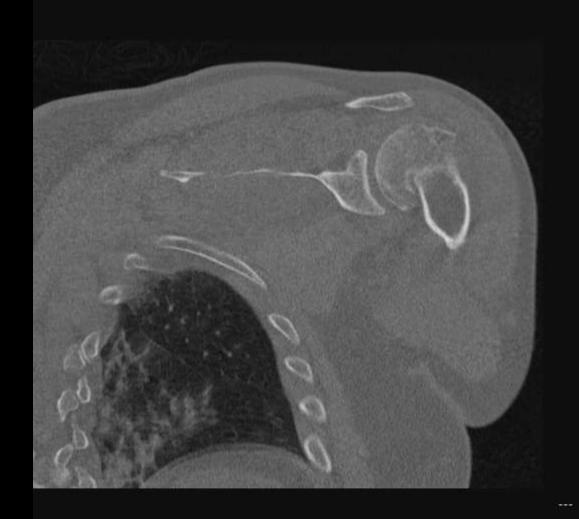

Page: 76 of 211 ______ cm

SE:204 IM:76

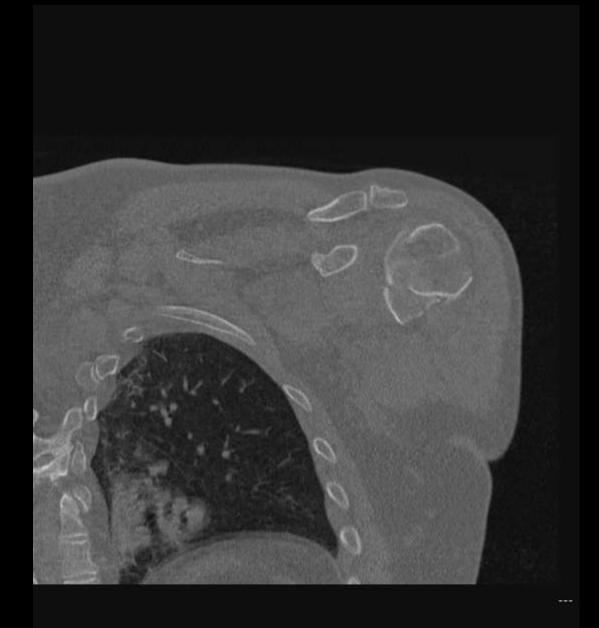

Page: 96 of 211 ______ cm

SE:204 IM:96

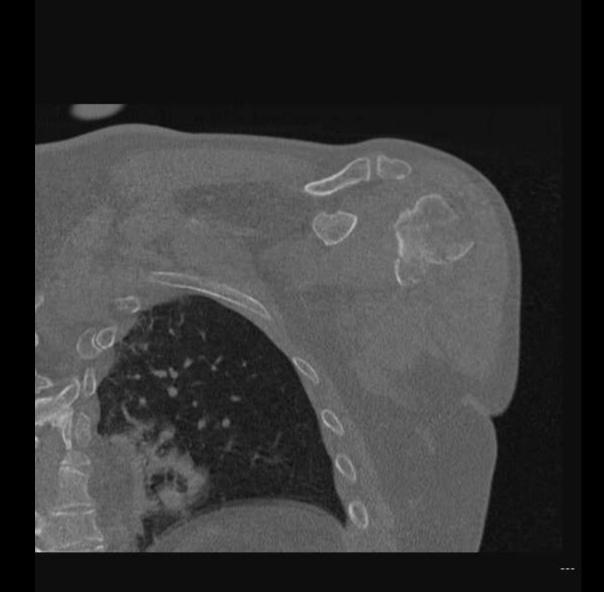

Page: 100 of 211 ______ cm

SE:204 IM:100

Scapula

- Fall, MVC
- Majority are non to minimally displaced
- Many radiographically occult
- CT
- Scapular body, coracoid, acromial
- Evaluate for involvement of the glenoid
- Ideberg classification

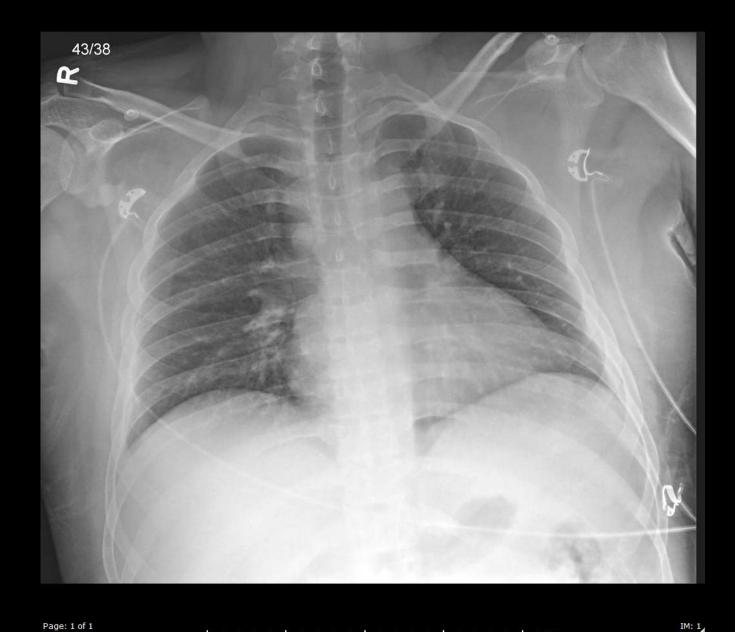

28-year-old male s/p MVC, rear-ended with seat belt sign and deployment of airbag

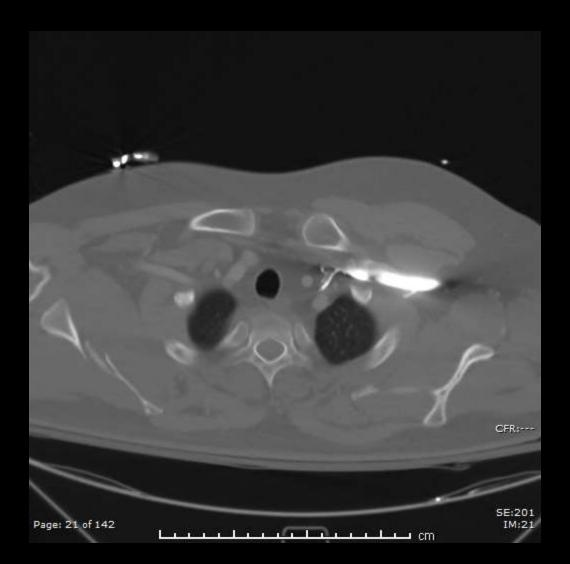

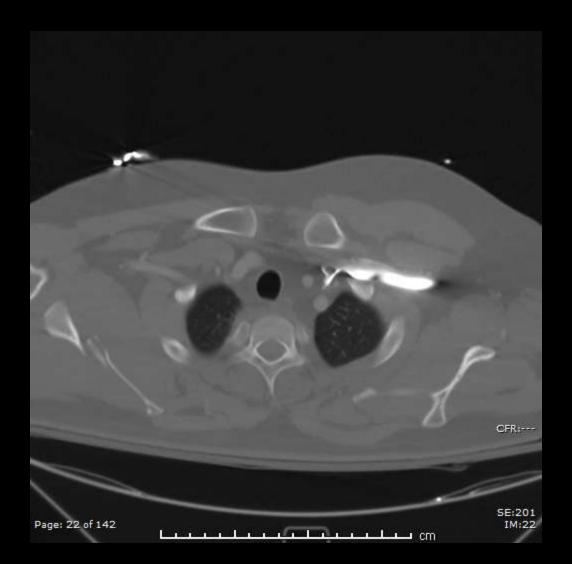

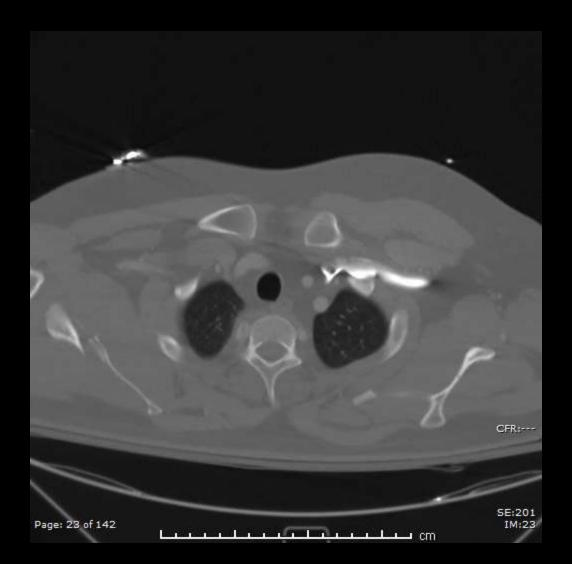

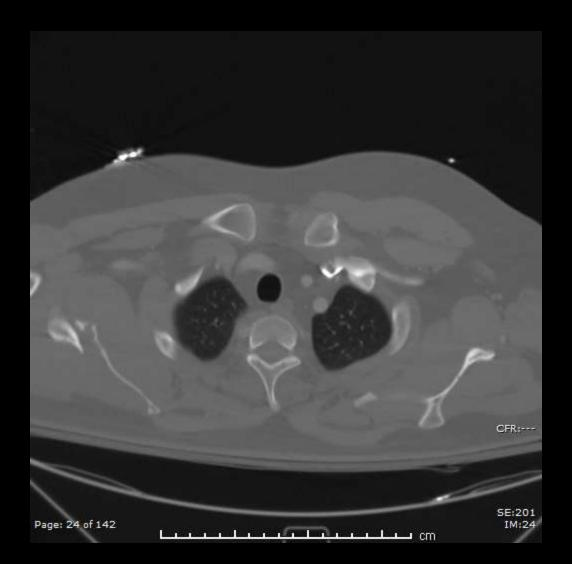

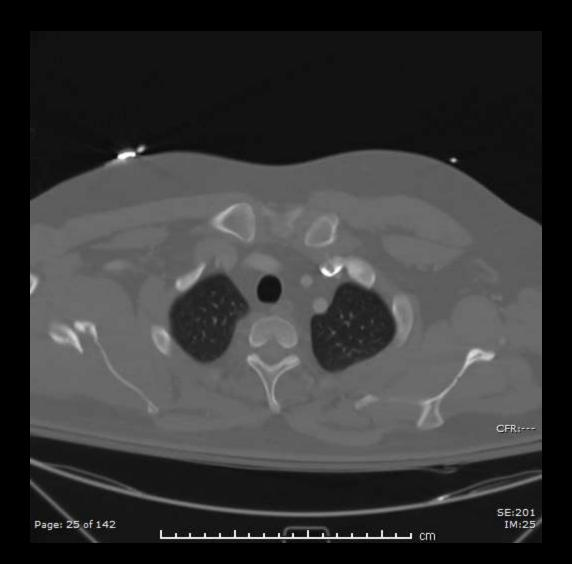

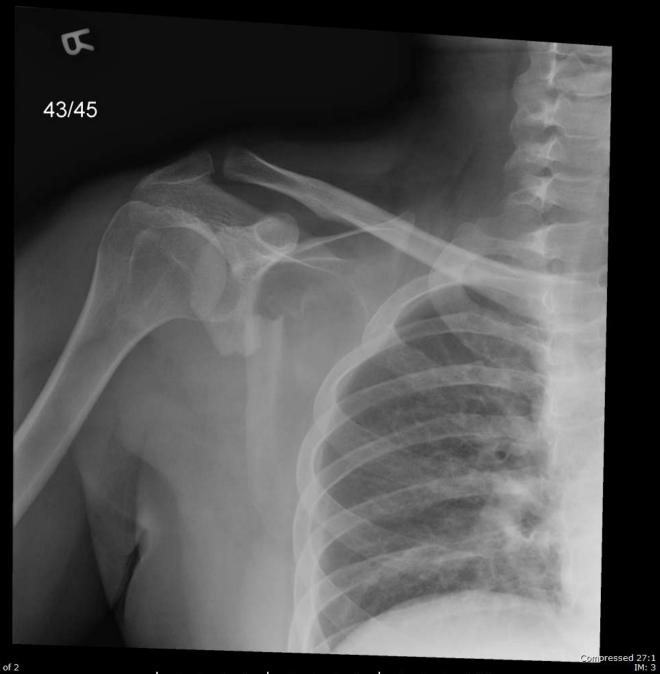

Page: 1 of 2



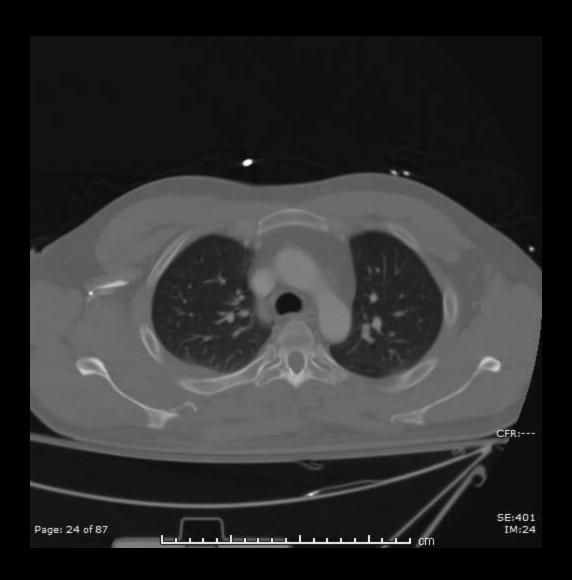

34 year-old who fell from wind turbine

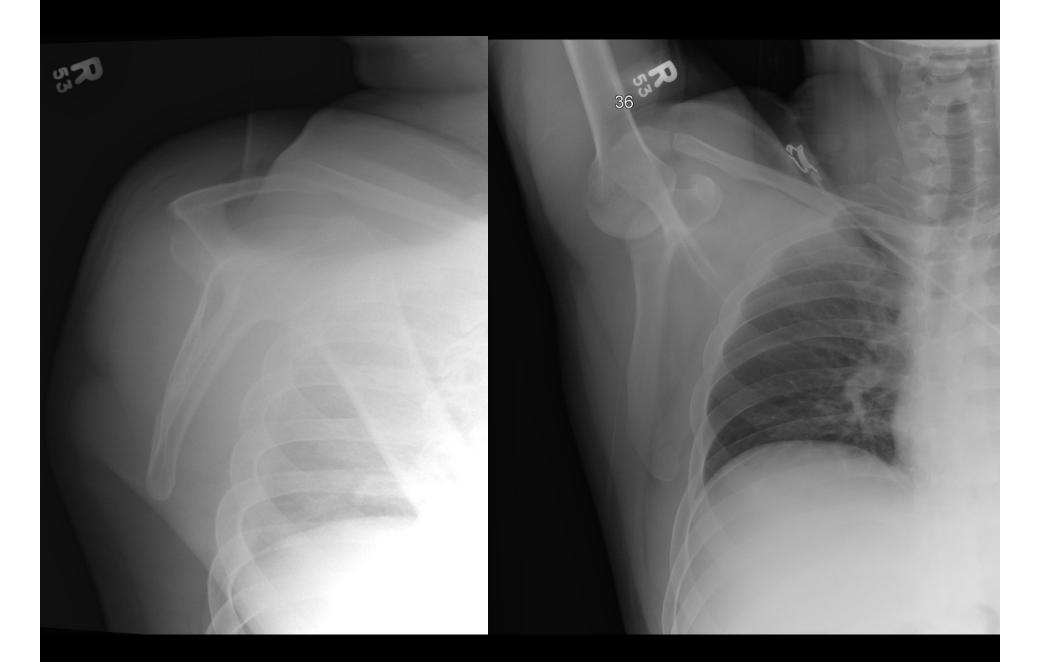

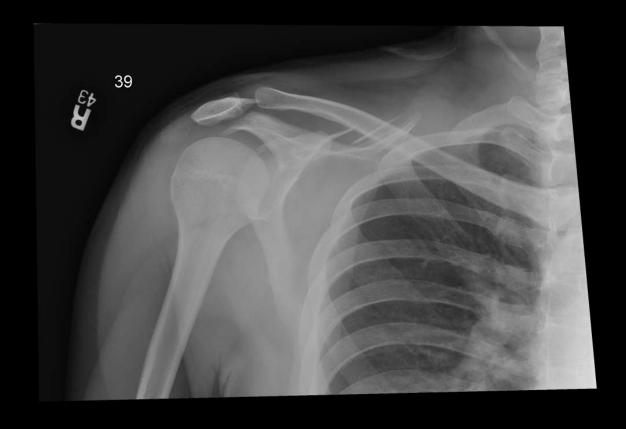

Page: 1 of 4

23 year-old with comminuted scapular fracture after slipping on wet ground and landing on posterior shoulder

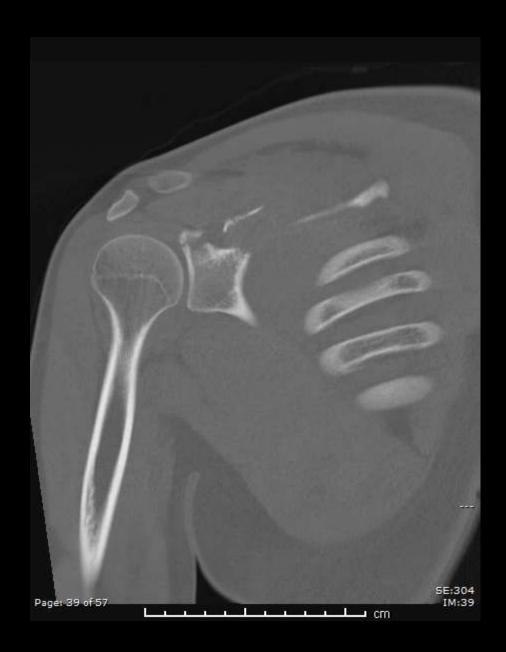

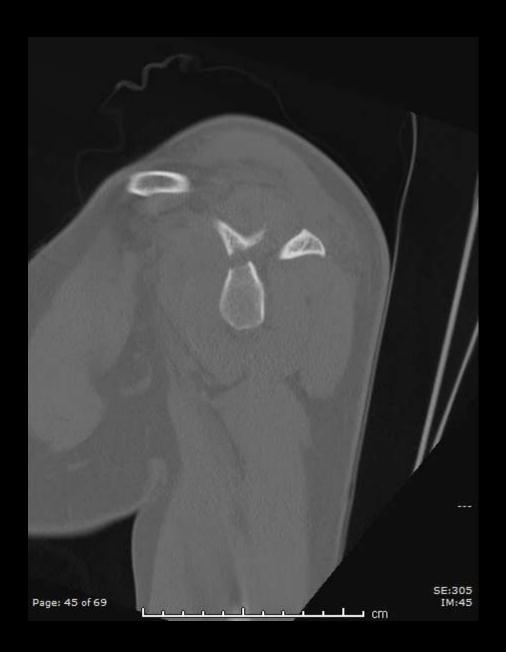

Floating Shoulder

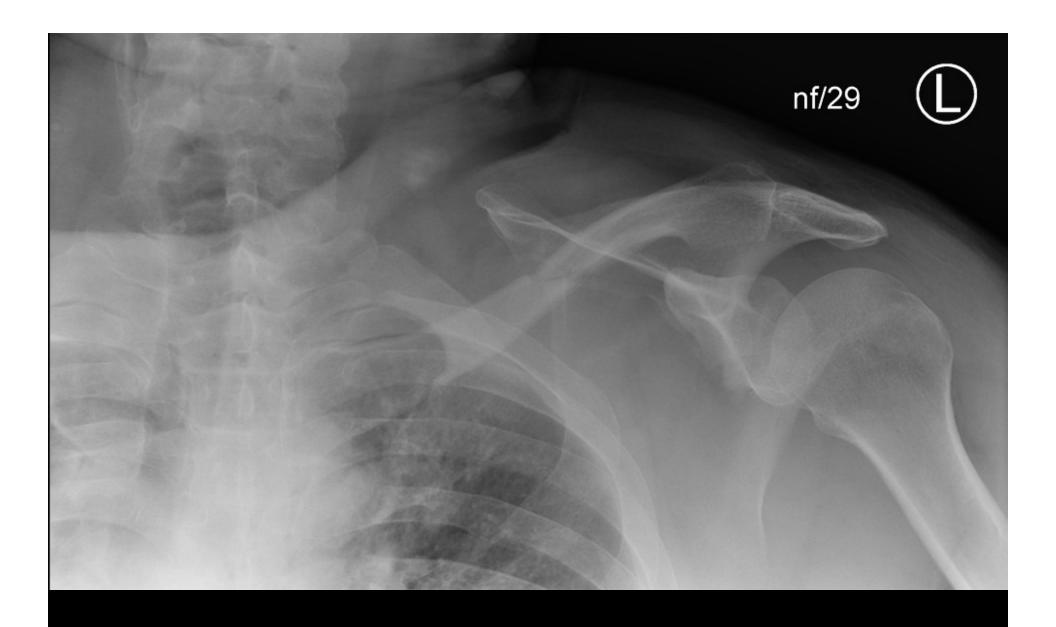

46 yo male s/p mcc with shoulder pain; fx of the clavicle and glenoid neck



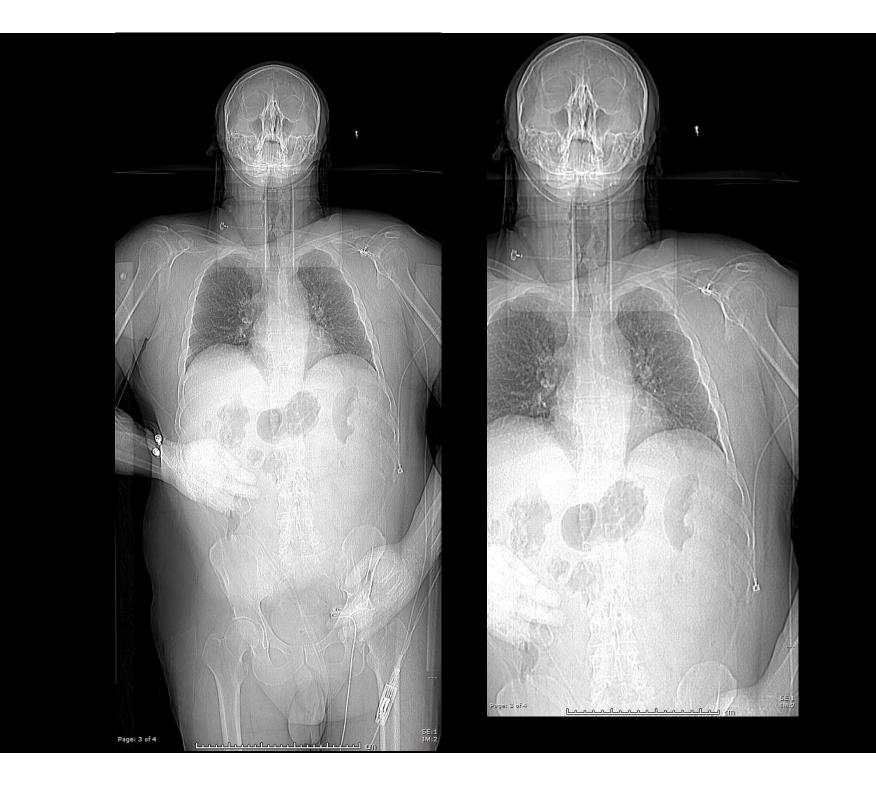

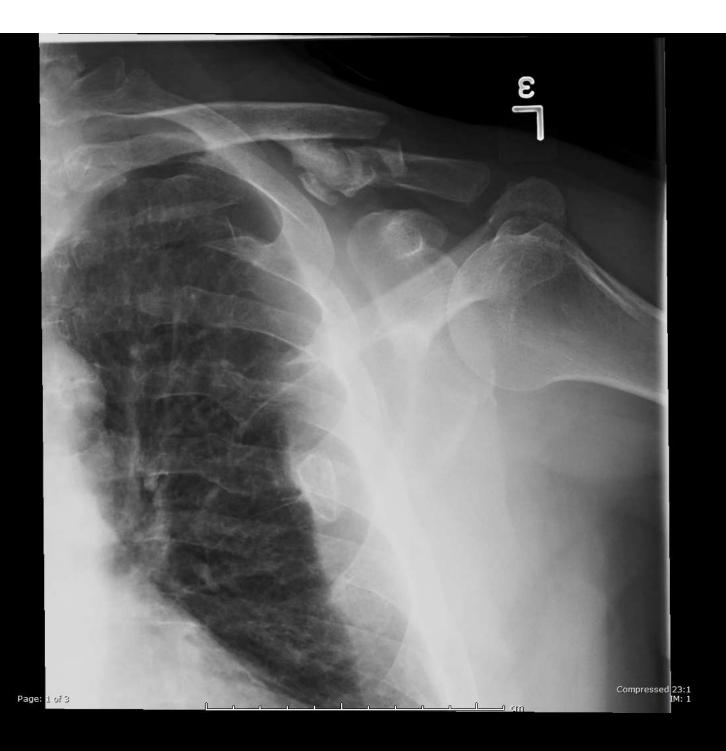

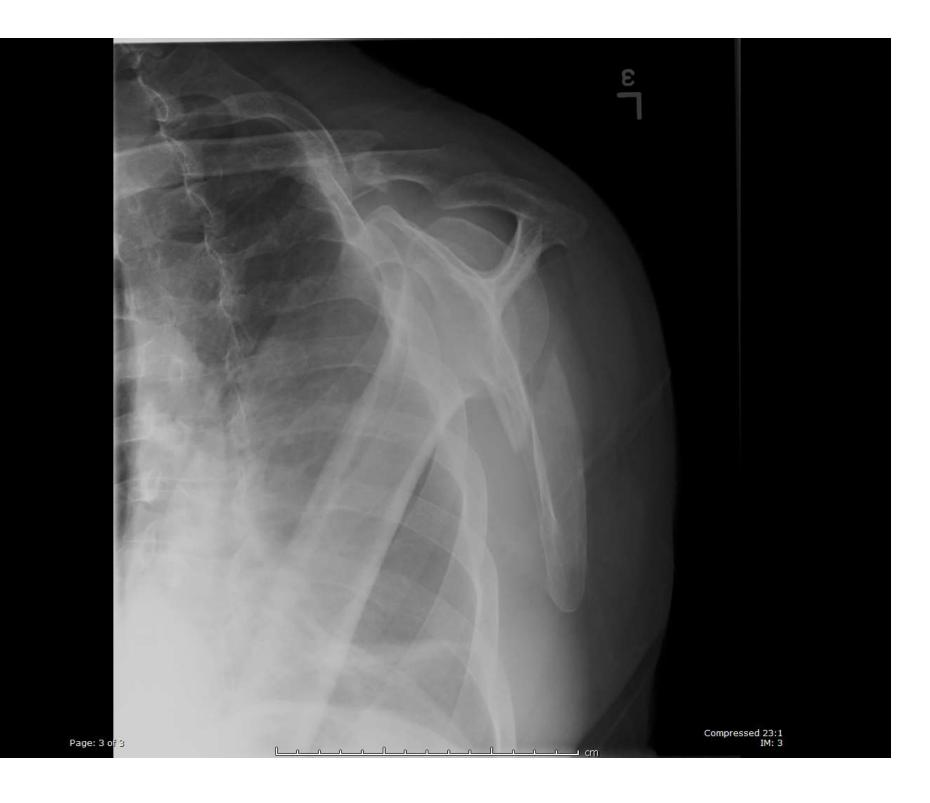



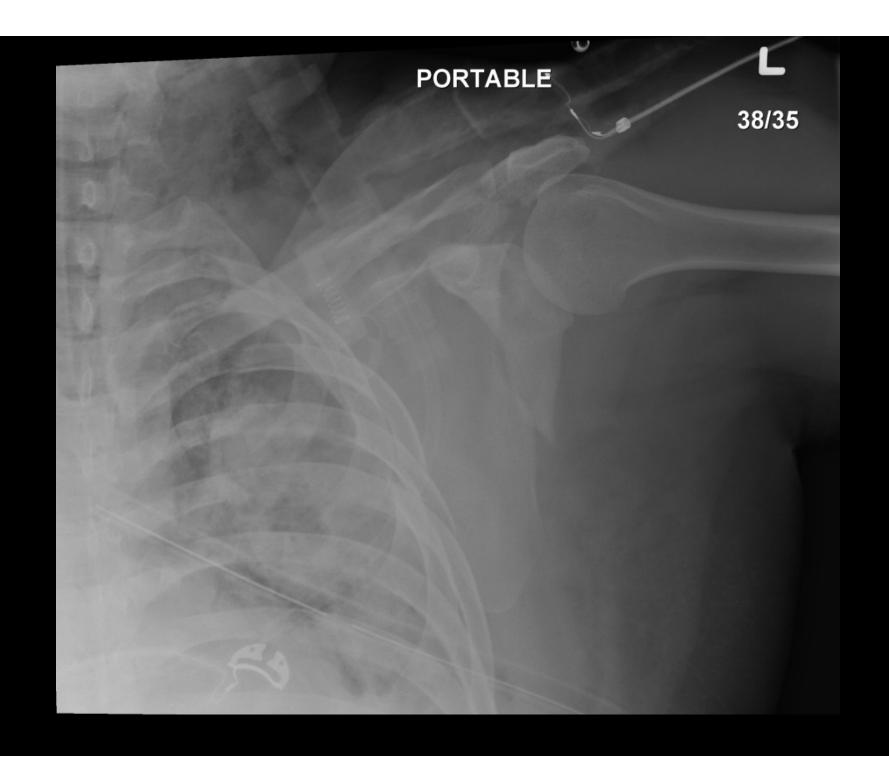

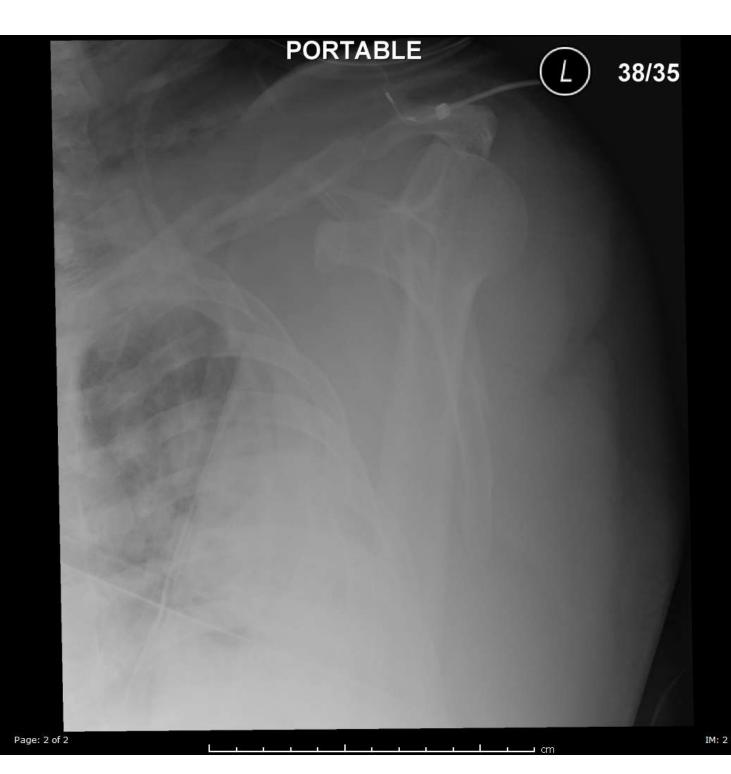

Lever/Torque

- Acromioclavicular injury
- Glenohumeral dislocation
- Sternoclavicular joint disruption
- Scapulothoracic dissocation

Acromioclavicular Joint Injury

- No longer use weights
- Rockwood classification
- Grade I (sprain of ligaments) is radiographically occult
- Grade II tear of AC joint ligaments, depression of acromion
- Grade III

Rockwood Classification

Grade I

- Sprain of AC ligaments
- Radiographically occult

Grade II

- Tear of AC ligaments
- Depression of acromion

Rockwood Classification

Grade III

- Tear of AC and CC ligaments
- Depression of acromion and widening of CC interval

Grade IV

 Same with posterior displacement of clavicle on axillary view

Rockwood Classification

Grade V

 Same with extreme elevation of distal clavicle through the trapezius

Grade VI

 Inferior displacement of clavicle

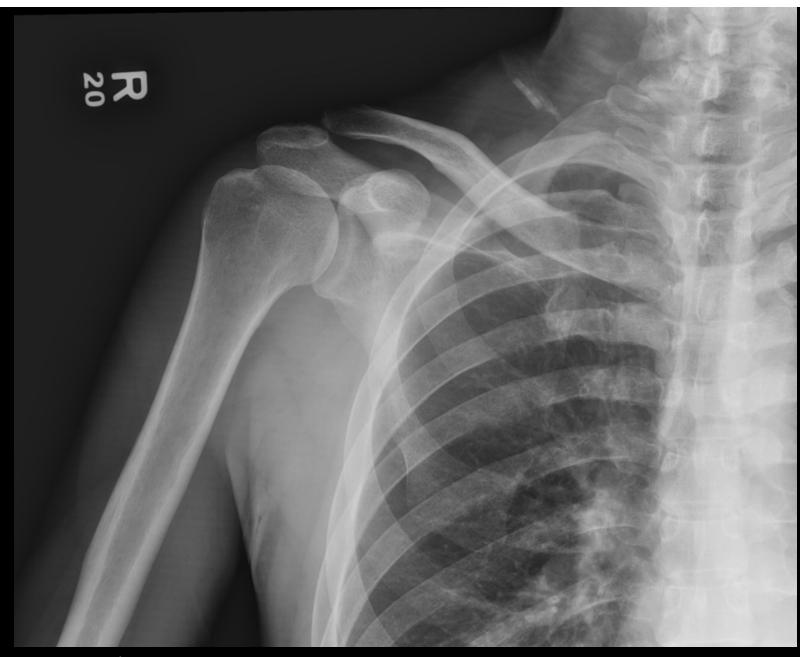

53-year-old male s/p assault with type II ac injury

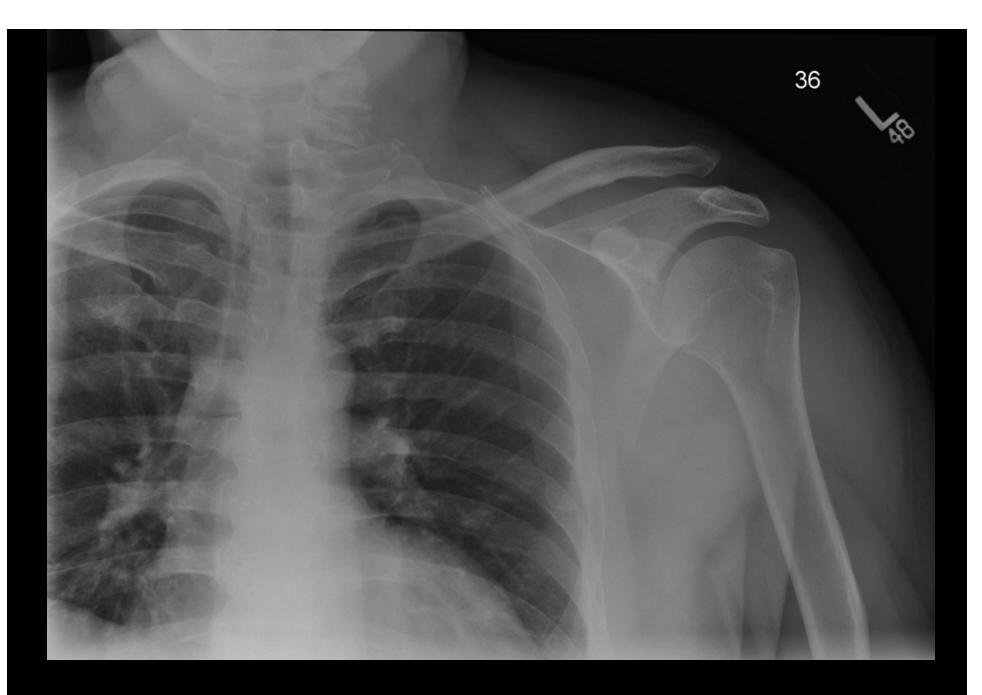

46 year-old incarcerated male with shoulder pain after fall onto left shoulder

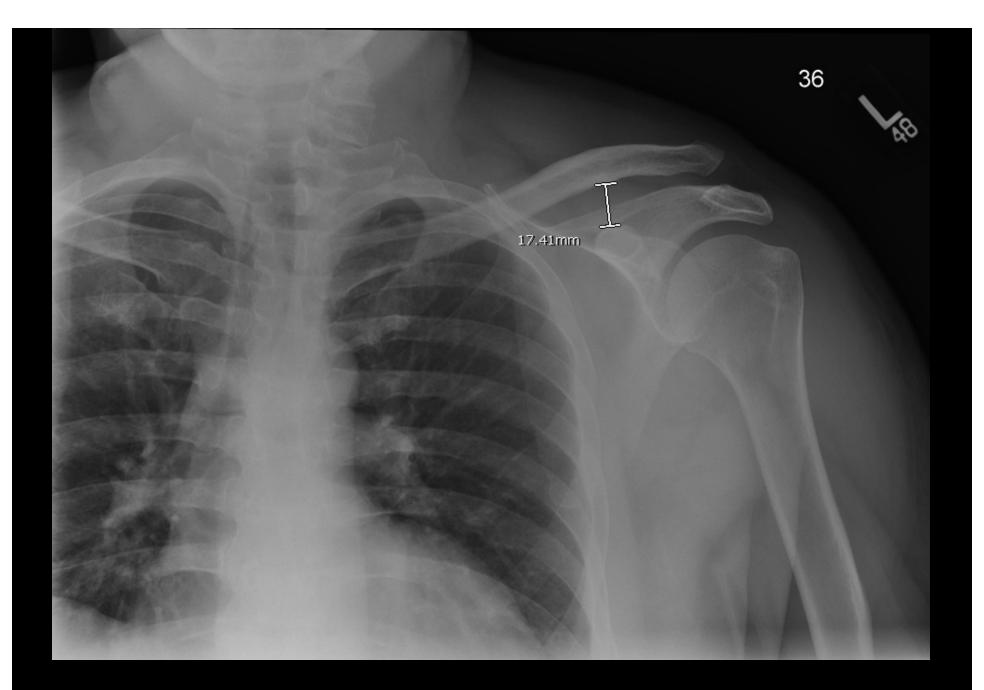

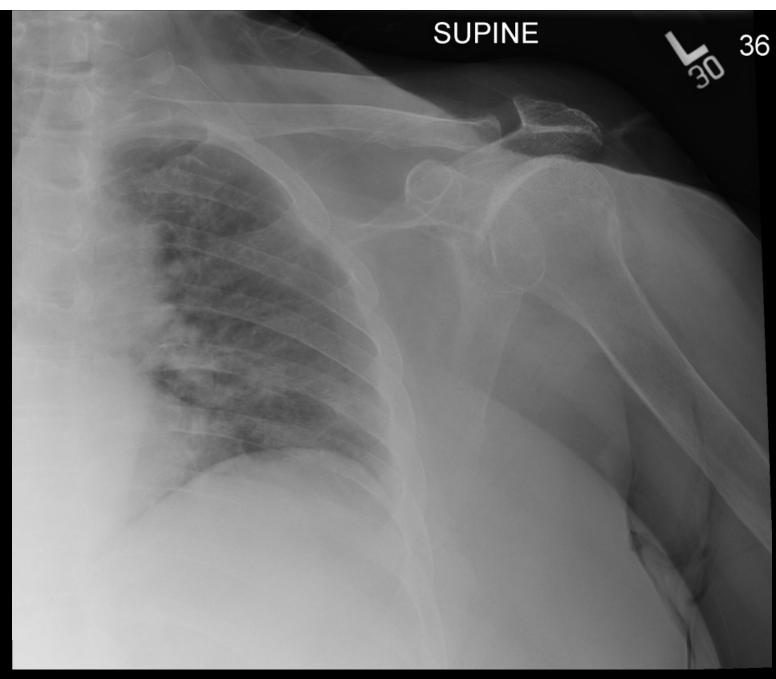

58-year-old female with type VI ac joint injury

Glenohumeral Dislocation

- Anterior (95%) >> posterior >> inferior (luxatio erecta) > intra-thoracic
- Anterior: Abduction, extension, external rotation
- Posterior: adduction, flexion, internal rotation (electric shock or seizure due to muscular contraction)
- Luxatio Erecta: fall head-first (ie dive position) with arm overhead

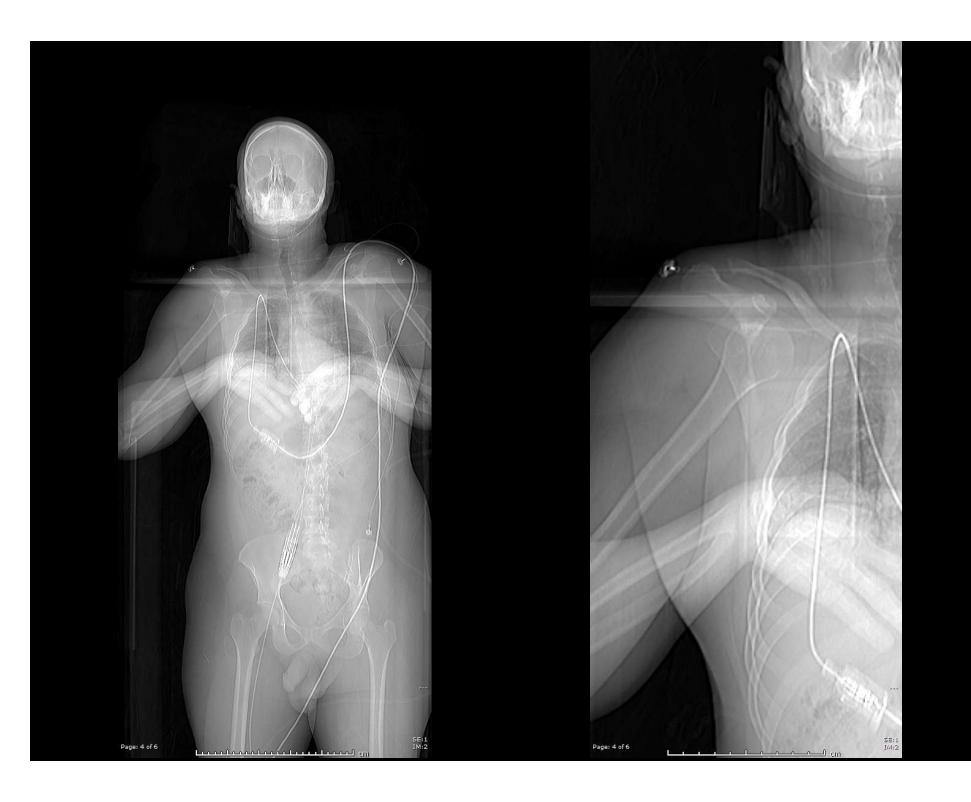

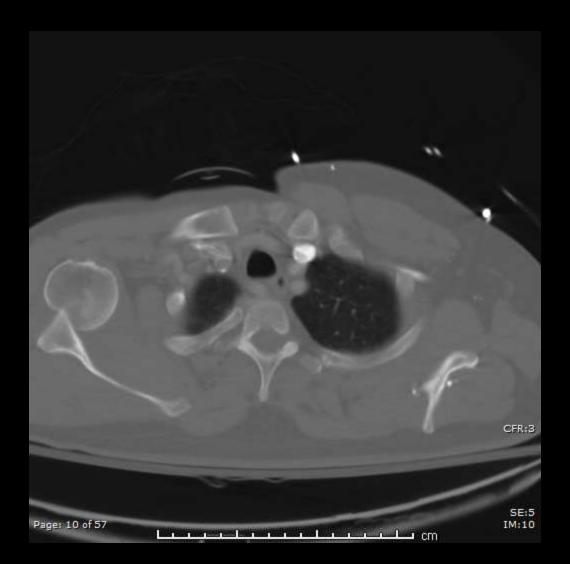

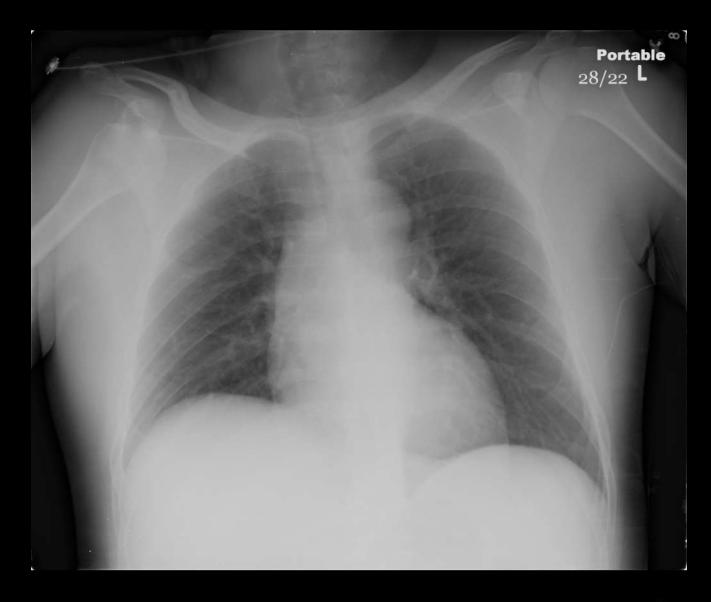

Page: 1 of 1

Compressed 32:1 IM: 1001

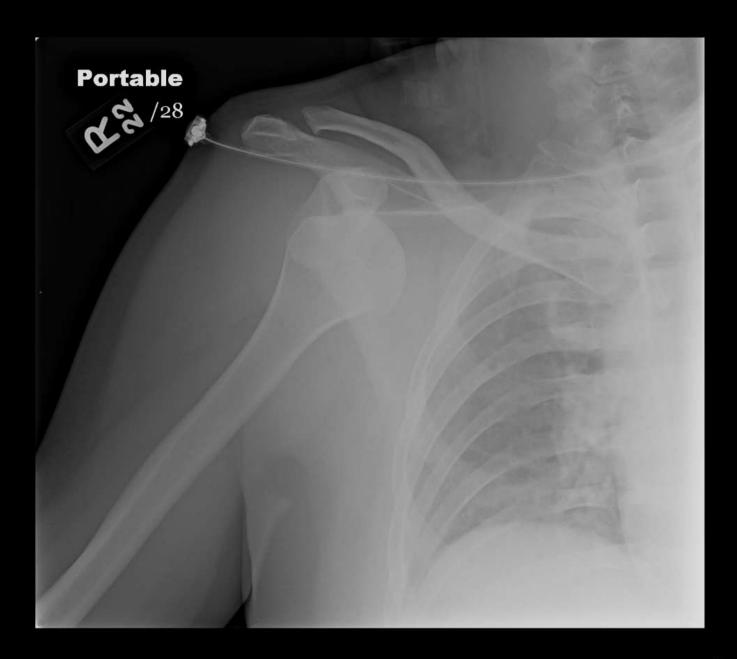

Compressed 32:1 IM: 1001

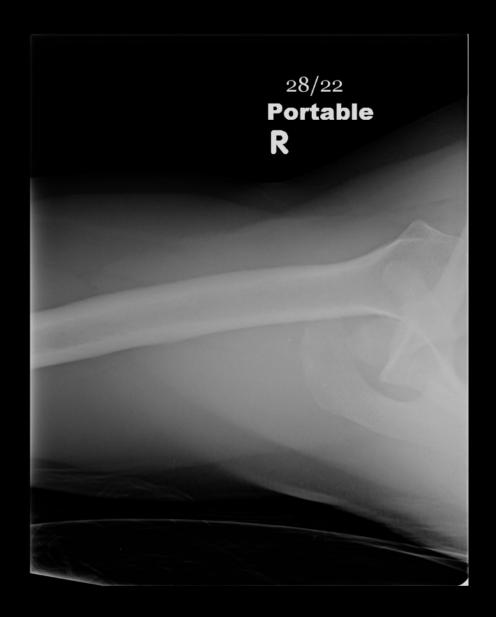

Compressed 32:1 IM: 1002

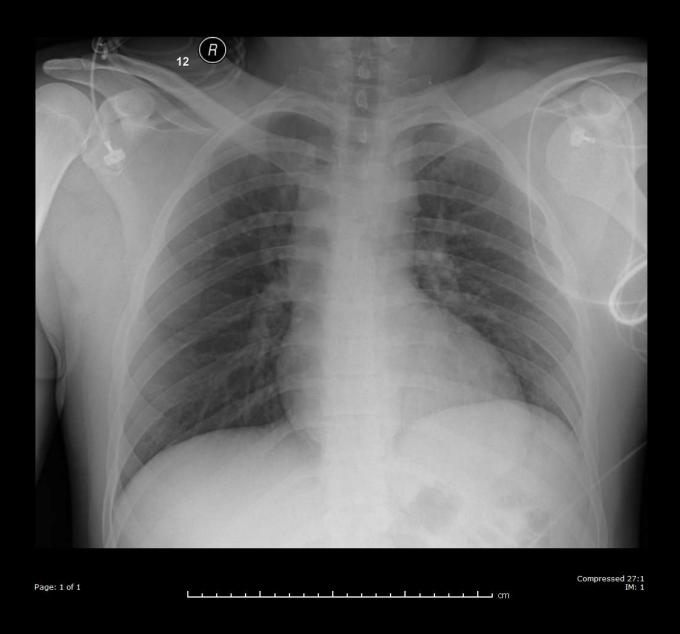

21 year-old male s/p motorcross accident, fall from 15-20 feet after jump and landed on bike

Hill Sachs and Bankart

- Impaction fracture of posterolateral humeral head and anterior glenoid
- Measured on CT

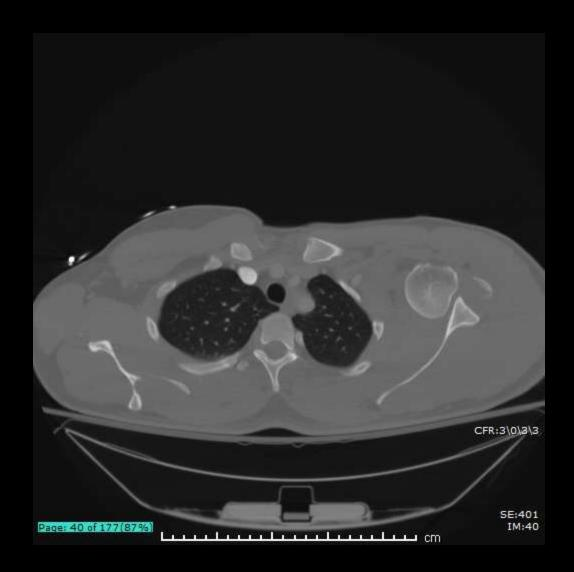

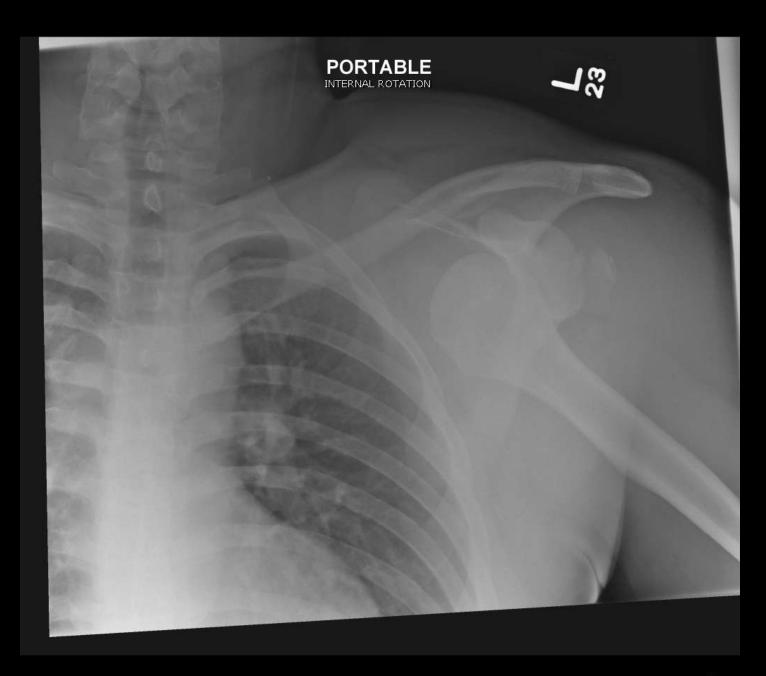

Page: 1 of 2 Compressed 27:1 IM: 1

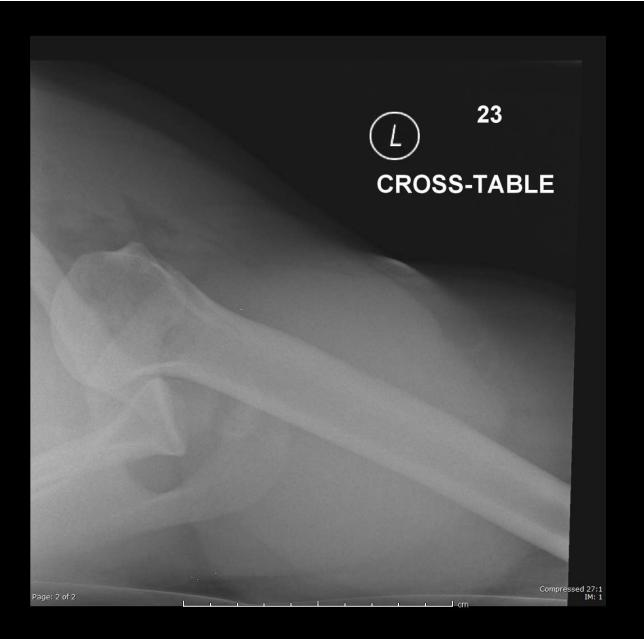



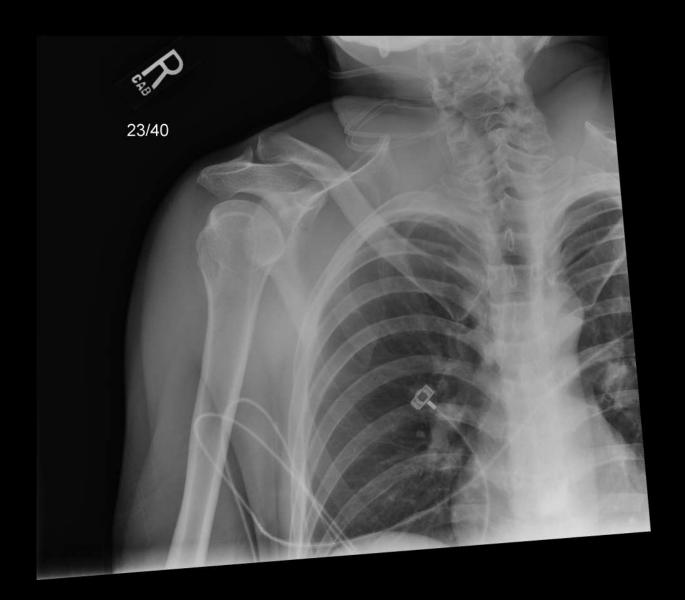

Page: 1 of 1 IM: 6



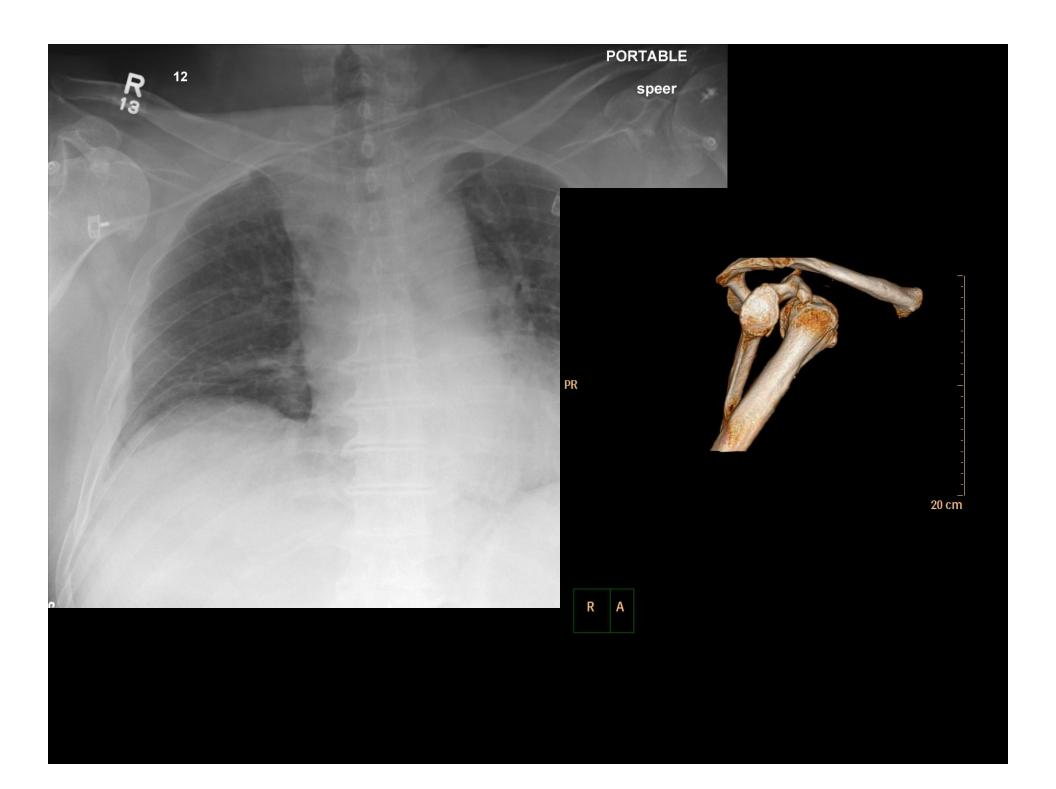

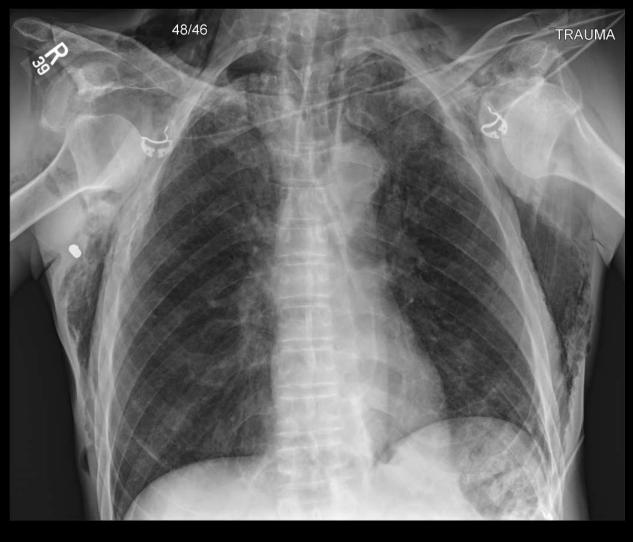

Compressed 27:1
Page: 1 of 1
IM: 2

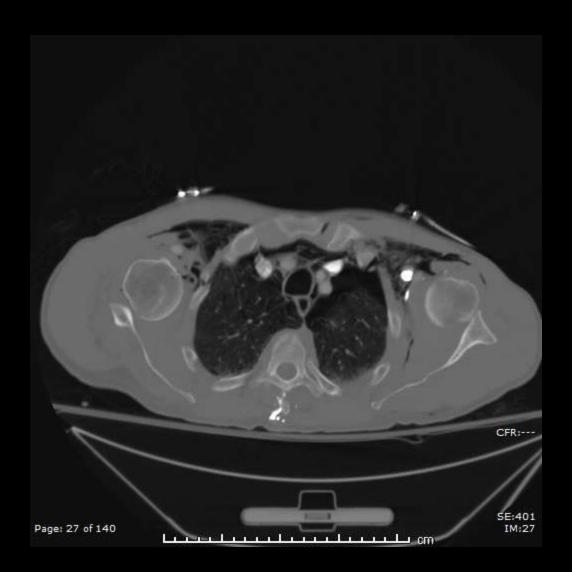

Posterior dislocation

- Overlap of medial humeral head on Grashey
- Non-overlap of medial head on AP
- Reverse Hill Sachs and Bankart fractures
- Trough sign (impaction of humeral head;
 "Liability line" Lee Rogers)
- Rim sign widening of joint
- Loss of half moon (decreased overlap)
- Arm held in adduction and internal rotation

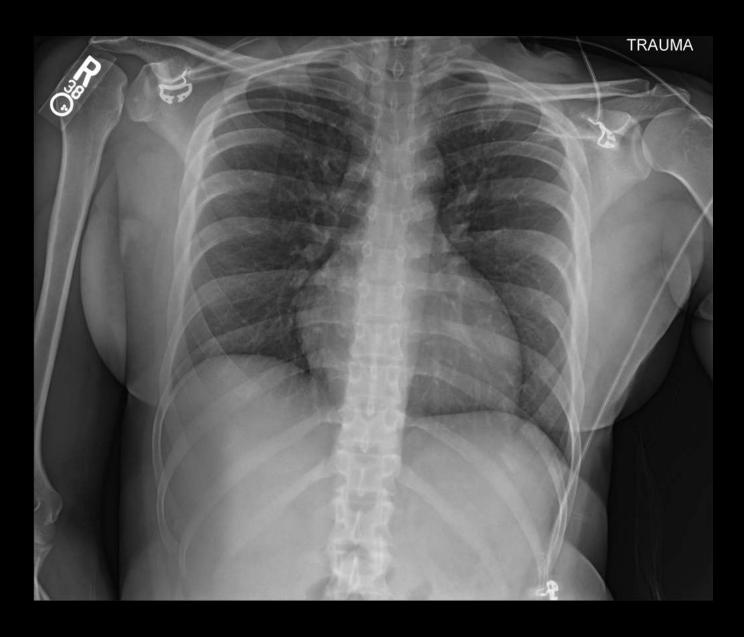

27-year-old with posterior dislocation, internal rotation, and reverse Hill Sachs after an MVC-ped injury

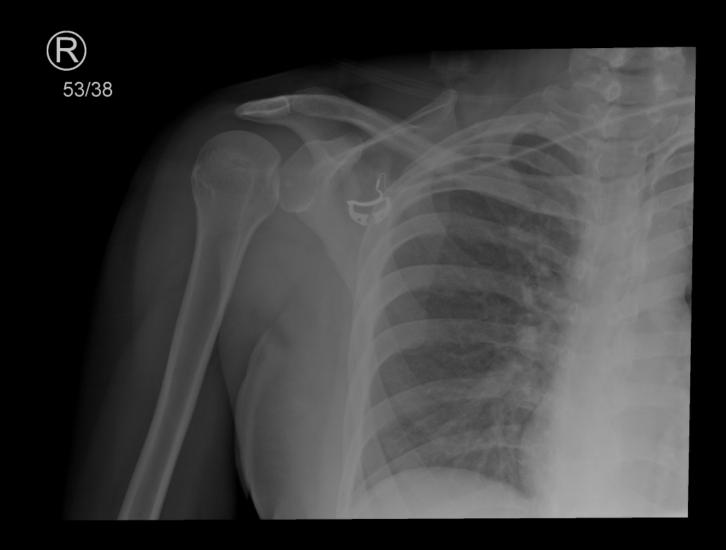

IM: 5

Page: 1 of 2

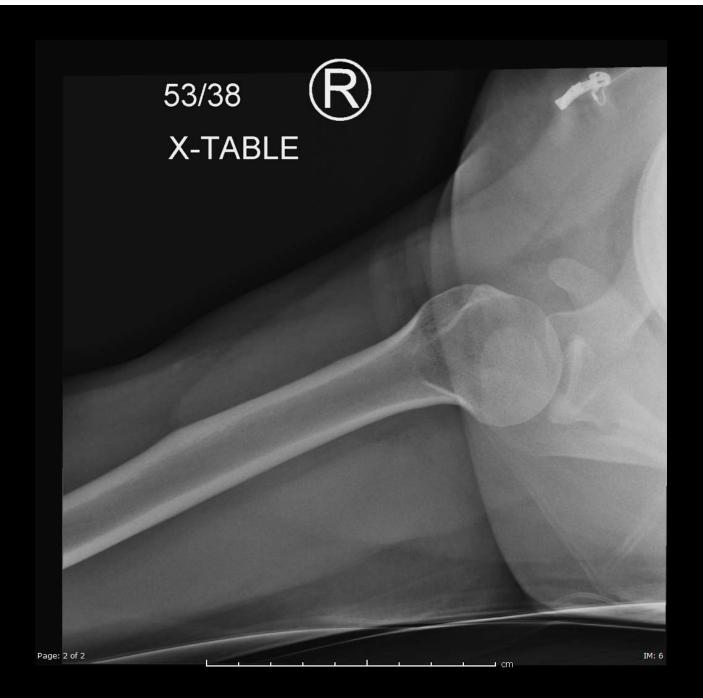

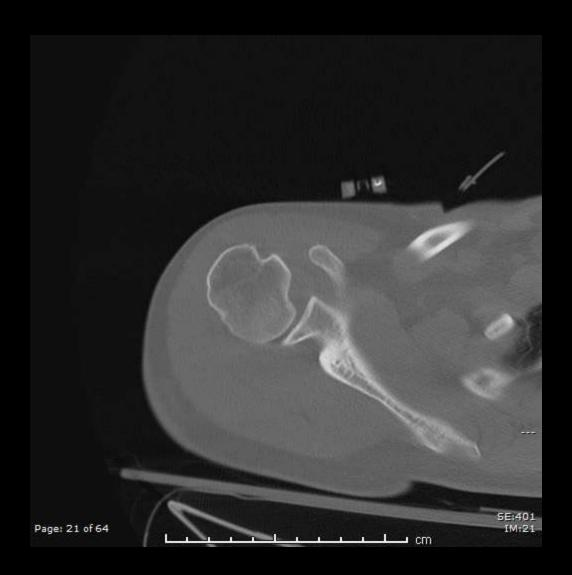



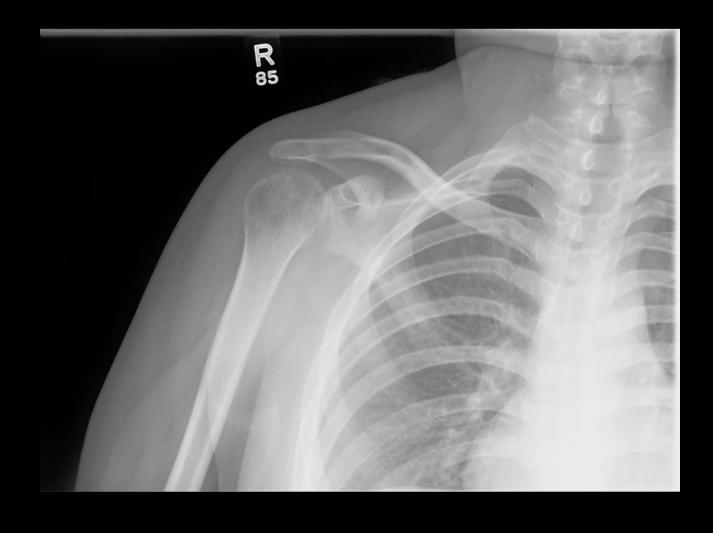

Compressed 2
Page: 1 of 3
IM

21 year-old with posterior dislocation; Assaulted 3 months prior; on physical exam, shoulder in adduction and internal rotation

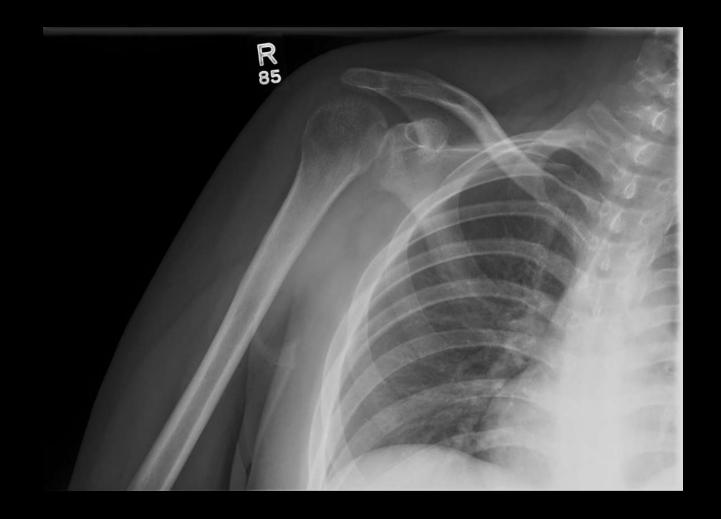

Compressed 23:1 Page: 2 of 3

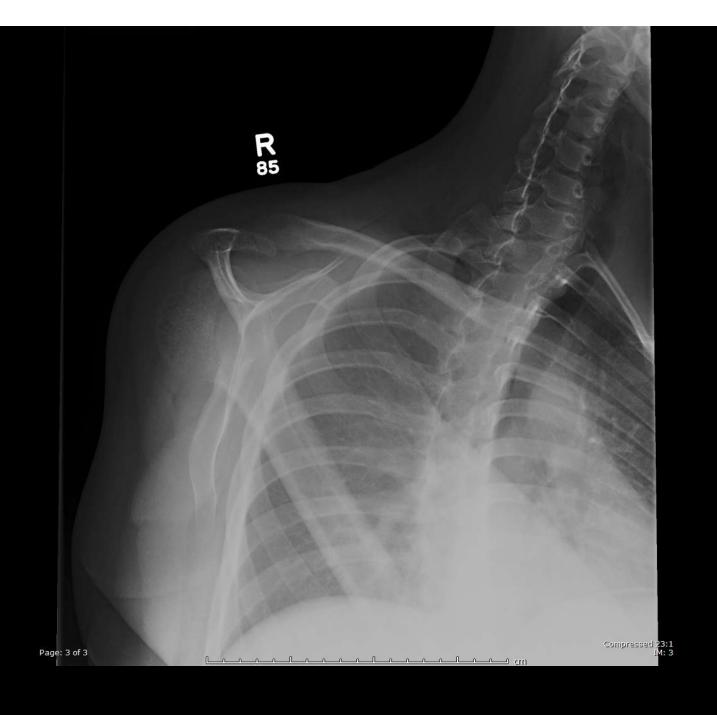

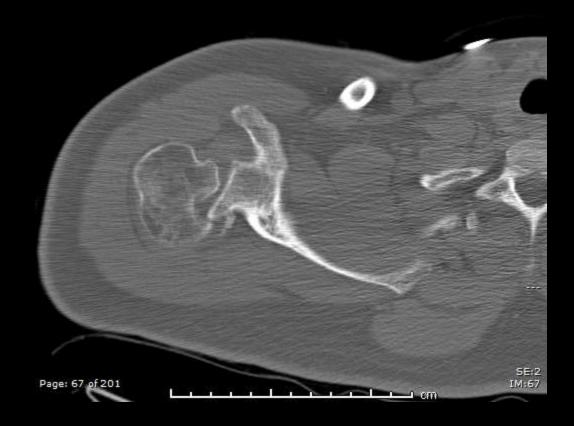



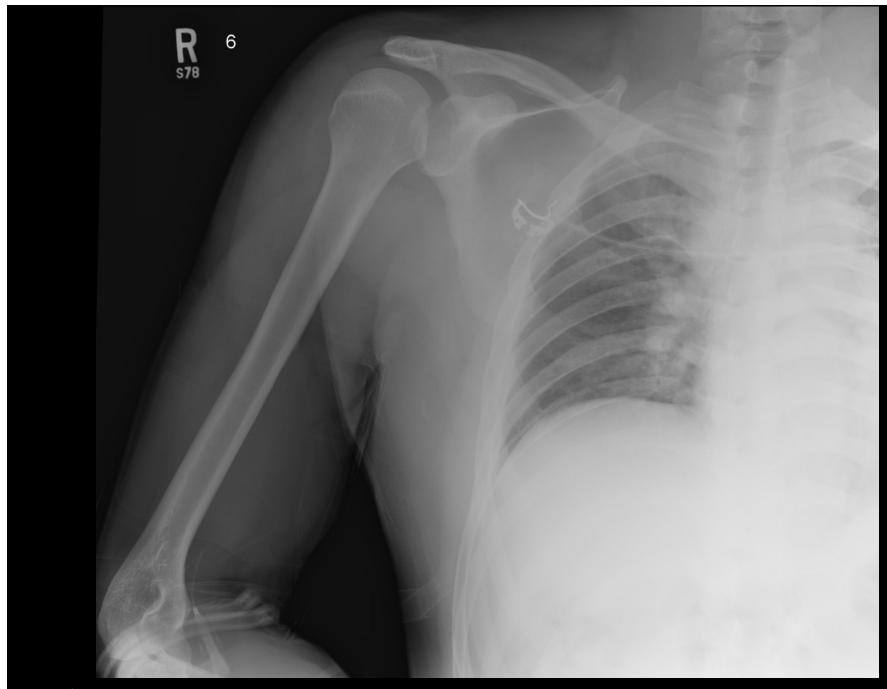

trough sign

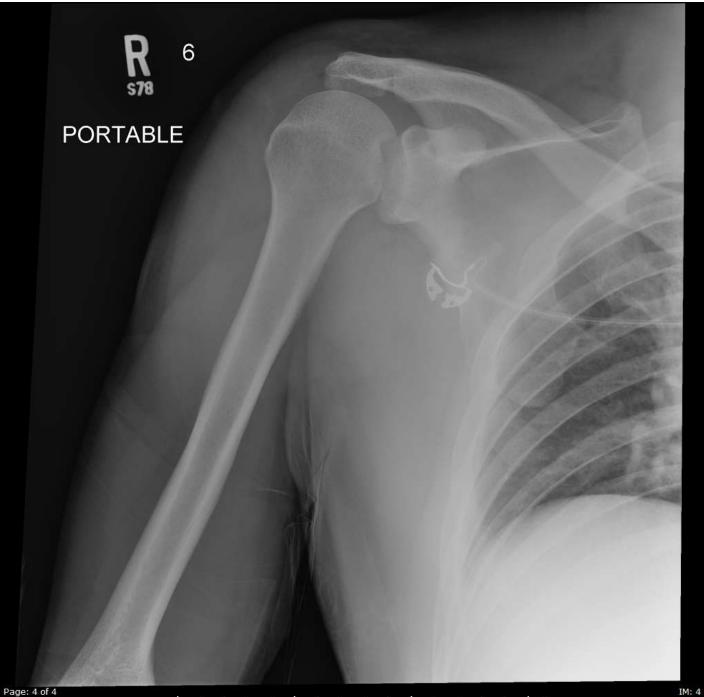

Page: 4 of 4

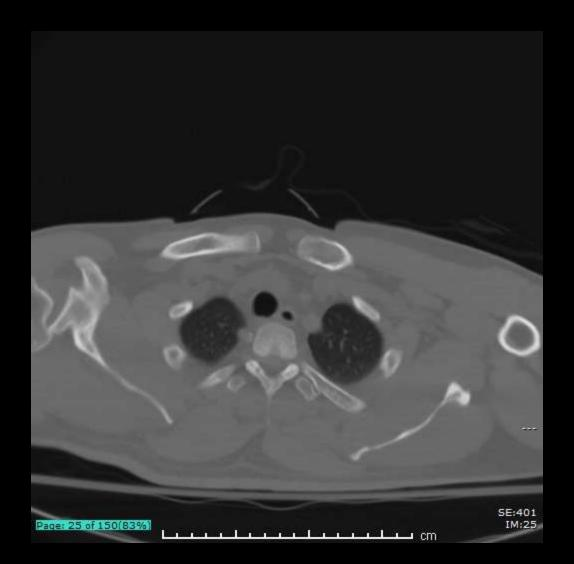



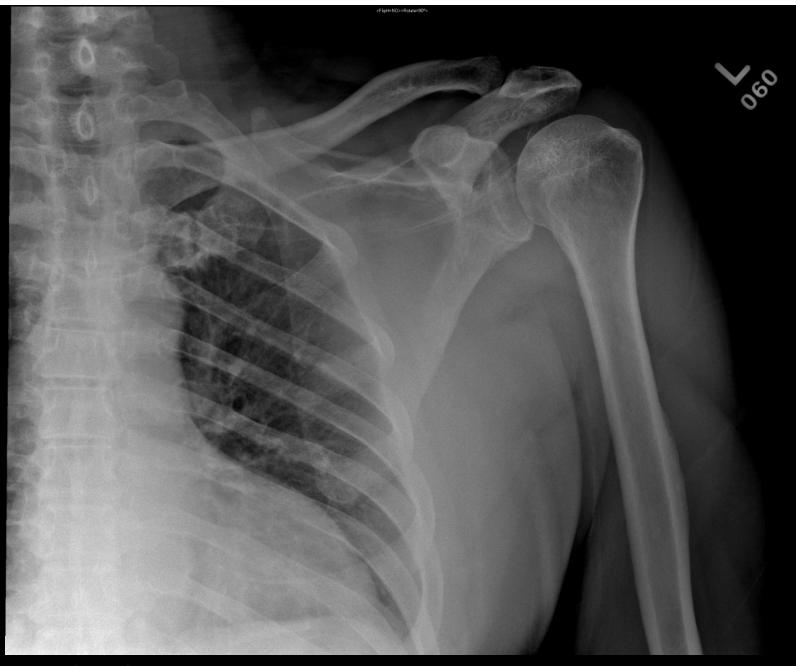

Case courtesy Nick Beckmann

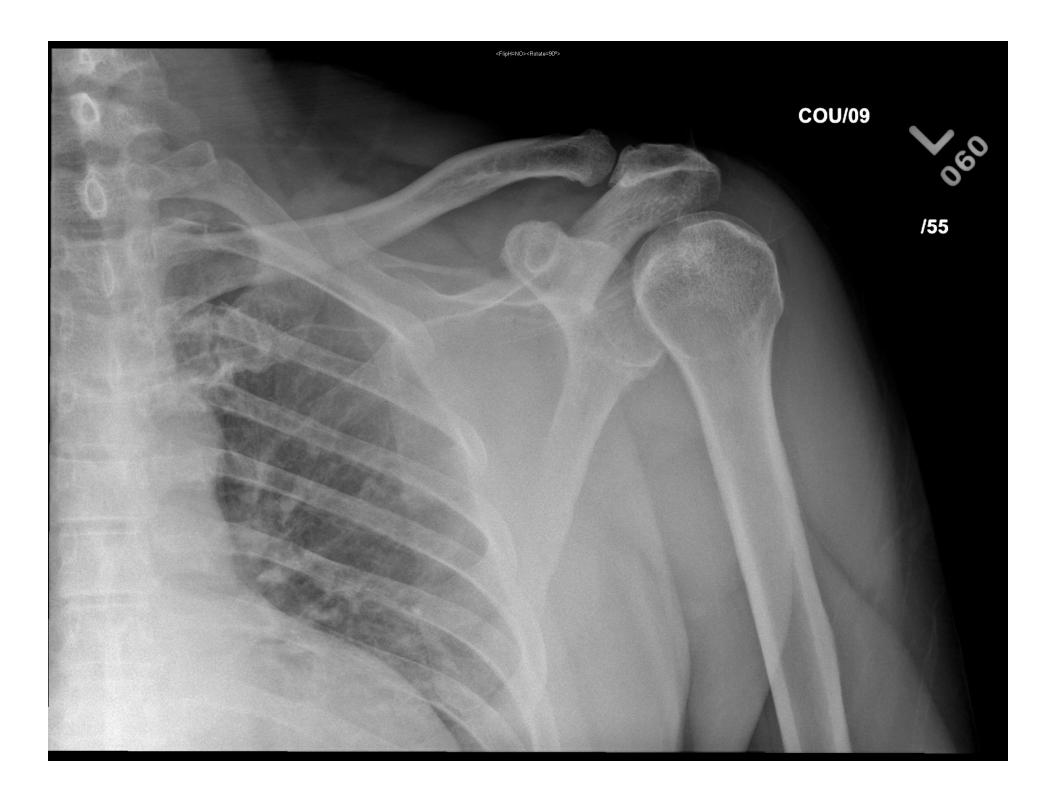

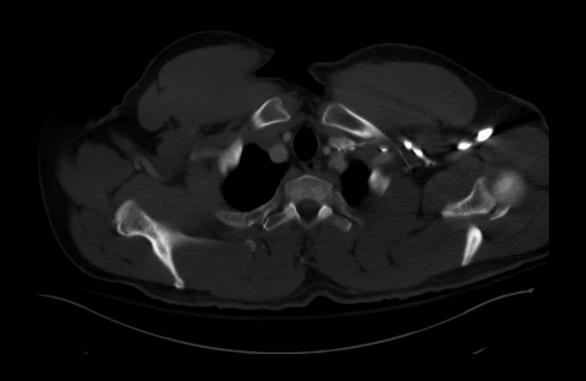



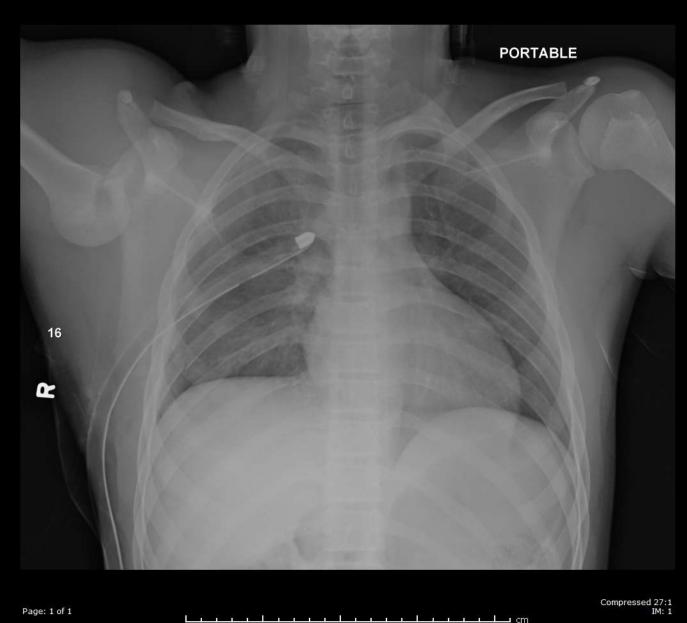

15 year-old male with head on MVC at 70 mph with ejection; ulnar nerve distribution deficits

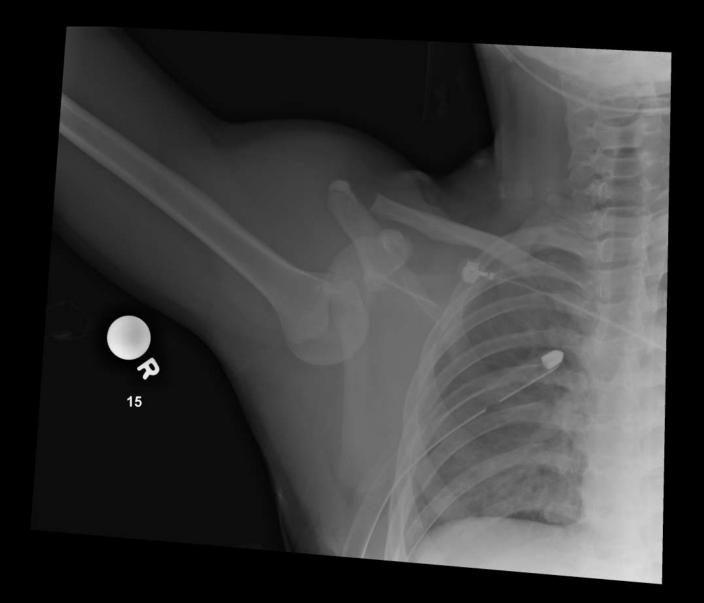

Compressed 27:1 IM: 1

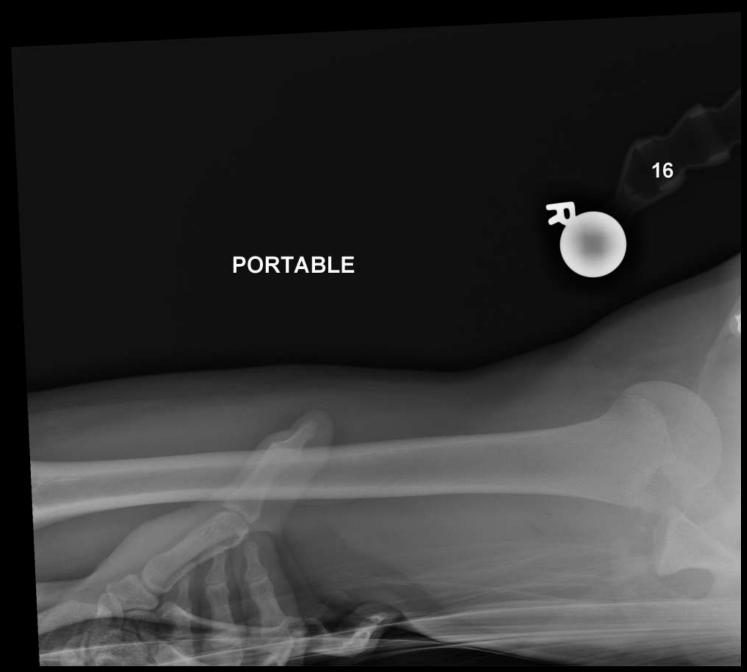

Compressed 27:1 IM: 1

Page: 2 of 2

Luxatio Erecta

- Hyperabducted shoulder
- Neurovascular injury (brachial plexus)
- Tear of inferior joint capsule, rotator cuff
- Fracture of greater and lesser tuberosities

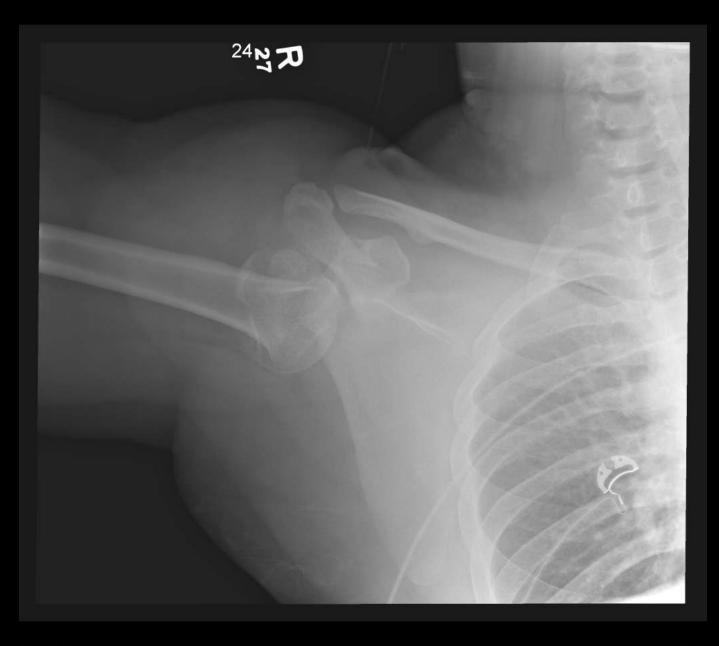

Page: 2 of 2 IM: 6

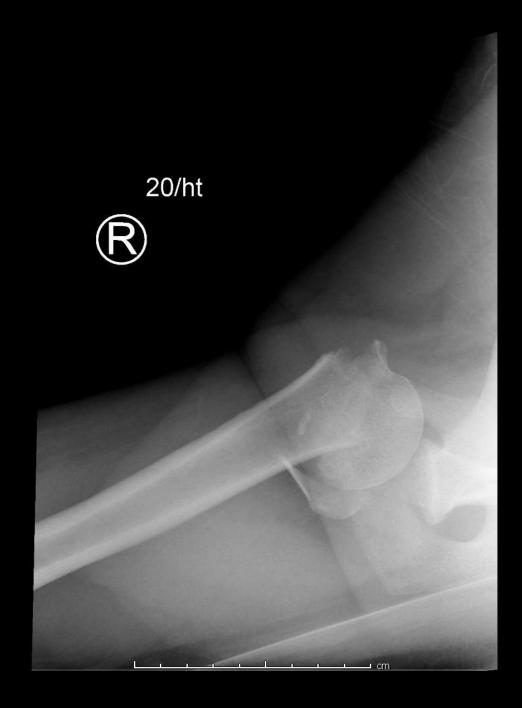

Page: 1 of 2

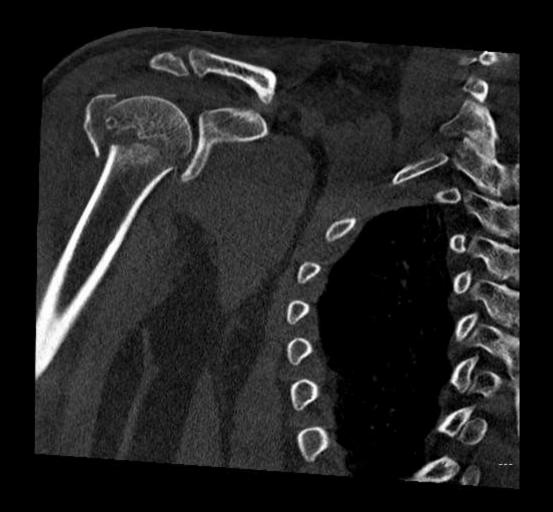

SE:404 Page: 102 of 185 SE:402

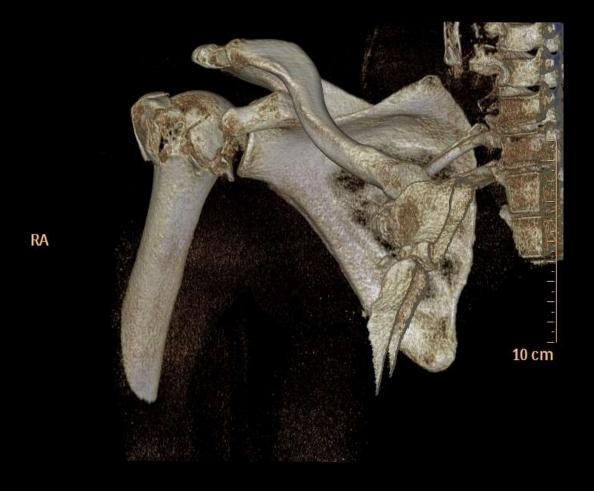

A L

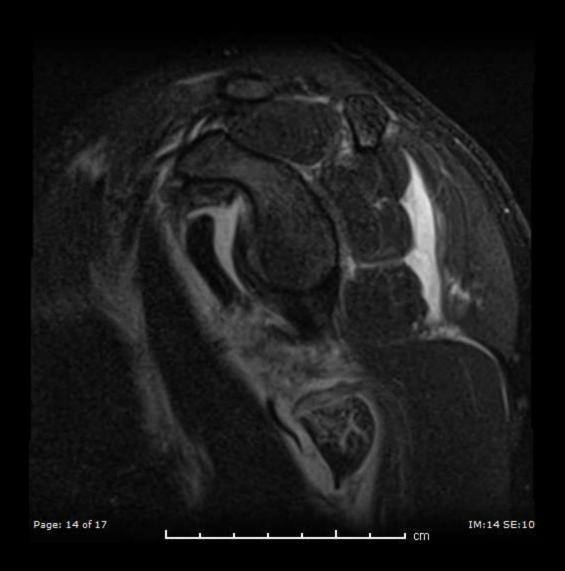

Subscapularis and inferior joint capsule tears

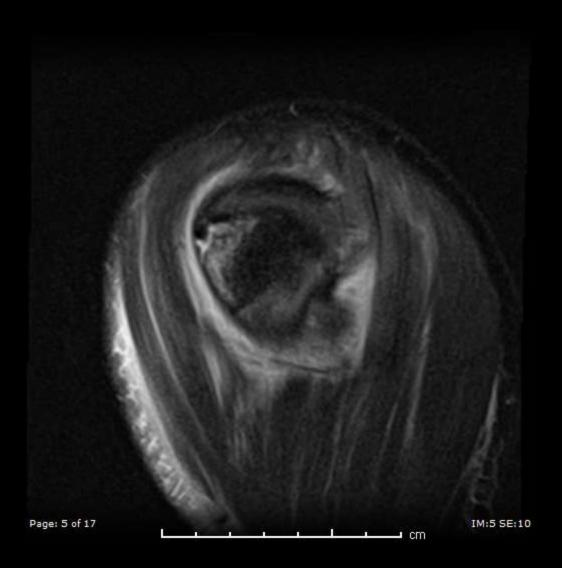

Avulsion of the supraspinatus

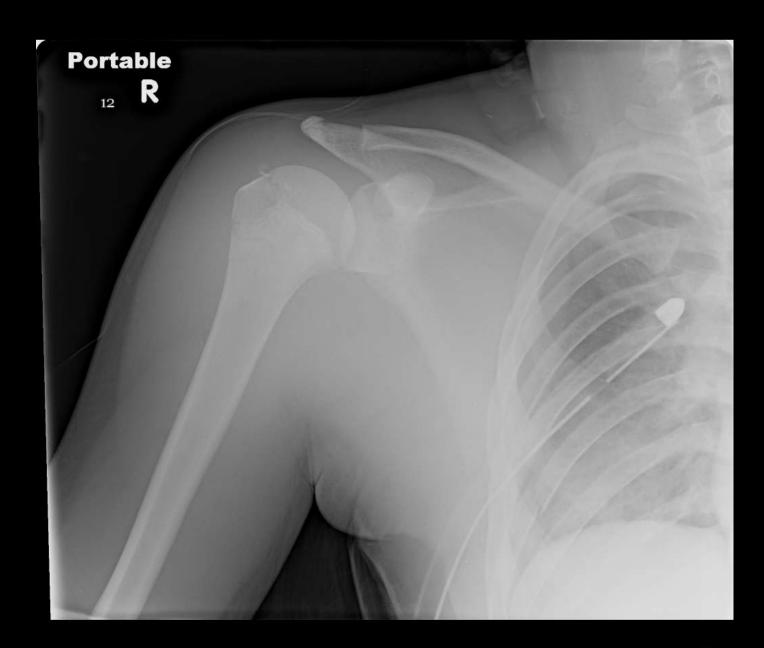

Page: 1 of 2 Compressed 33:1
IM: 1001

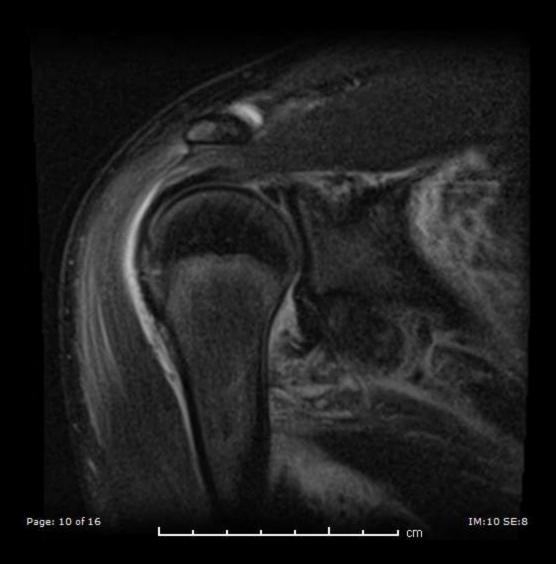

IGHL avulsion



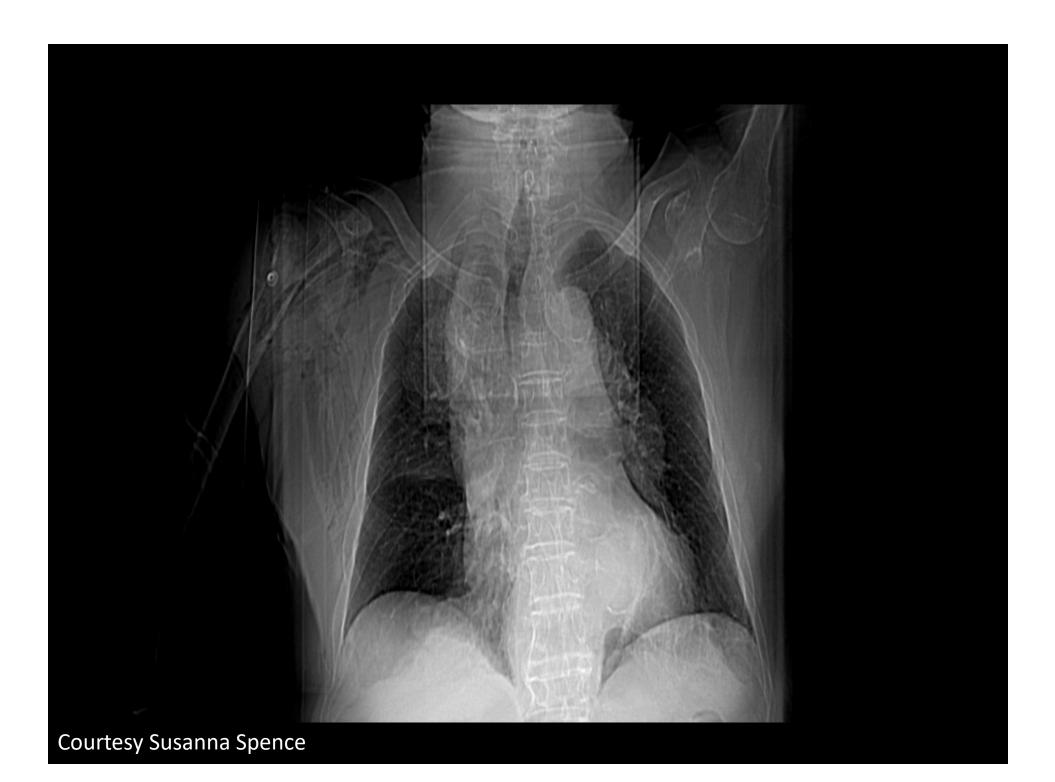

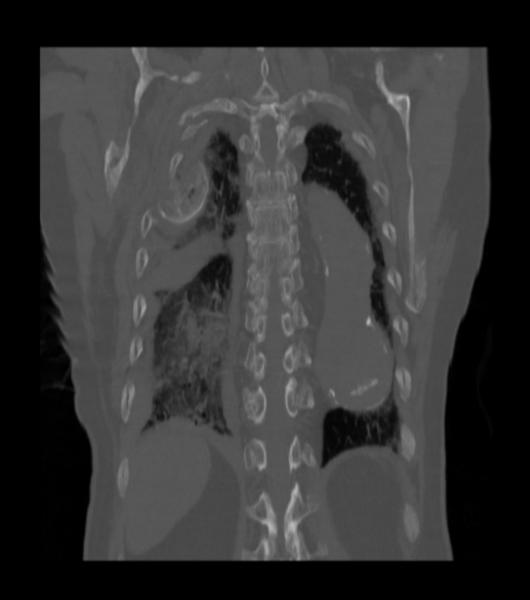

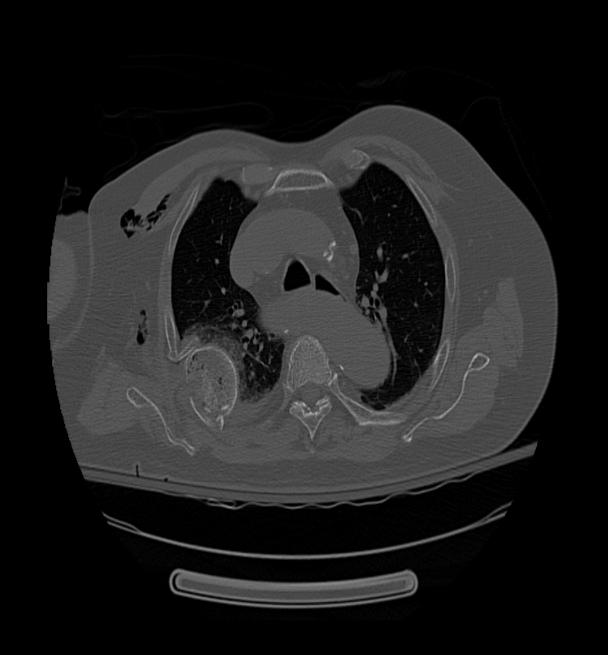

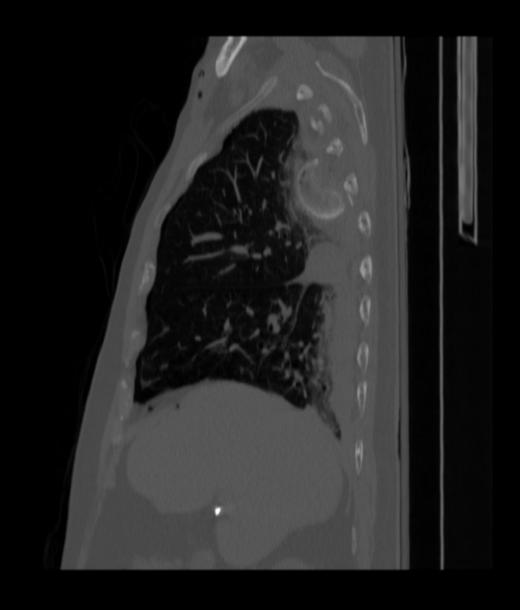



Sternoclavicular Joint Dislocation

- Anterior > Posterior
- Impact upon the shoulder with torque to the clavicle
- Direct impact to sternum
- Posterior dislocation can result in vascular impingement

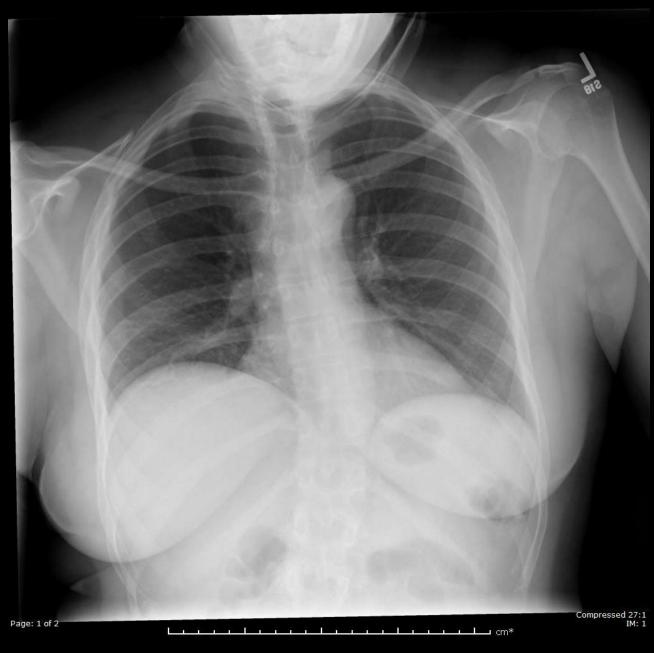

32 year-old female with fall onto right shoulder in adduction after falling down 3 stairs while running

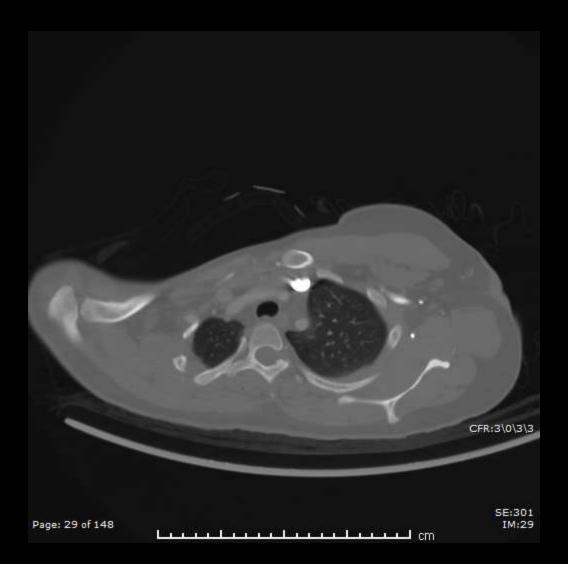

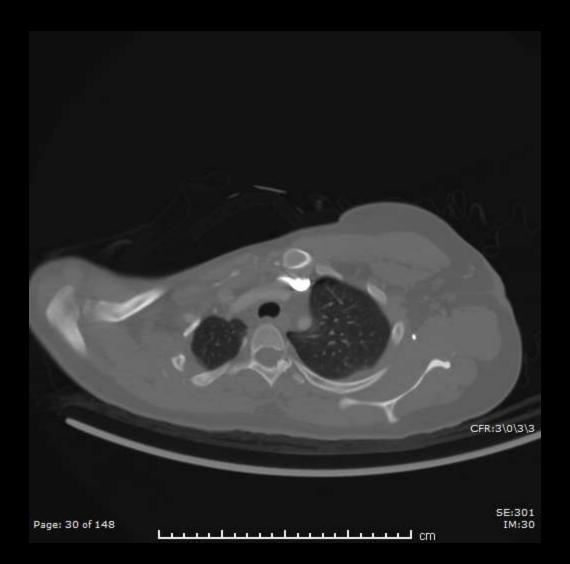

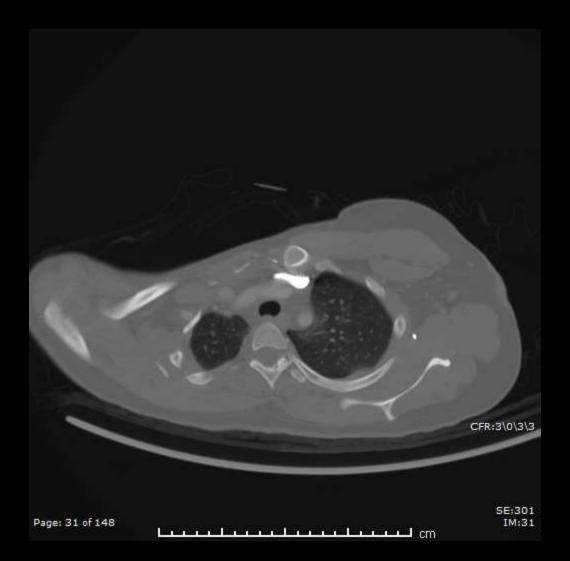

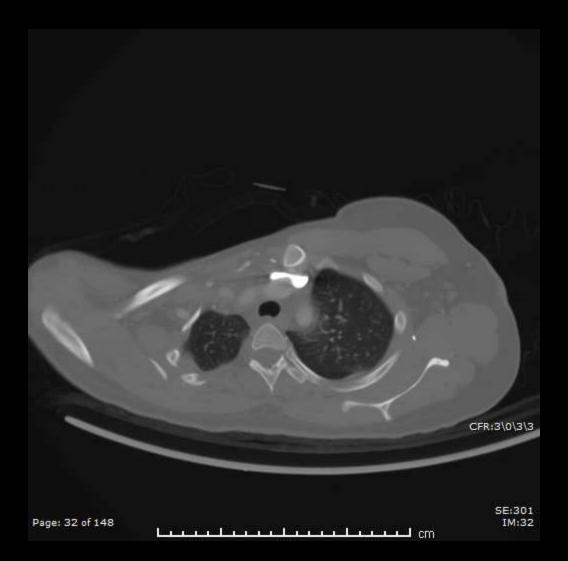

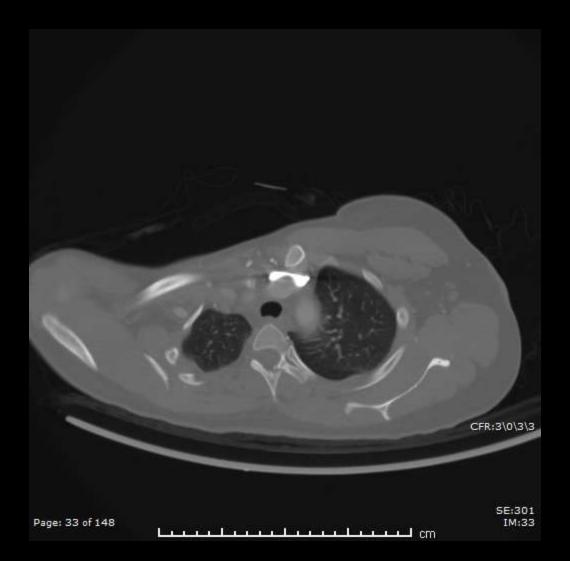

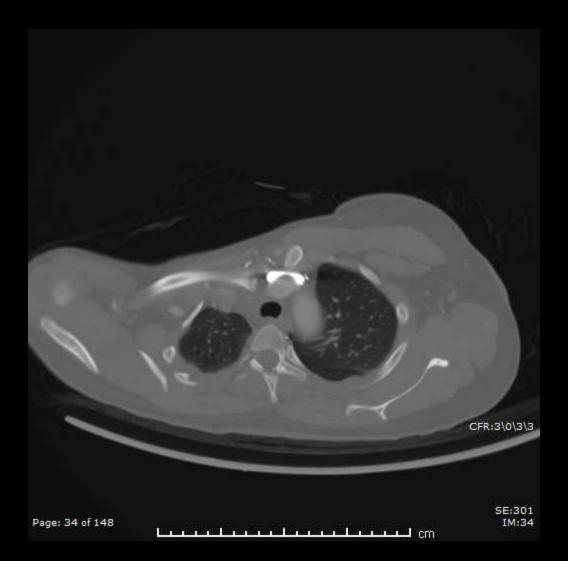

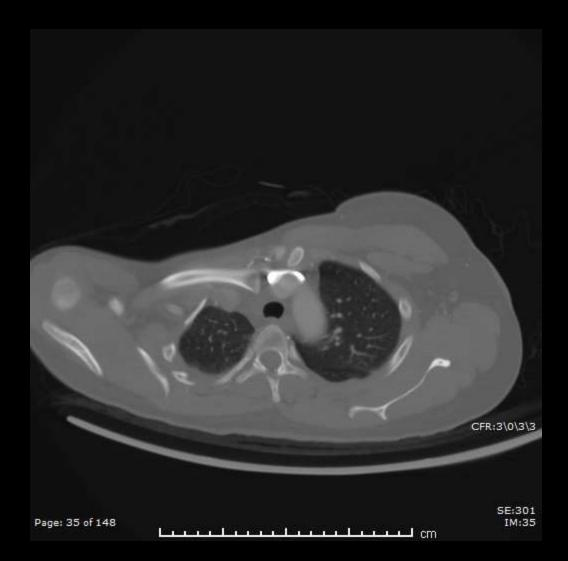

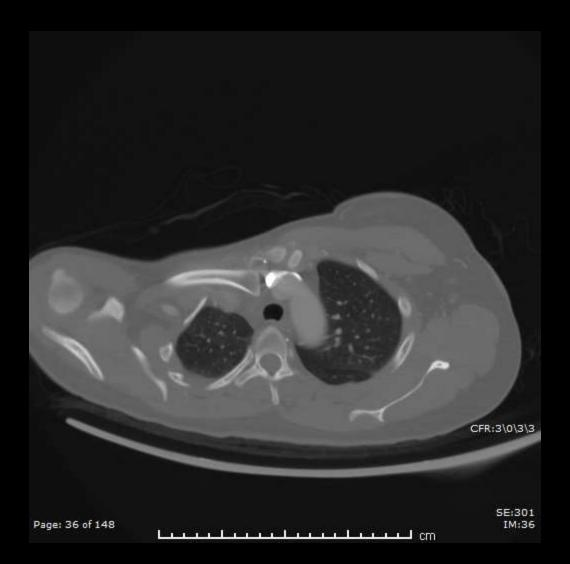

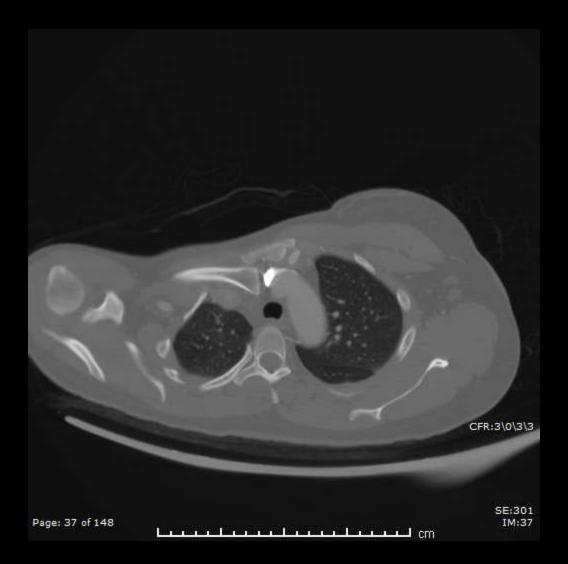

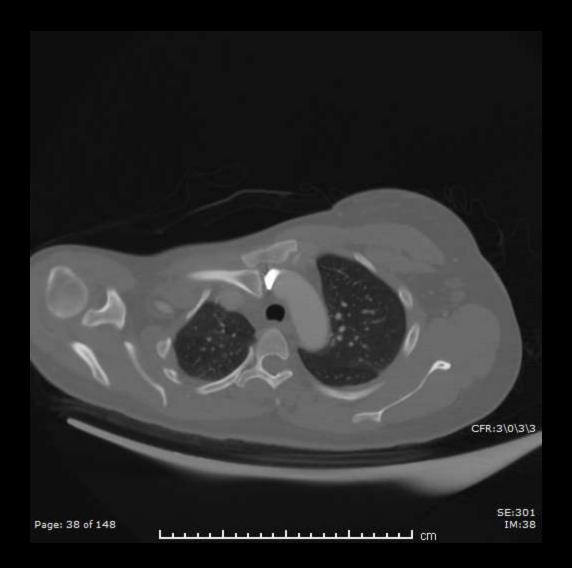

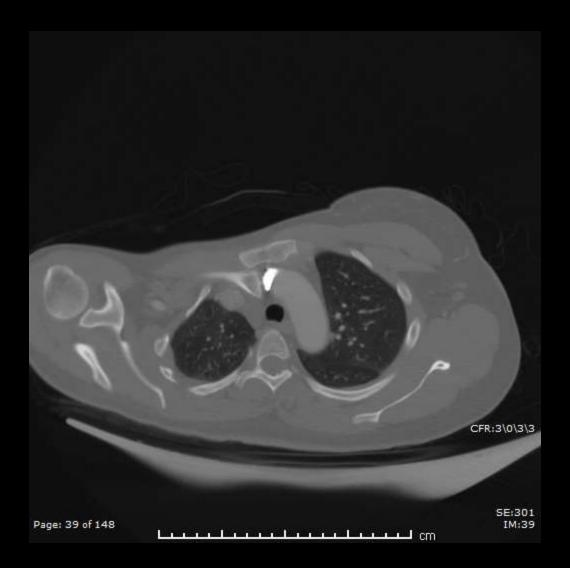

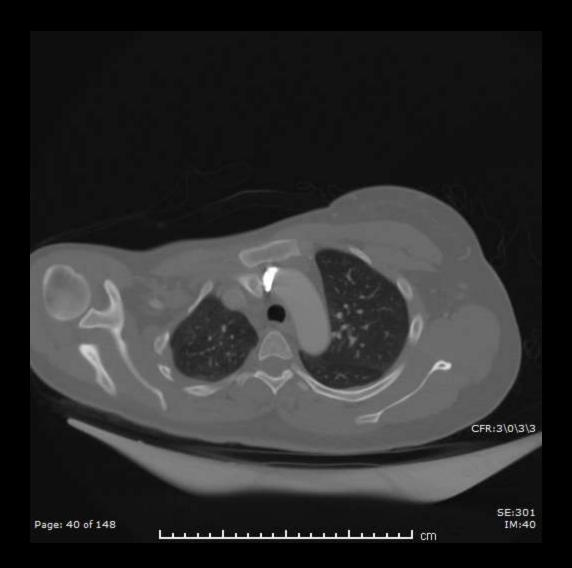

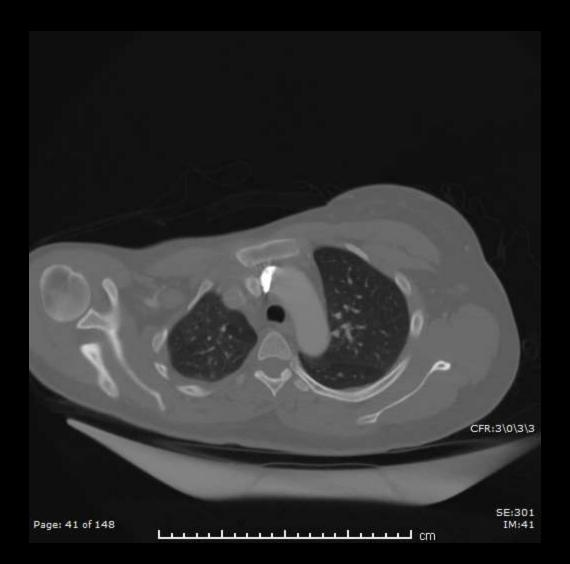



Imaging

- Asymmetry in position of the clavicular head
- CT
- Serendipity view
 - posterior dislocation = inferior
 - anterior dislocation = superior

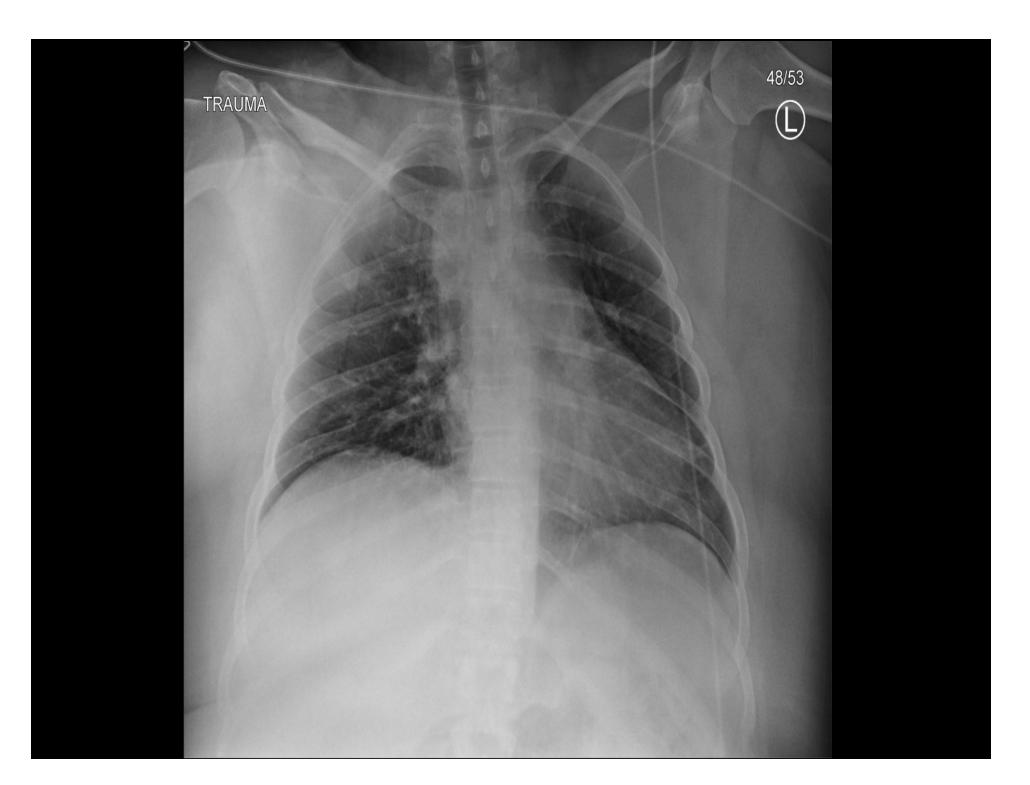

R#8/39

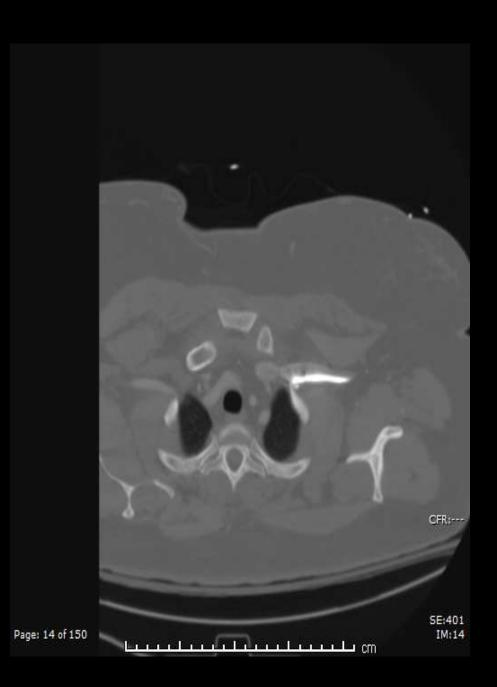

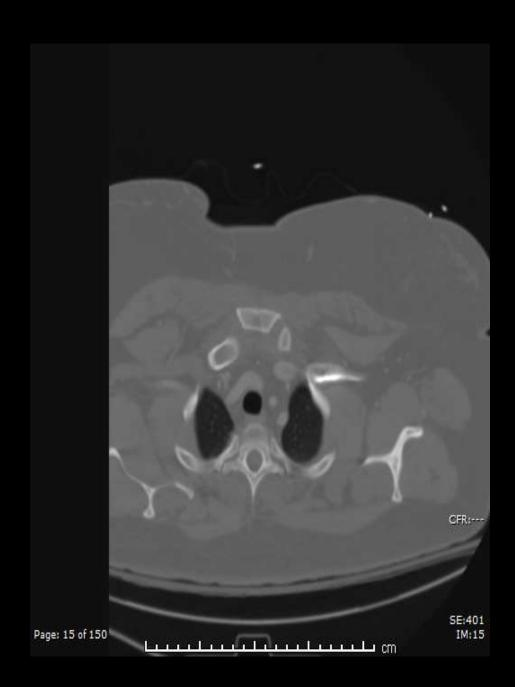

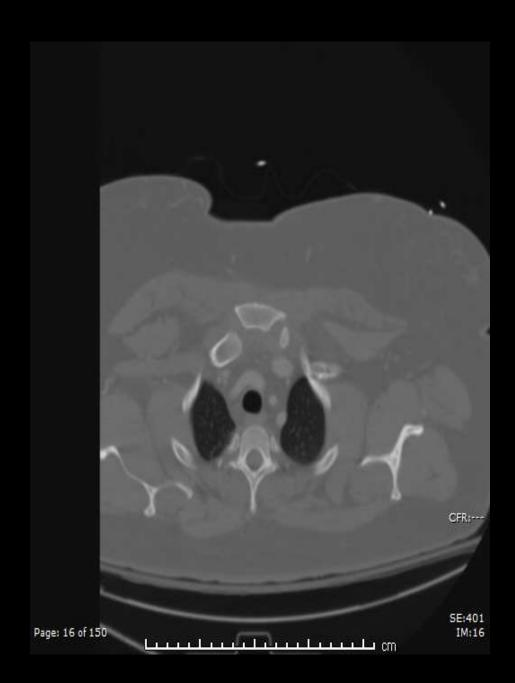

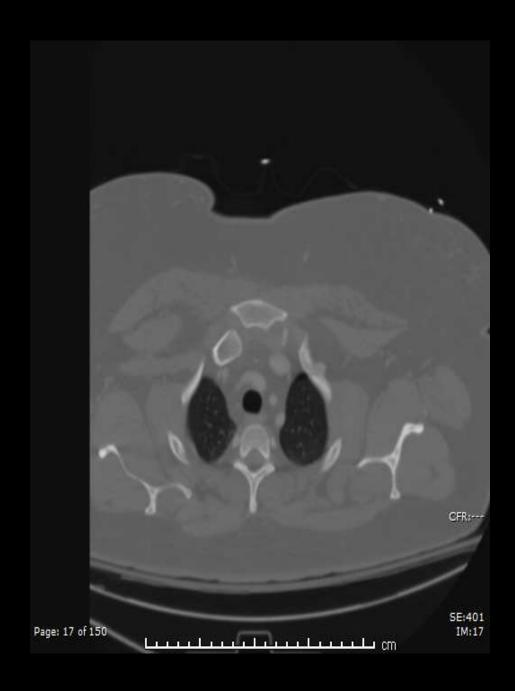

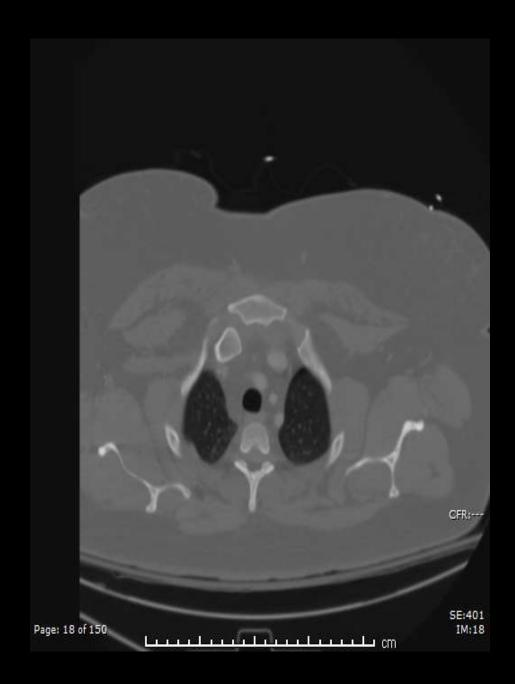

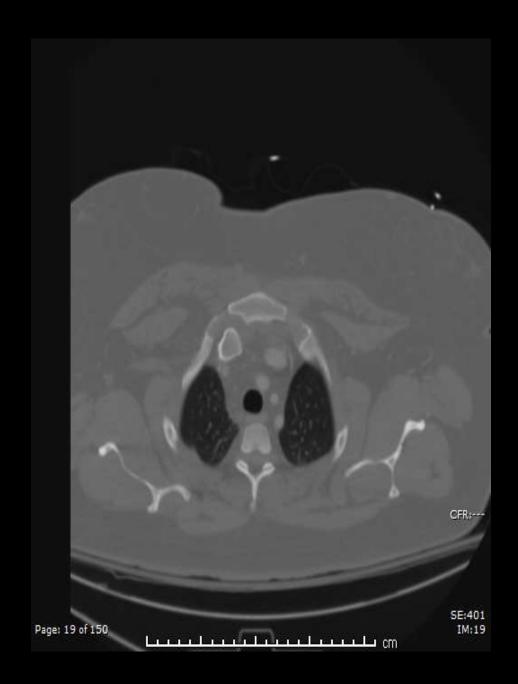



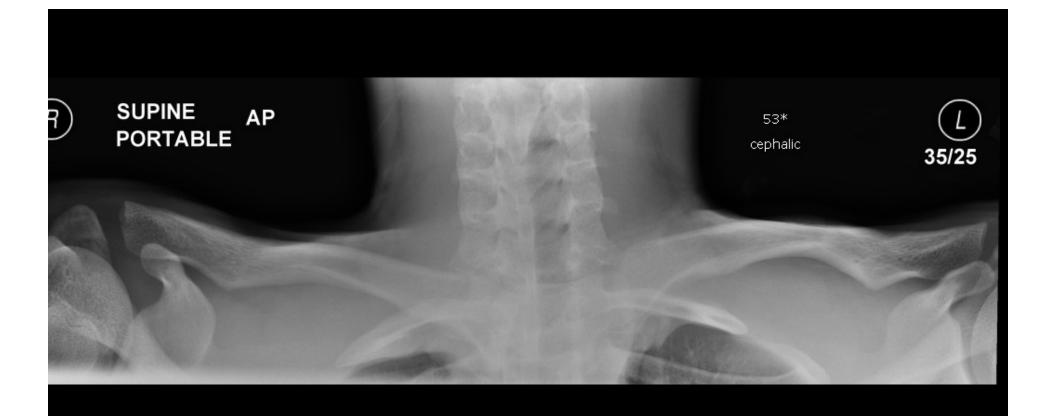

16-year-old male s/p football injury (pile up) with right SC dislocation; Serendipity view

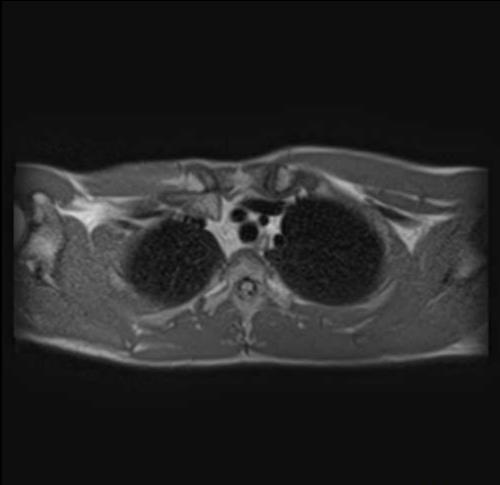

Page: 9 of 16 IM:9 SE:5001

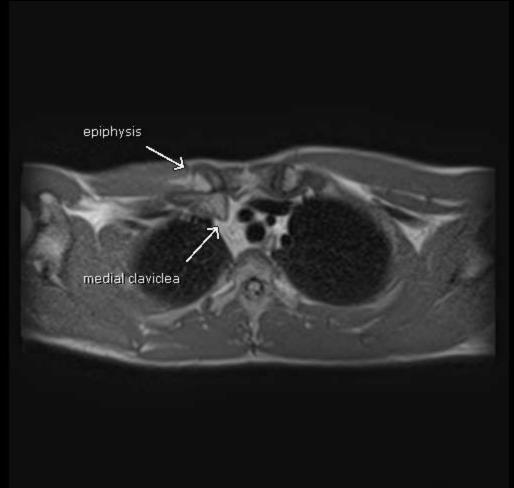

Page: 9 of 16

IM:9 SE:5001

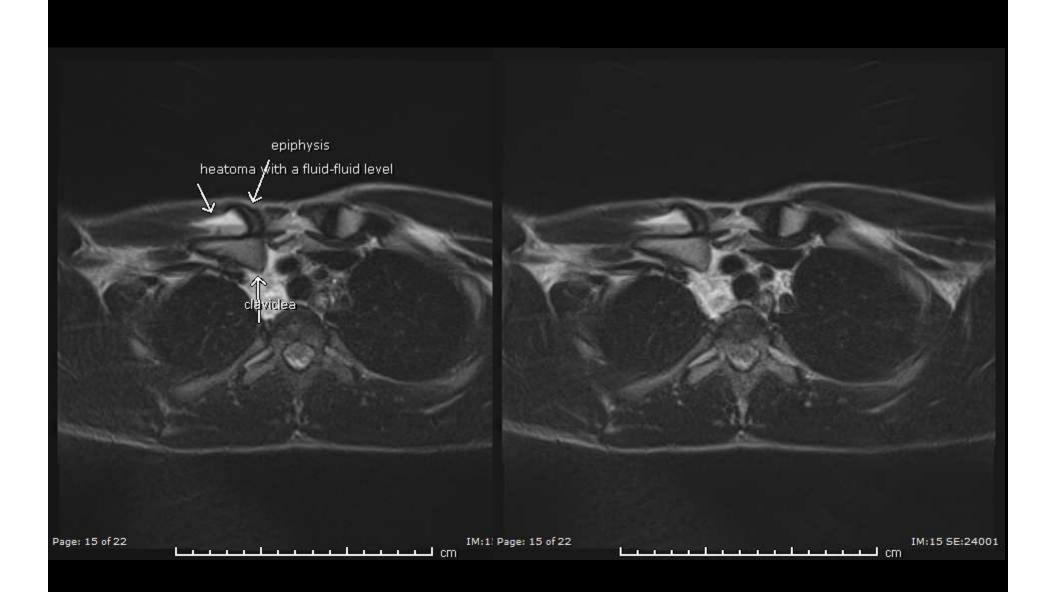

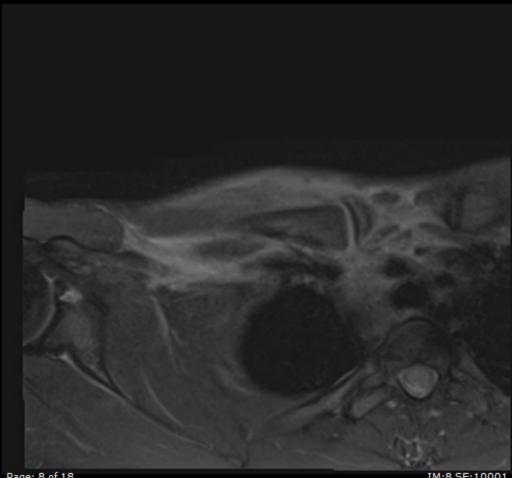

Page: 8 of 18 IM:8 SE:10001

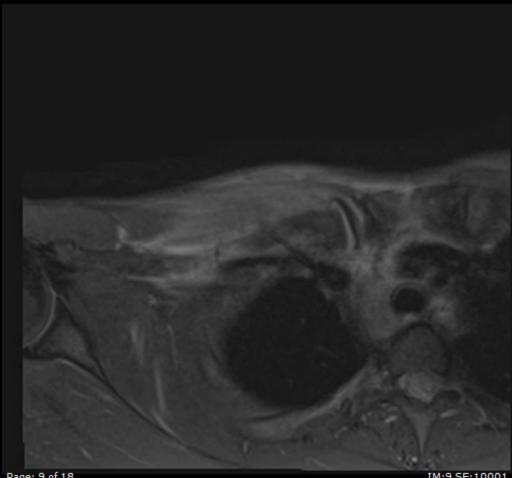

Page: 9 of 18 IM:9 SE:10001

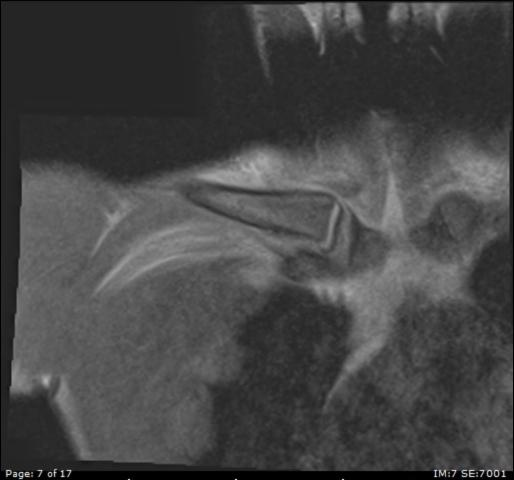

Page: 7 of 17 **→** cm

Transphyseal Sternoclavicular Dislocation

With permission from Nicholas Beckmann

Scapulothoracic Dissociation

- Close forequarter amputation
- Diagnosed by physical exam (lack of pulses and neurologic deficit)

Scapulothoracic Dissociation

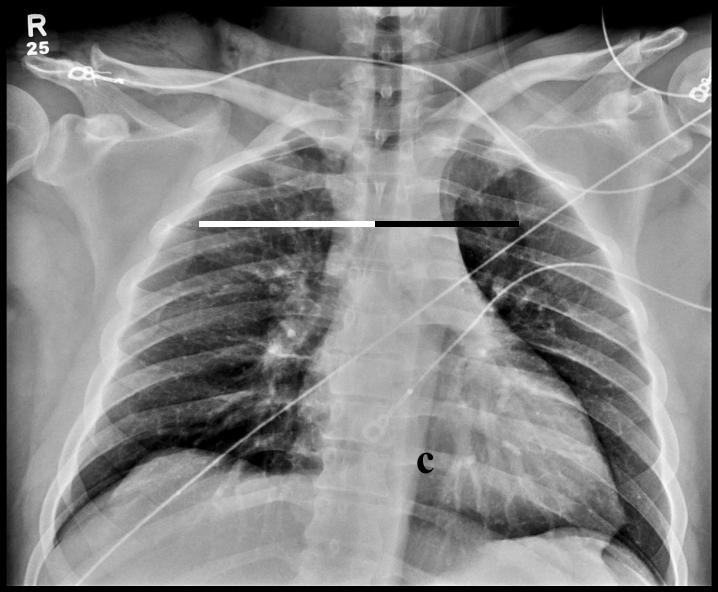

With permission from Nicholas Beckmann

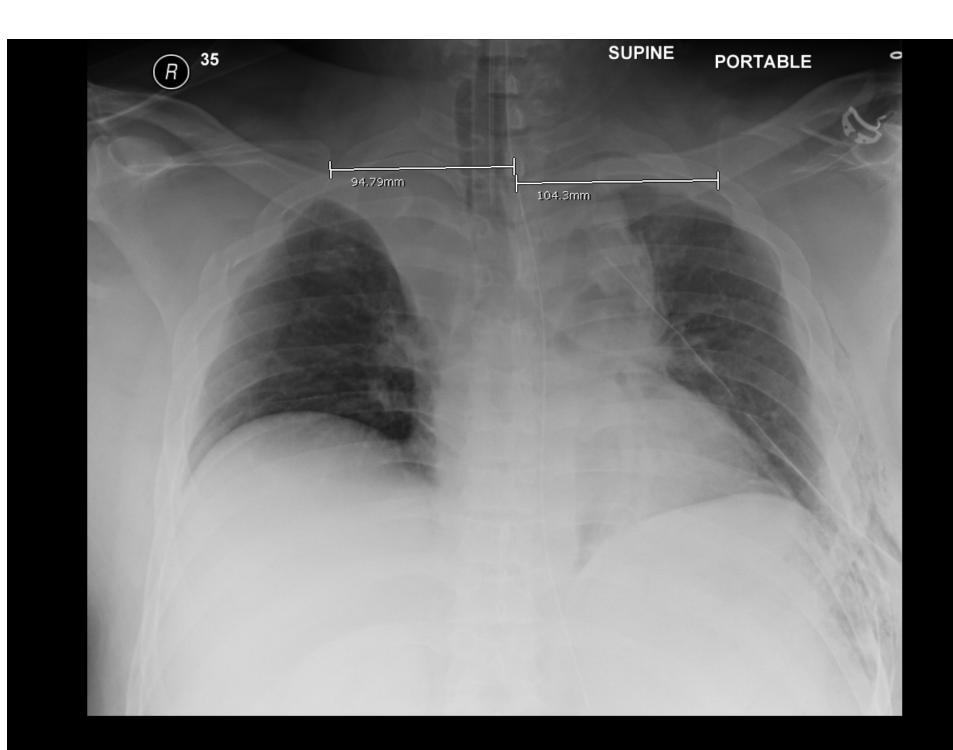

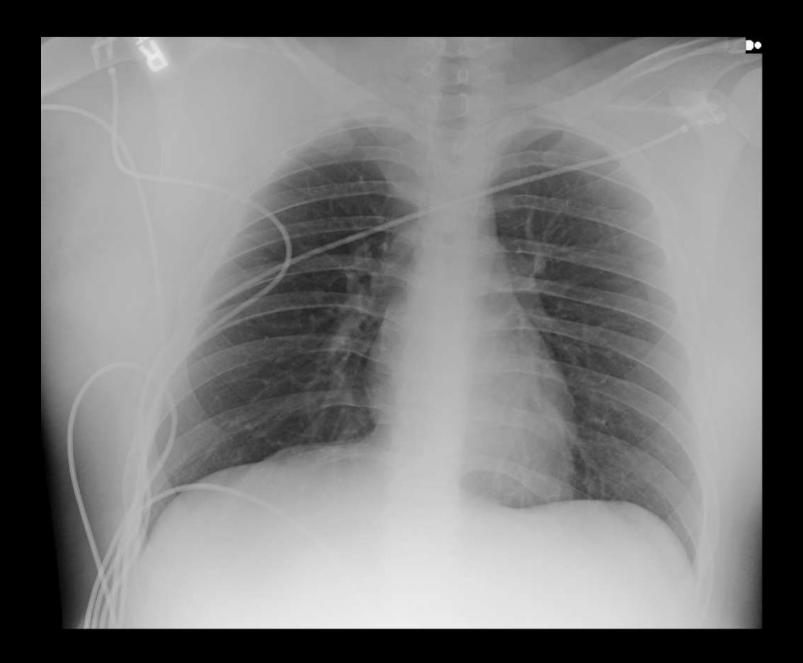

Page: 1 of 4

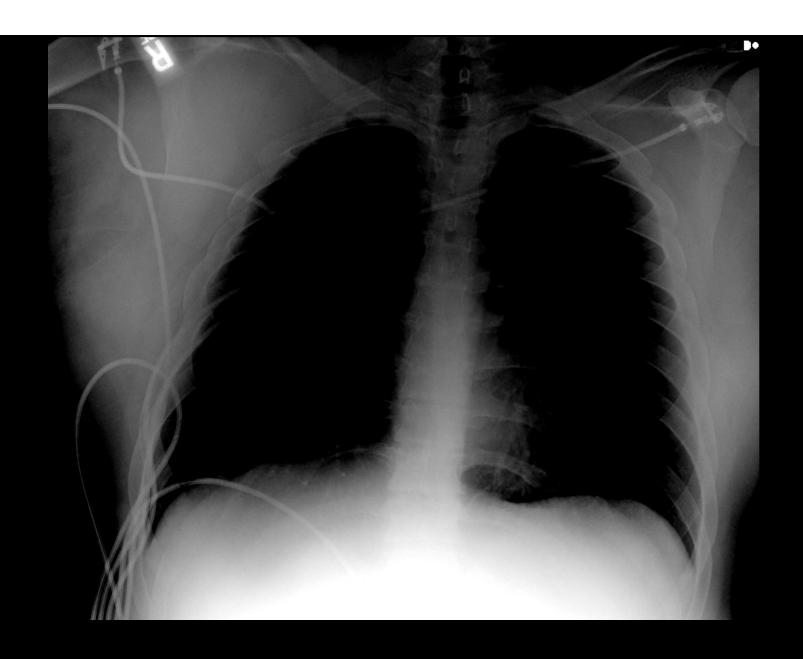

Non—overlap of the scapula and ribcage

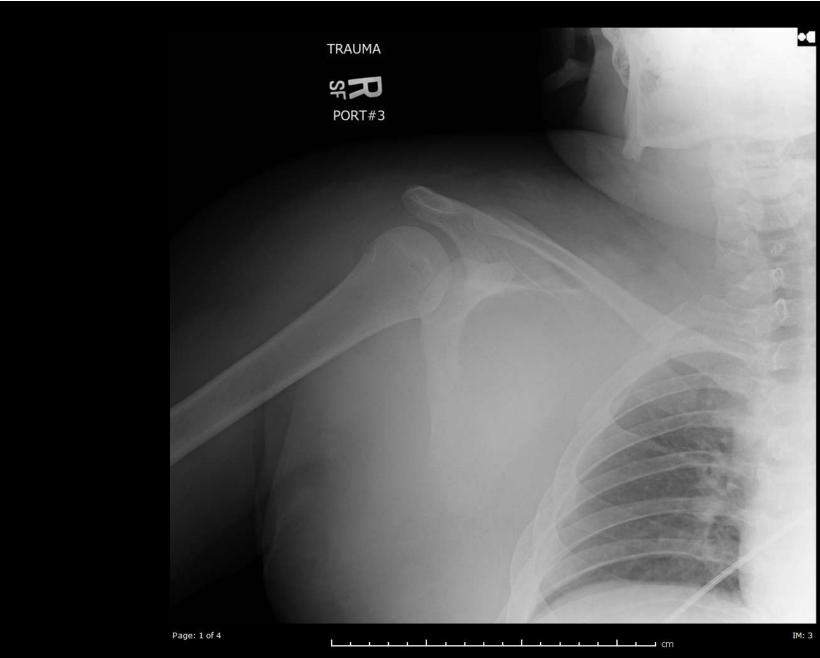

19 yo male s/p MVC rollover, unrestrained passenger; found to have pulseless RUE

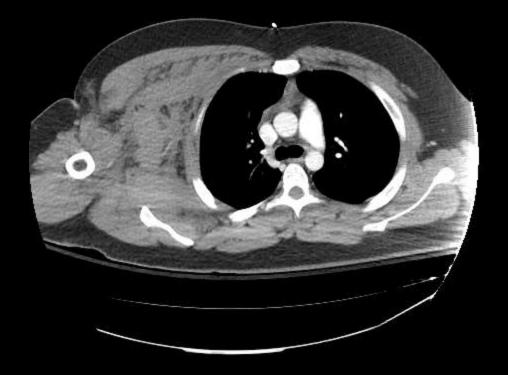

Page: 24 of 135 (85%) IM: 24 SE: 2

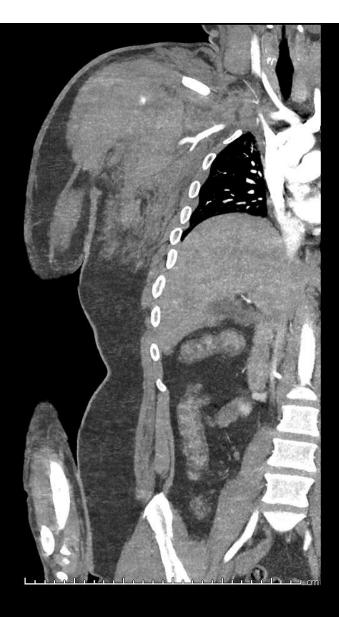

Page: 43 of 100

IM: 43 SE: 9

Abrupt cutoff of arterial supply



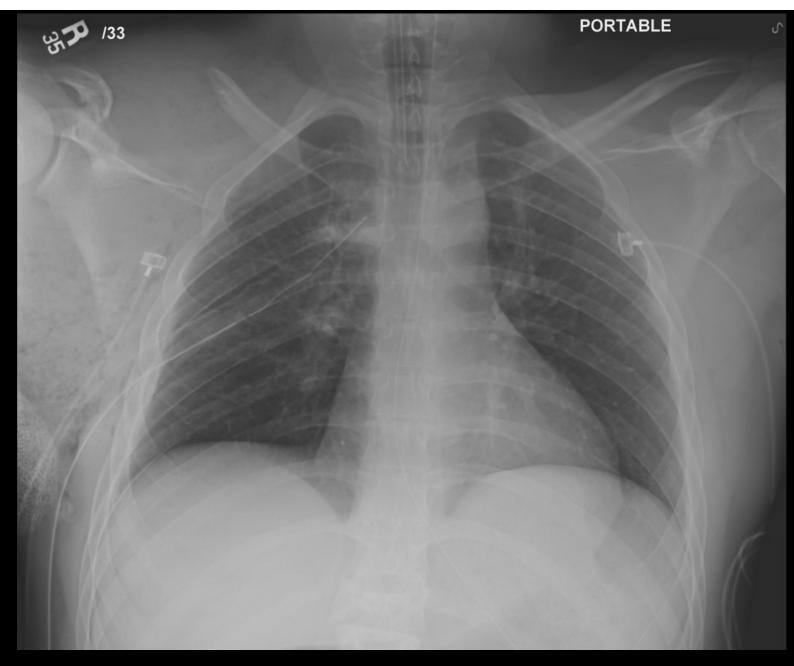

25 yo MCC at highway speeds, hit guard rail; asymmetric position of the scapula

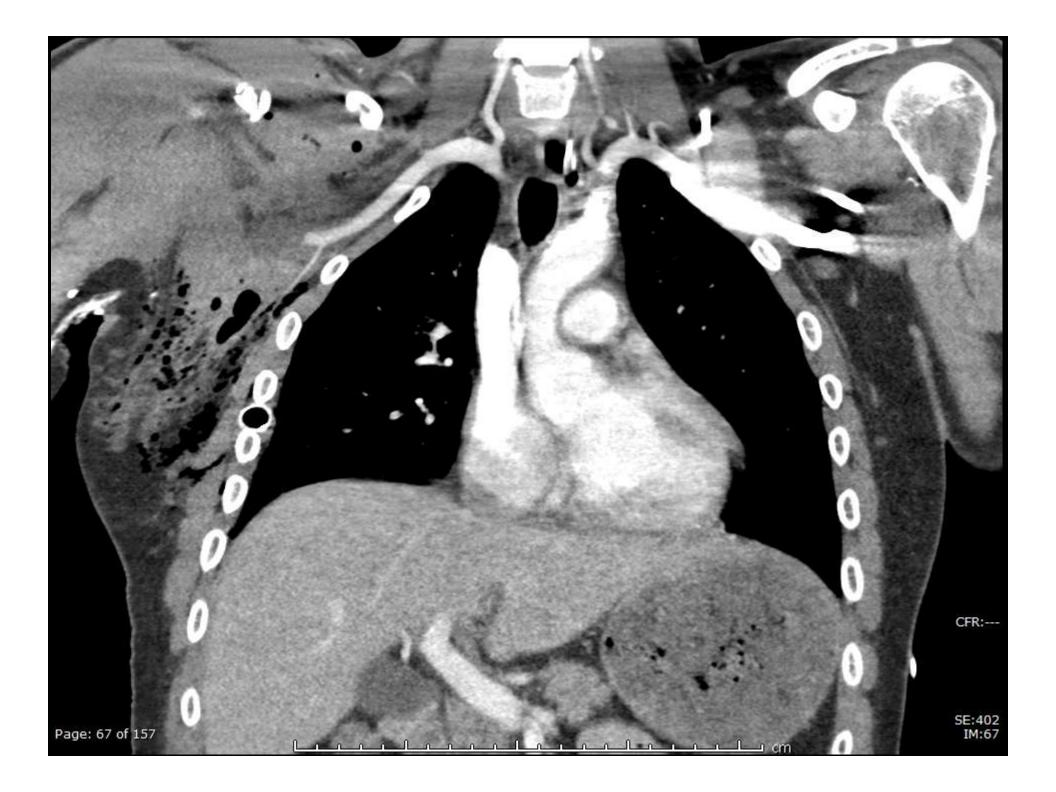

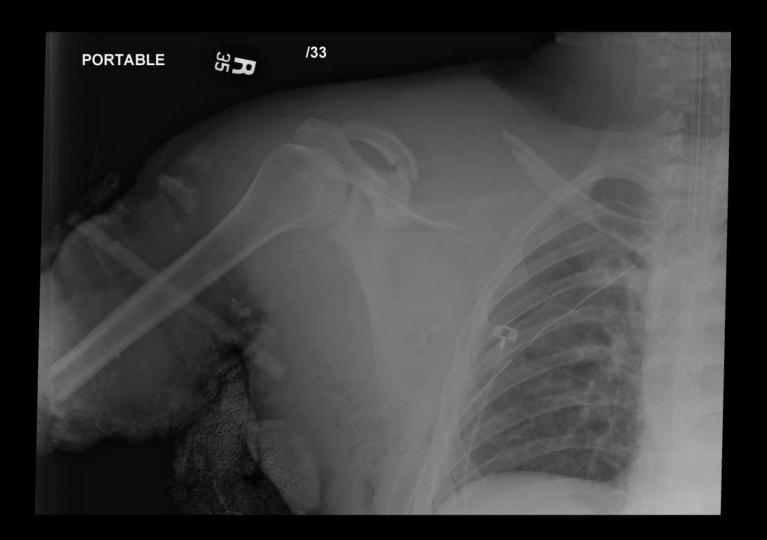

Page: 1 of 2



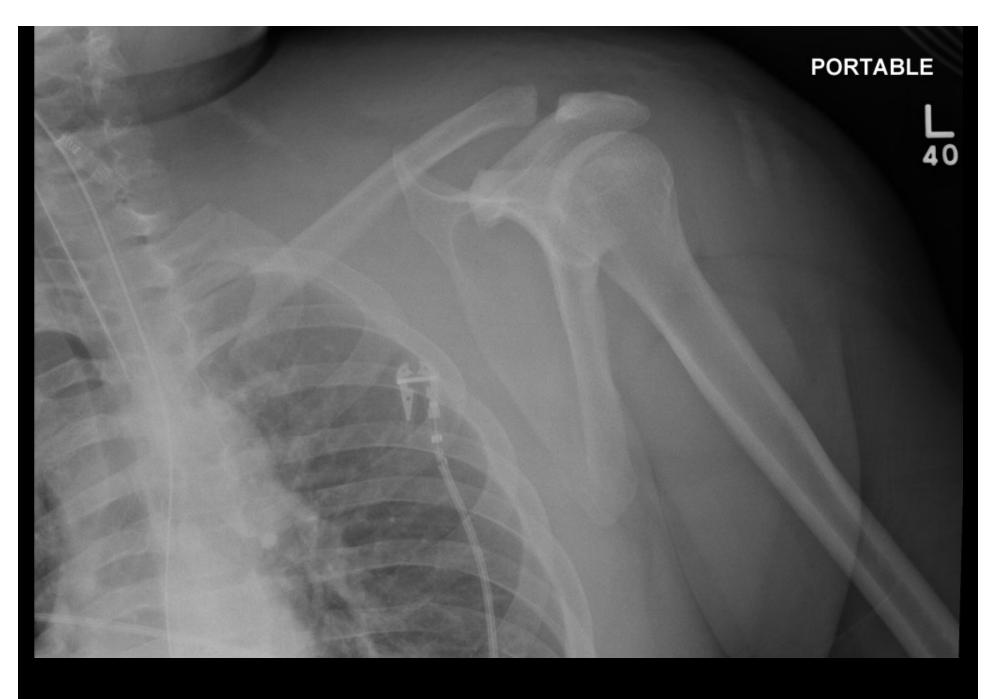

30-year-old male MCC vs Truck



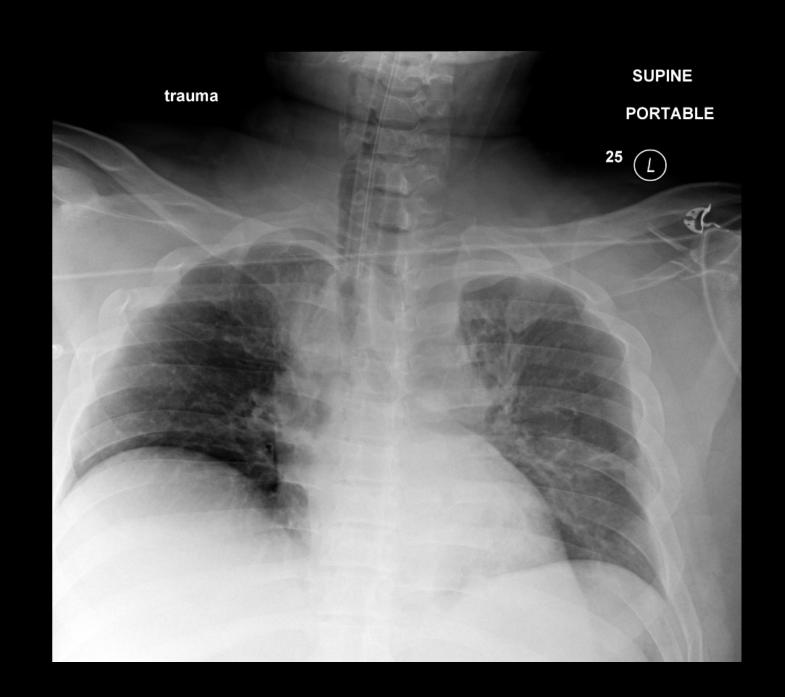

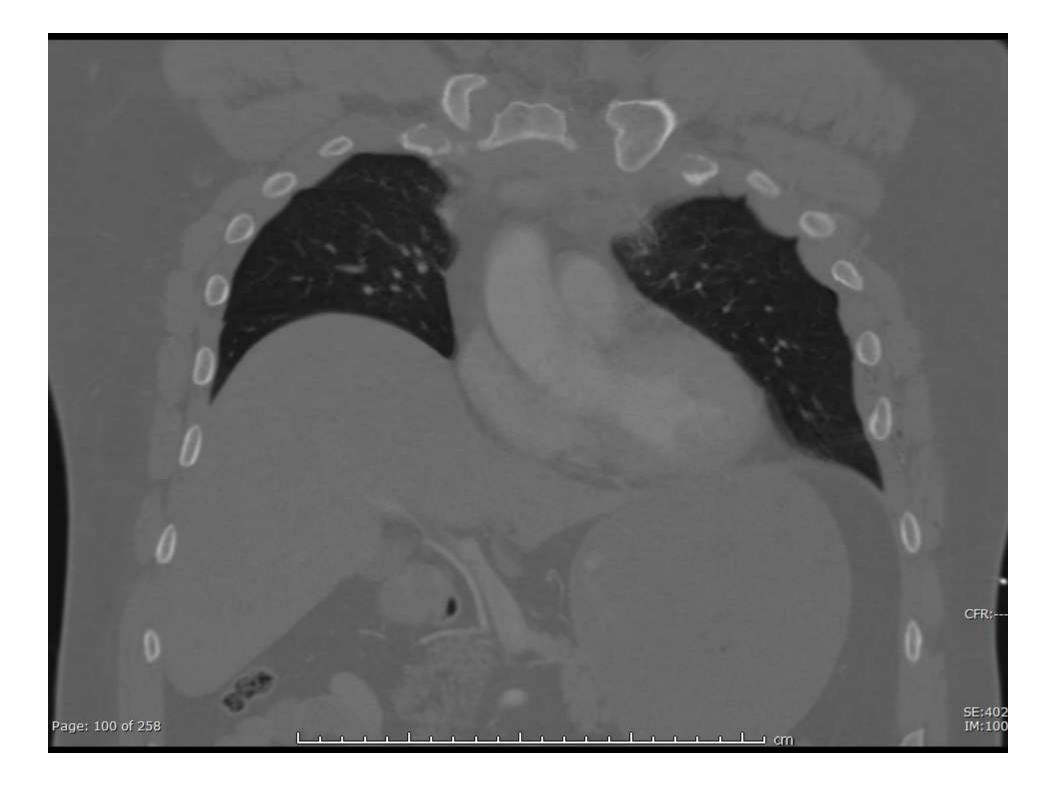



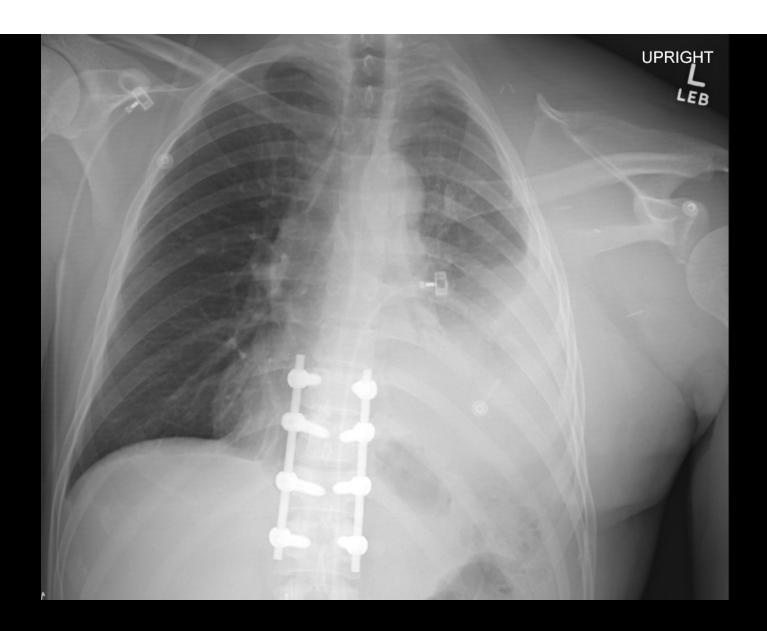

Avulsion

- Greater tuberosity
- Coracoid process
- Biceps
- Latissimus dorsi/Pectoralis

Greater Tuberosity

- Avulsion (osteoporosis), impaction
- Variant of Hill Sachs

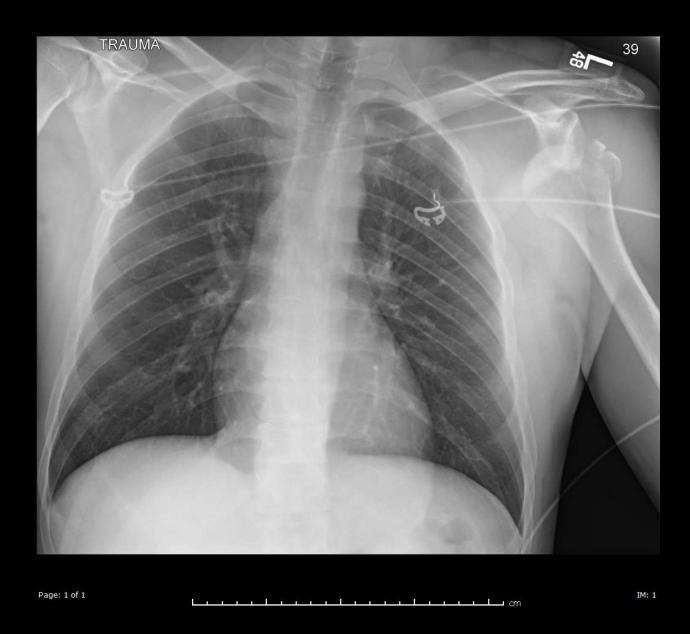

33 year-old s/p MCC with obvious shoulder deformity

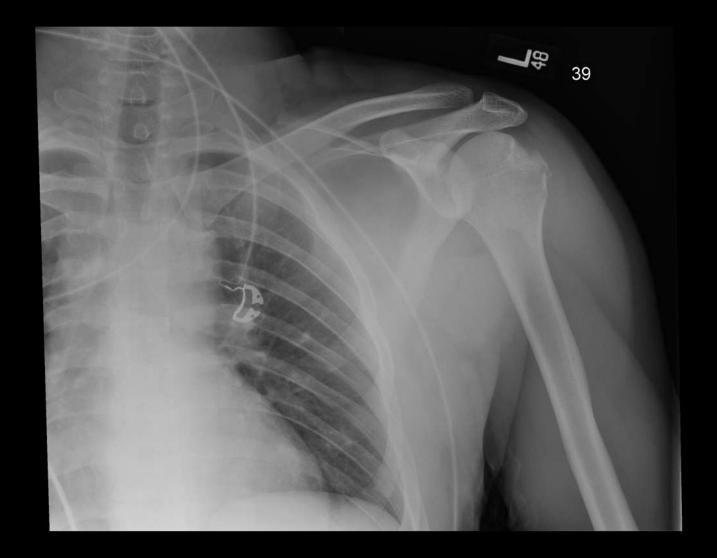

Page: 1 of 1



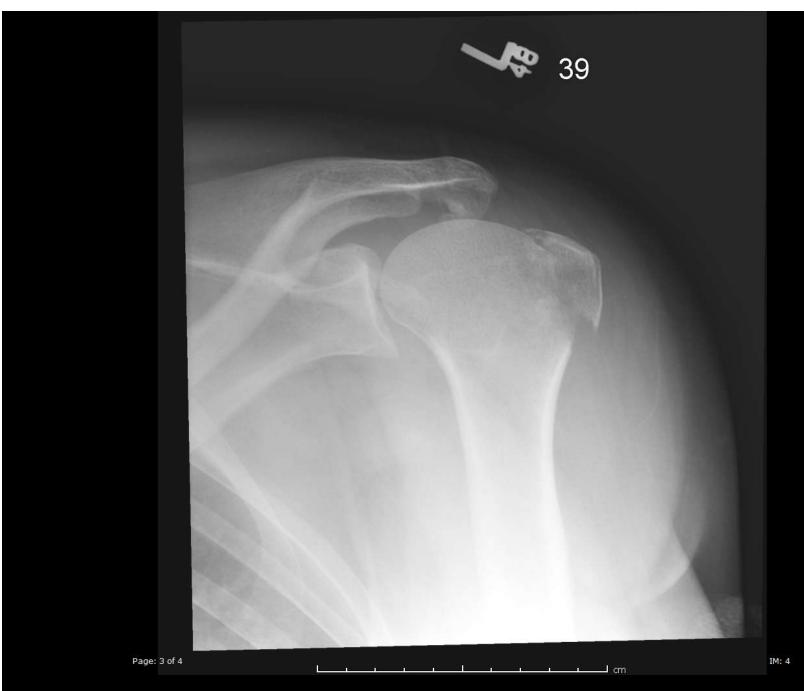

36 year-old MV vs Ped; car traveling at 30 mph, struck pt on left side



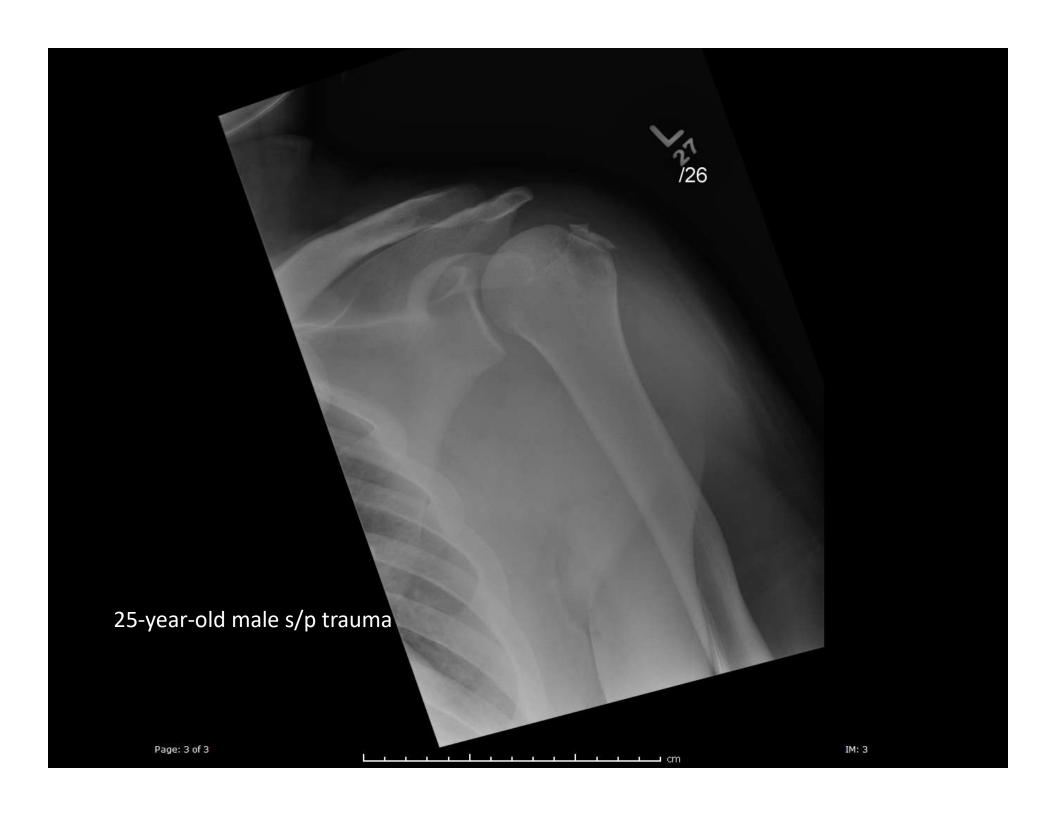

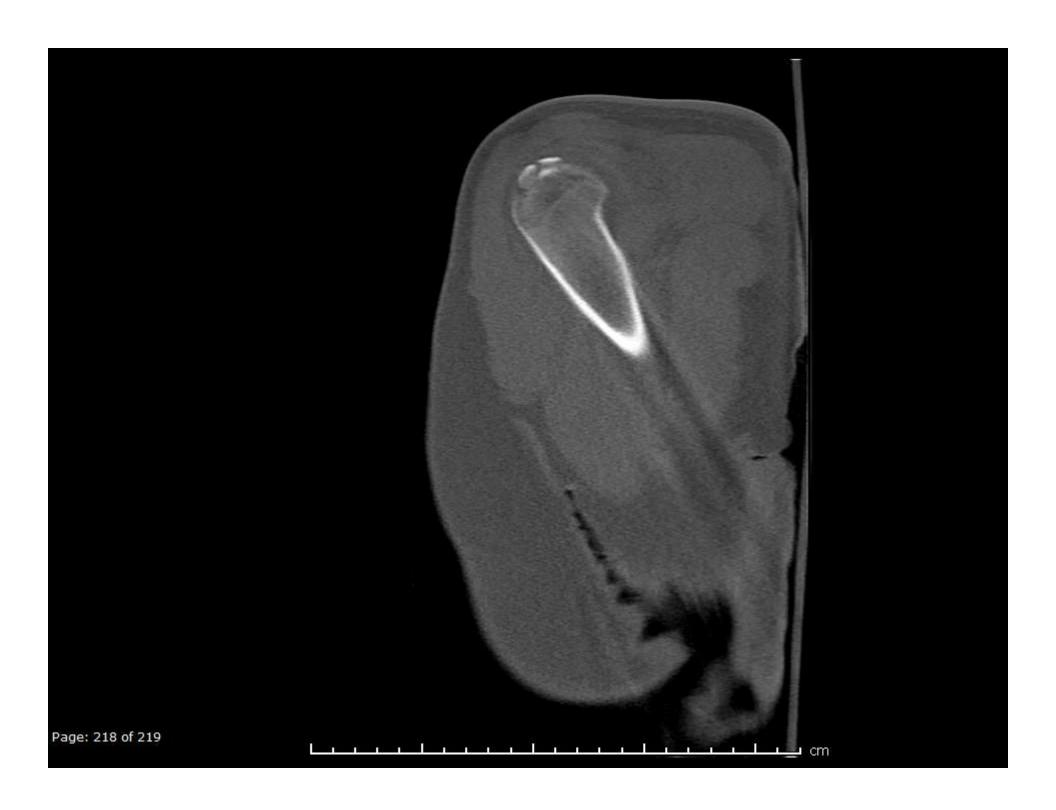

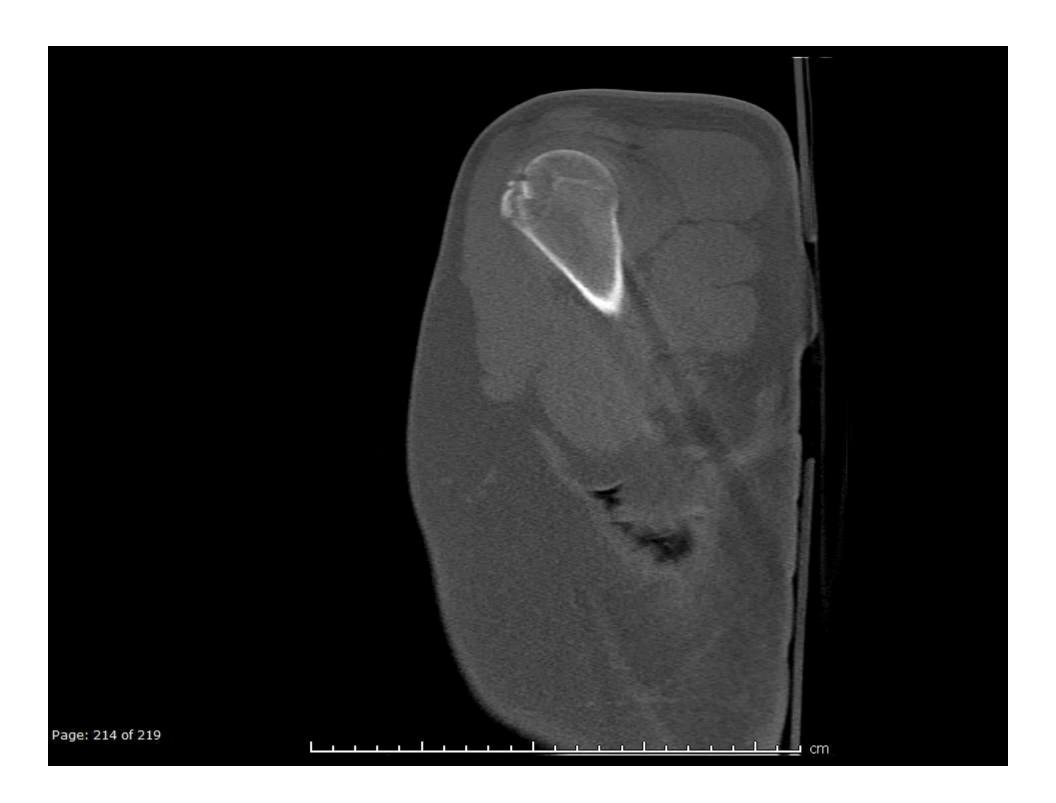

Coracoid Process

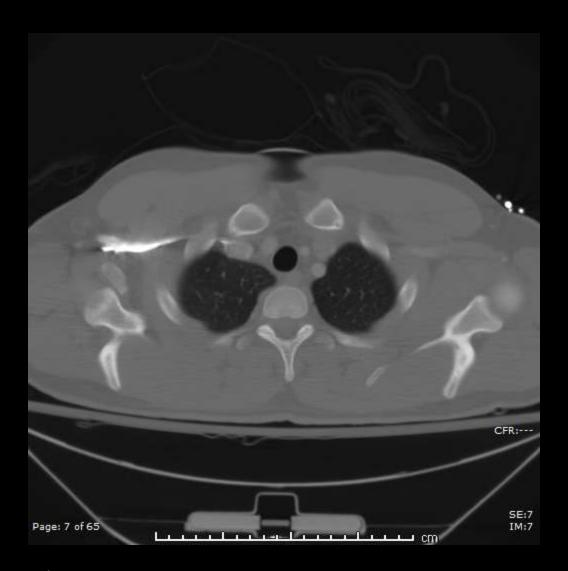

26 year-old male s/p MCC going 30 mph

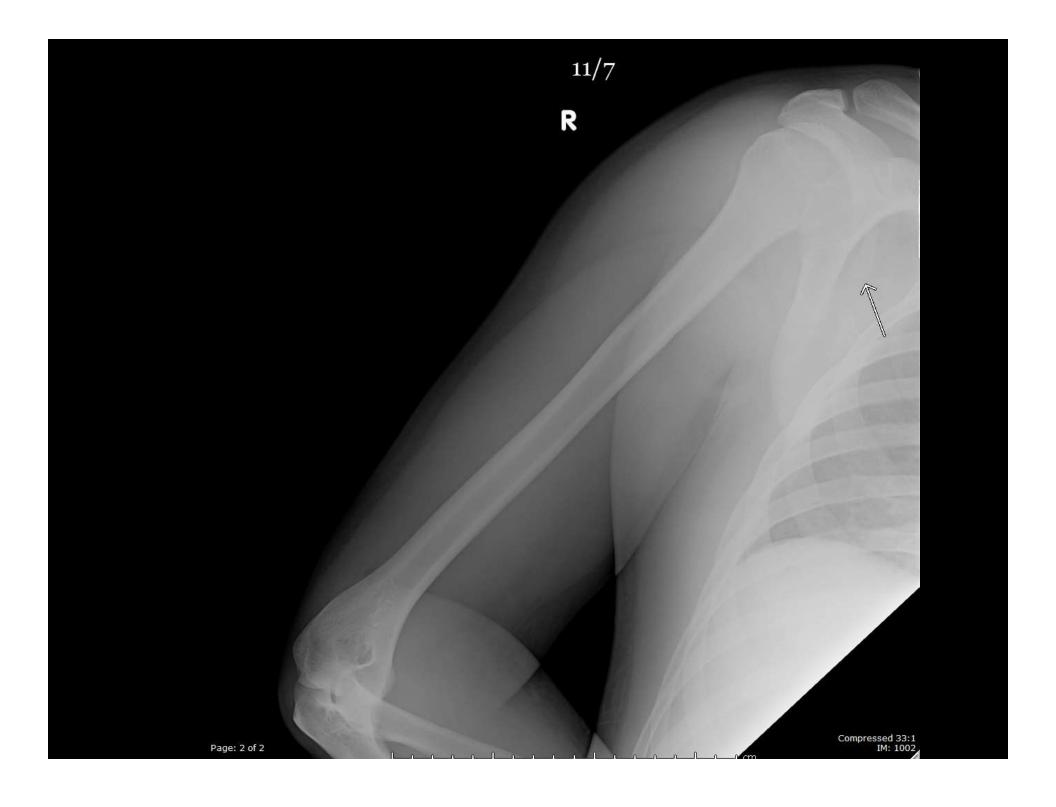

Pectoralis/Latissimus Dorsi Avulsion

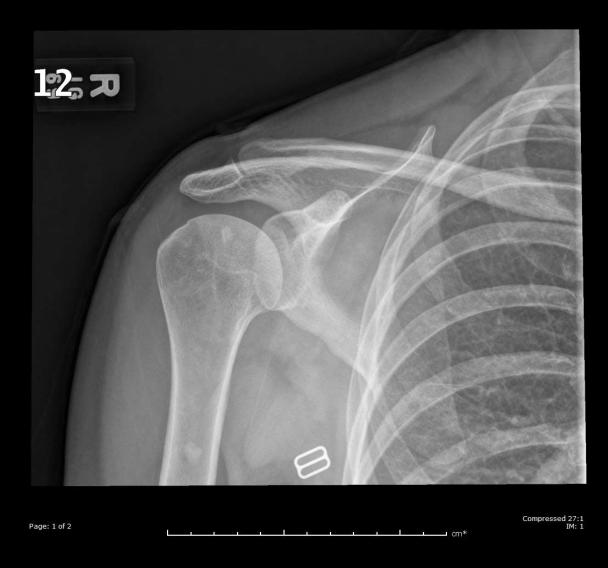

46-year old with arm pain after exercising

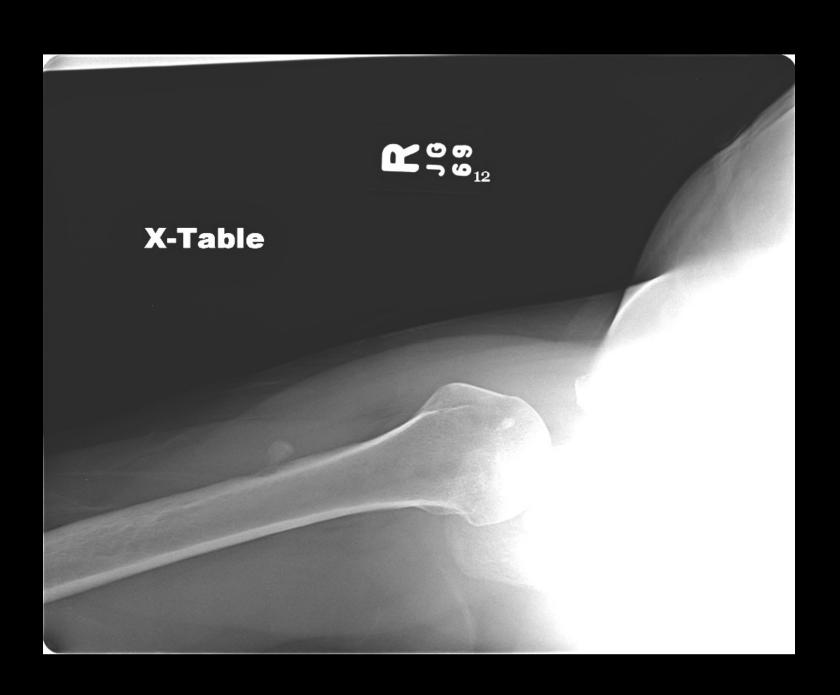

Thank you

- Anil Dutta, UT Health San Antonio,
 Orthopaedic Surgery
- Nicholas Beckmann, UT Health Houston, Radiology
- Susanna Spence, UT Health Houston, Radiology