Common Orthopaedic Conditions of the Shoulder in Weekend Warriors

Christopher V. Bensen, M.D.

A PA's Guide to the Musculoskeletal Galaxy June 24-26, 2021 Virtual



Disclosures

- Partner, Keys Medical Group
- Medical Staff, Lower Keys Medical Center
 - ✤ Key West, Florida
- No corporate affiliation, interests, or royalties
- bensencv@gmail.com
- 828-773-9227



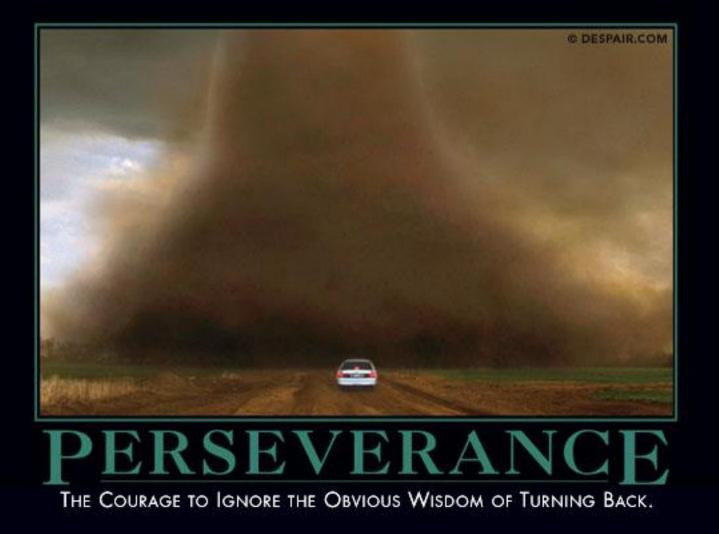



Objectives

- Know how to properly evaluate a patient with shoulder injury or other symptoms
- Formulate an appropriate differential diagnosis based on history and PE findings
- Recommend initial treatment plans for patients with shoulder impingement, rotator cuff disease, adhesive capsulitis, and glenohumeral arthritis



Introduction

- Shoulder anatomy
- Shoulder impingement
- Rotator cuff disease
- Rotator cuff arthropathy
- SLAP lesions
- Adhesive capsulitis
- Glenohumeral arthritis



"Life may not begin at 40, but it certainly doesn't have to end there"









Rotator Cuff

Four muscles/tendons covering scapula

Supraspinatus
Infraspinatus
Subscapularis
Teres minor

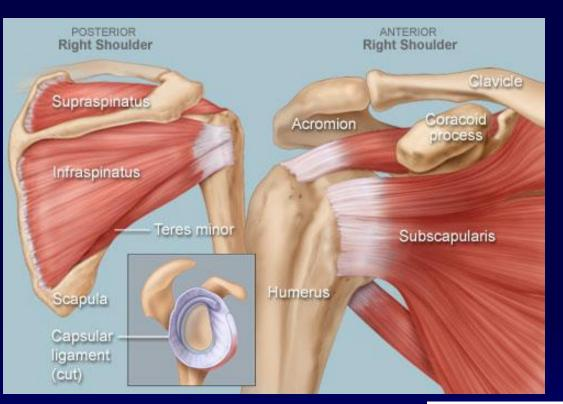



Case #1

- 58yo RHD male avid tennis player presents with a 3 month h/o right shoulder pain
- Localized deep and lateral
- Increased with overhead serves
- Partially relieved by rest and NSAIDs



Case #1

- Exam reveals painful arc of motion in forward elevation and abduction
- No rotator cuff atrophy
- TTP over lateral subacromial bursa
- Positive Neer and Hawkins signs
- Mild weakness in abduction and ER





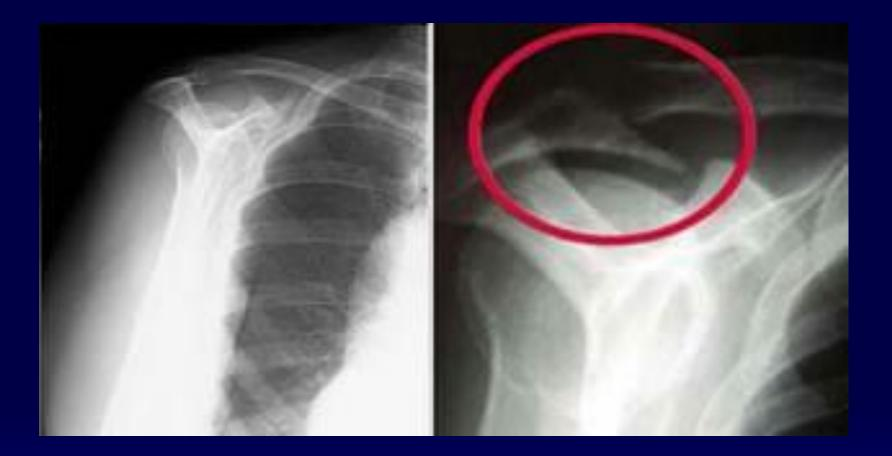





Diagnosis?



- Most common overuse problem in the shoulder in the older overhead athlete
- Compression of subacromial bursa and/or rotator cuff tendons between humeral head and undersurface of the acromion
- Subacromial bursitis
- Rotator cuff tendinitis



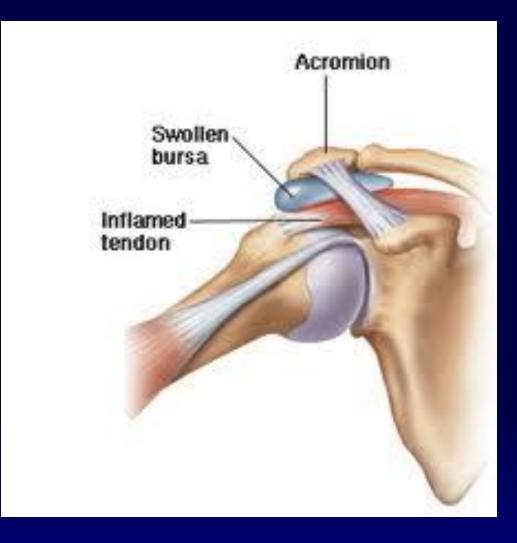



Treatment

- Rest from aggravating factors
- NSAIDs
- Consider cortisone Injection
- Physical therapy for RC strengthening
- Surgical decompression
 - Partial bursectomy
 - Acromioplasty



Shoulder Force Couple

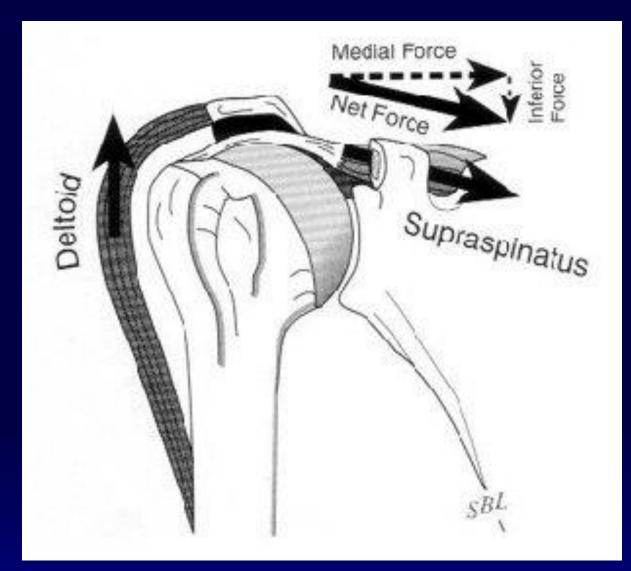



Subacromial Decompression

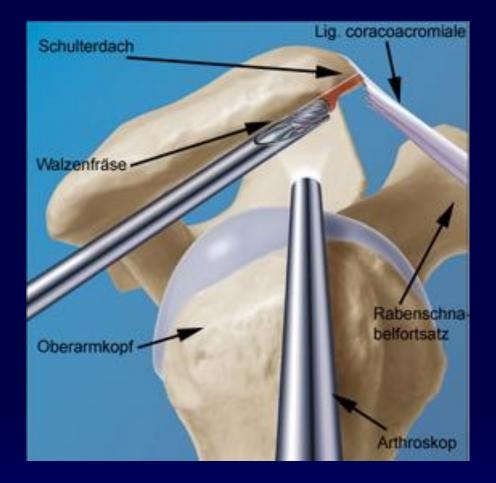

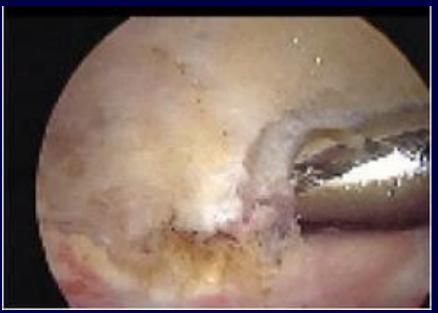



Increased risk of rotator cuff disease

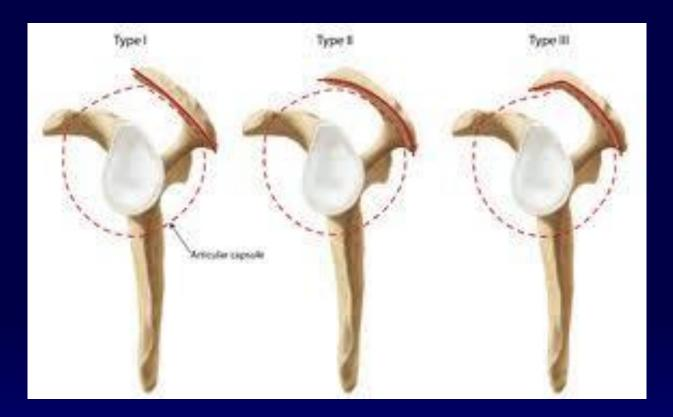

Bigliani et al. Orthop Trans 1986



Rotator Cuff Tears

- Most often chronic, degenerative tears or acute-on-chronic presentations
- Initial symptom may be pain only
- Many have few other symptoms
- Ultimately results in weakness as tear worsens and RC muscle atrophy occurs



Rotator Cuff Tears

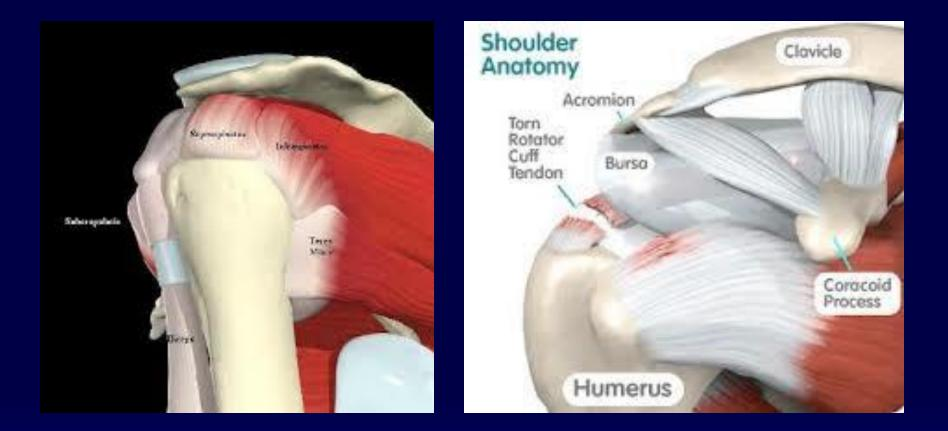



Rotator Cuff - Exam

- Painful ROM, especially ABER
- Positive Neer and Hawkins signs
- Muscle atrophy
- Weakness in ABER
- Drop arm sign
- ER lag
- Hornblower's sign

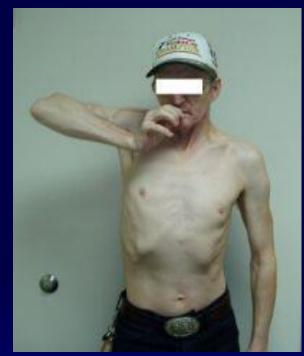



Rotator Cuff - MRI

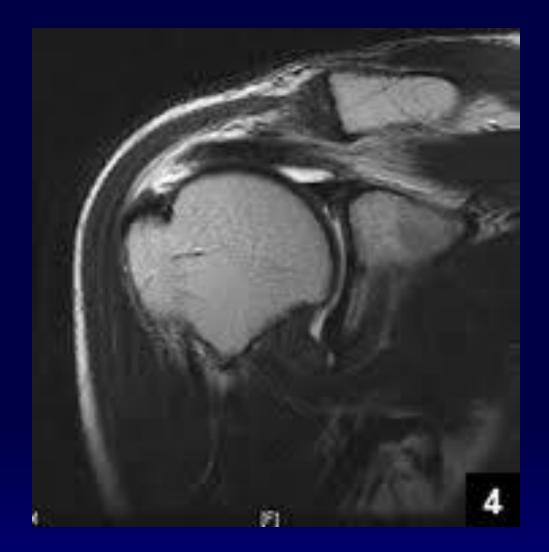



Rotator Cuff Tears

- Initial treatment may be the same as that for subacromial impingement
- Many tears slowly progress and worsen
- Arthoscopic or mini-open rotator cuff repair is often the treatment of choice
- Advanced RC disease often results in secondary glenohumeral DJD
- Rotator cuff arthropathy



Rotator Cuff Repair

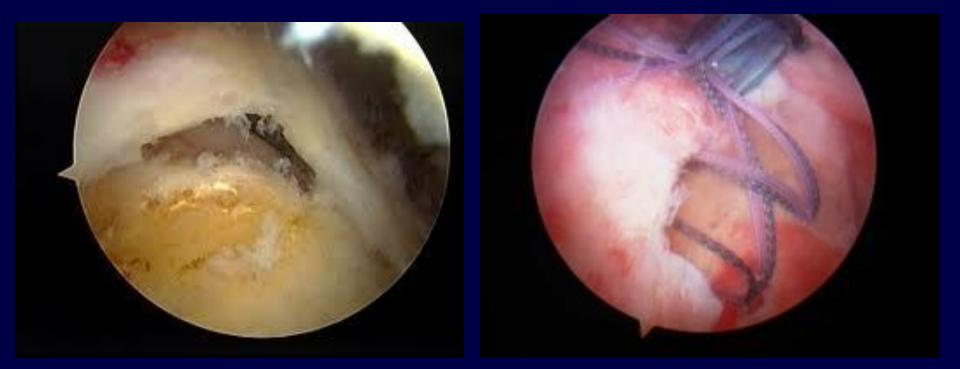



RCT Progression

- Does every patient with a full thickness RCT need a repair?
- Do rotator cuff tears get bigger over time?
- What factors suggest tears will worsen?
 \$47% total
 - Full thickness
 - Medium tears
 - Smokers

Yamamoto et al. Am J Sports Med, 2017.



Biologics

- Growth factors (Platelet-rich plasma)
- Interpositional grafts
- Scaffolds
- Patches



Platelet-Rich Plasma

- Peripheral blood drawn from patient, centrifuged, plasma buffy coat collected
- Re-injected at site of injury
- Growth factors present in supraphysiologic concentrations
- Some studies have shown improved healing rates
- Others show no SSD vs. saline injections



Platelet-Rich Plasma

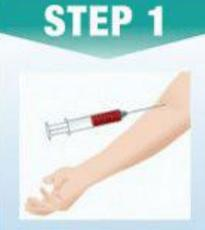

Collecting Blood A small amount of blood (30-60ml) is drawn from the patient's arm.

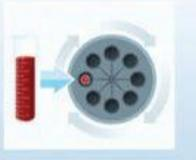

STEP 2

Separating the Platelets

The blood goes for a "spin" in a centrifuge separating the platelets from the rest of the blood.

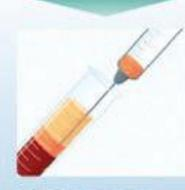

STEP 3

Platelet-Rich Plasma The patient's own plateletrich plasma is now extracted from the test tube.

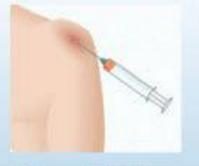

STEP 4

Return of PRP to the Patient

The plasma is injected into the injured area or infiammed tissue.



Biologics

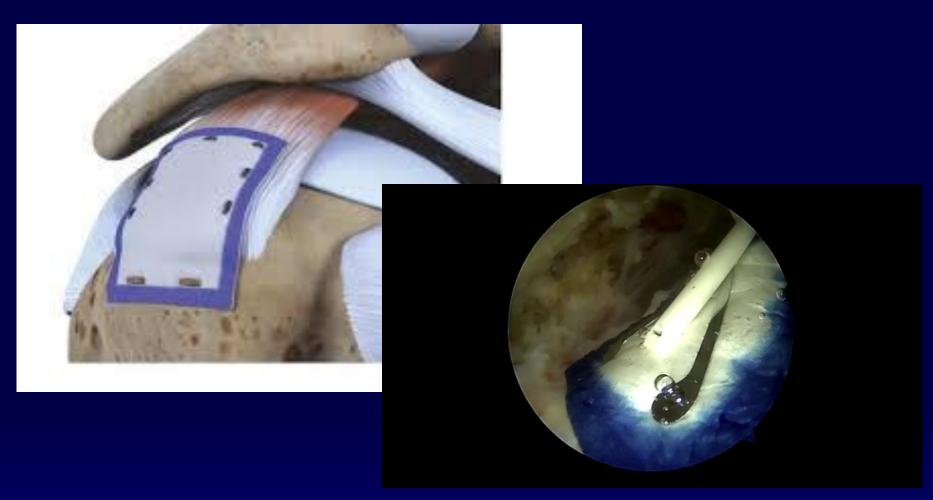



Case #2

- 78yo RHD retired male presents with a 6 month h/o right shoulder pain
- Associated weakness
- Interfering with ADLs
- Not sleeping well







Diagnosis?

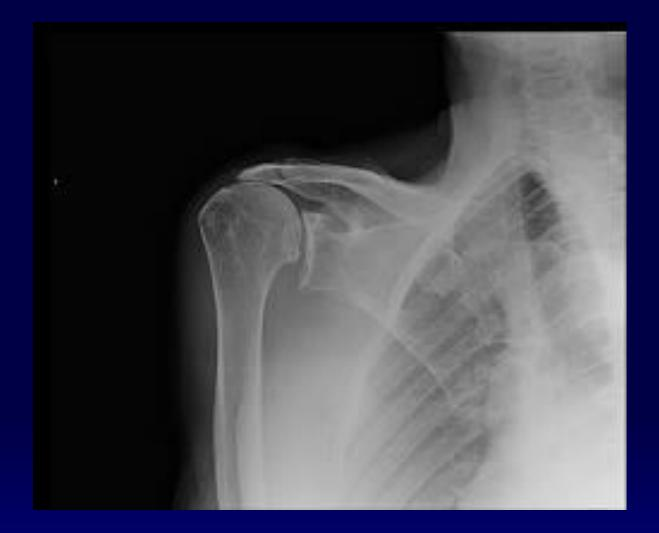



Rotator Cuff Arthropathy

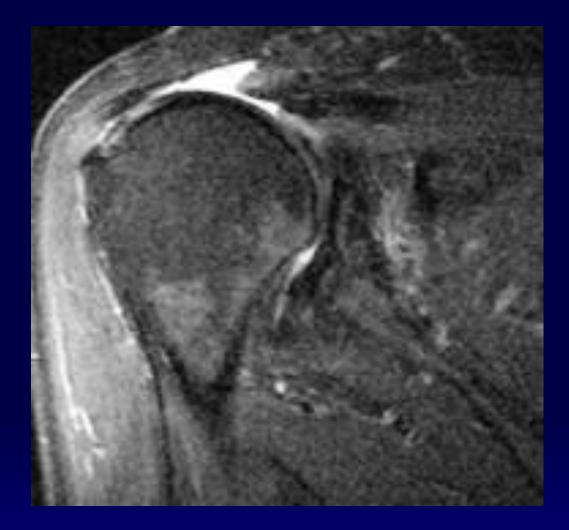



Rotator Cuff Arthropathy

- Growing problem
- Failed RC repair
- Neglected RC tear
- Loss of depressing force of cuff
- Superior migration of humeral head
- Deltoid shortens, becomes weak
- Pseudoparalysis



Shoulder Force Couple





Rotator Cuff Arthropathy

- Conservative treatment
 - PT
 - Pain management
 - Cortisone injections
 - Activity modification
- Surgical Management
 - Reverse TSA
 - SCR
 - Biceps tenotomy!

Boileau et al. J Bone Joint Surg, 2007.



Superior Capsular Reconstruction

- Described by Mihata with fascia lata
- Recent use of acellular dermal allograft
- Arthroscopic procedure
- Restores tether/fulcrum to prevent superior migration of humeral head
- Limited experience
- May reverse pseudoparalysis over time!

Burkhart et al. Arthroscopy, 2019.



Superior Capsular Reconstruction

- 10 Pts with complete SS/IS tears
- Tears > 5cm
- AFE <45 degrees
- Full PFE
- F/U at 1 year
- Avg AFE 159 degrees!
- Improved pain, AER, ASES scores Burkhart et al. Arthroscopy 2019



Superior Capsular Reconstruction

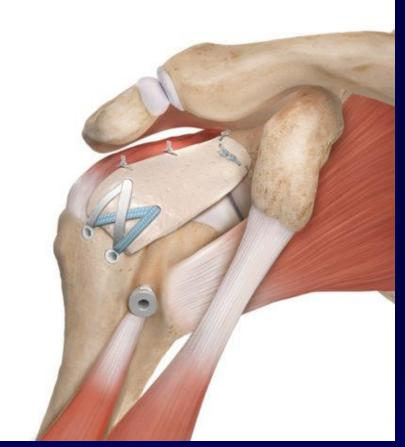

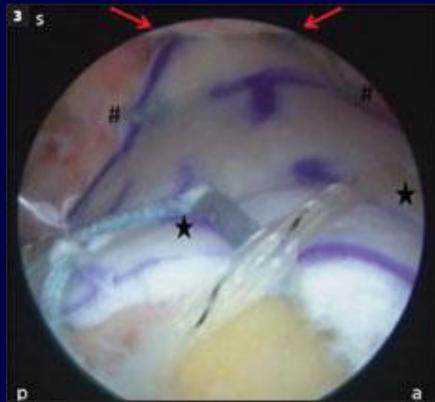



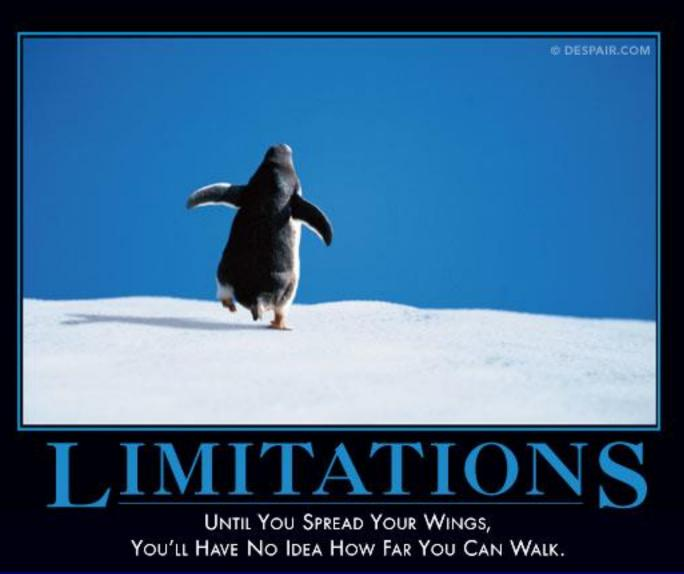



Reverse Shoulder Arthroplasty

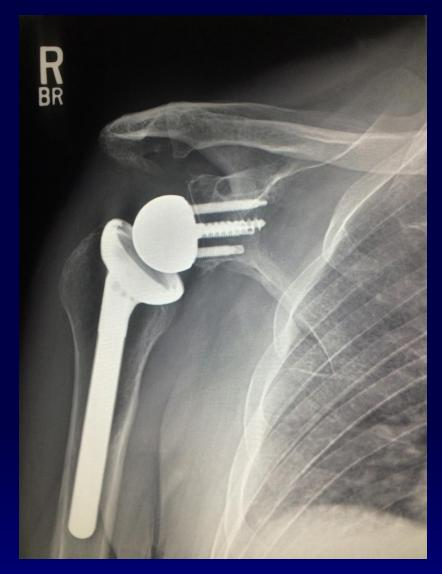







- 62yo LHD female golfer presents with 1 year h/o left shoulder pain
- Localized deep and radiates down the front of her upper arm
- Aggravated by driving golf balls
- Pain with lifting objects in front



- Exam reveals a positive O'Brien's test and positive biceps load test
- No significant weakness
- Plain x-rays normal
- Any other studies?





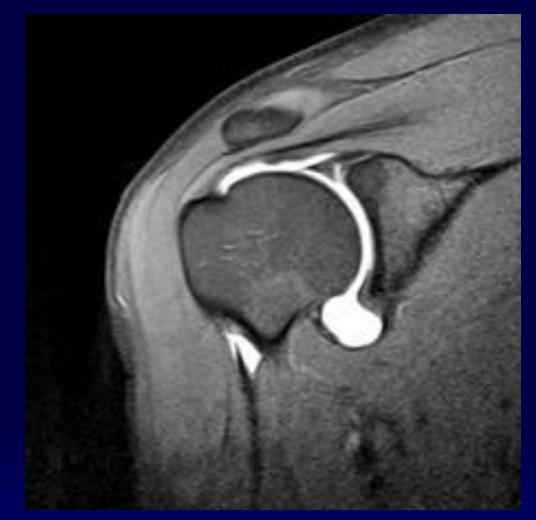





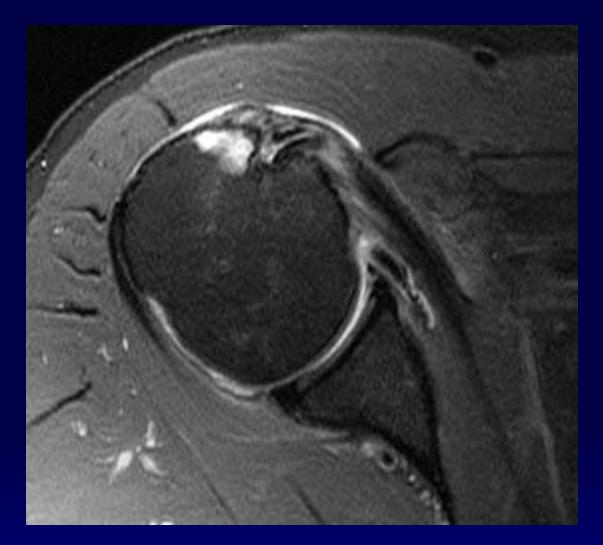





Diagnosis?



SLAP Lesion/Biceps Tendinitis

- Commonly associated in Pts>40
- Treatment options
 * SLAP repair
 * Biceps tenodesis
 * Biceps tenotomy



SLAP Lesion/Biceps Tendinitis

SLAP Repair

- Can achieve good results
- Higher complications-Stiffness!!!
- Lower healing rates
- Pain from associated biceps pathology

Cumulative evidence supports labral debridement and/or biceps tenotomy Abbot et al. Am J Sports Med 2009 Erickson et al. Am J Sports Med 2015



SLAP Lesion/Biceps Tendinitis

- Biceps Tenodesis
 - Detach long head of biceps from glenoid
 - Debride SLAP lesion
 - Reattach LHB to humerus
 - In bicipital groove
 - Subpectoral humerus

Gottschalk et al. Am J Sports Med 2014



Biceps Tenodesis

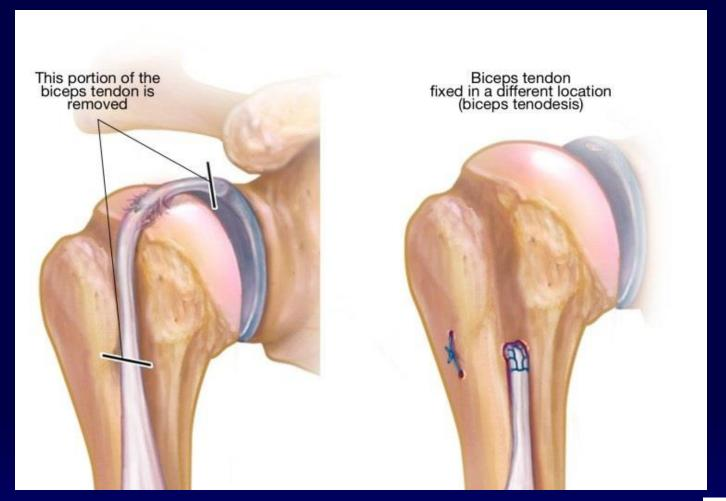



Biceps Tenodesis

- Time consuming
- Additional incision
- Additional implant
- Complications
- Is it really necessary?

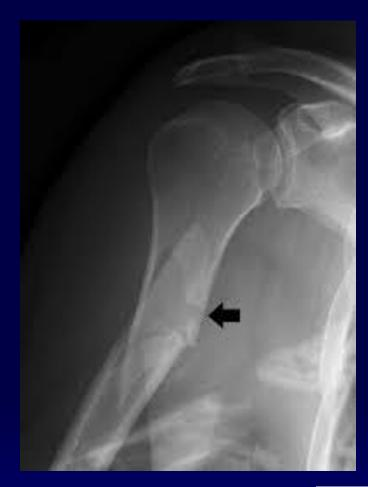



Biceps Tenotomy

- Faster
- No extra costs
- Minimal weakness
 20% supination loss
 8-20% flexion loss
- Popeye deformity
- "Biceps Killers"

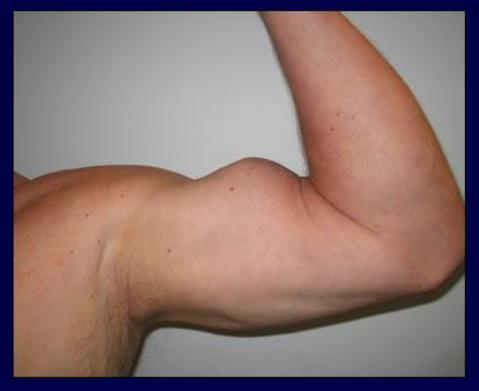

Boileau et al. J Bone Joint Surg 2007



- 65yo RHD retired female presents with 6 month h/o right shoulder pain
- Gradual worsening after a fall on right side
- Associated stiffness
- Pain at end of day not as bad as prior
- Difficulty dressing herself



Physical Exam
AROM: FE 100, ER 30, AER 45, AIR 30
PROM nearly the same
Positive O'Briens
No instability
Motor exam normal





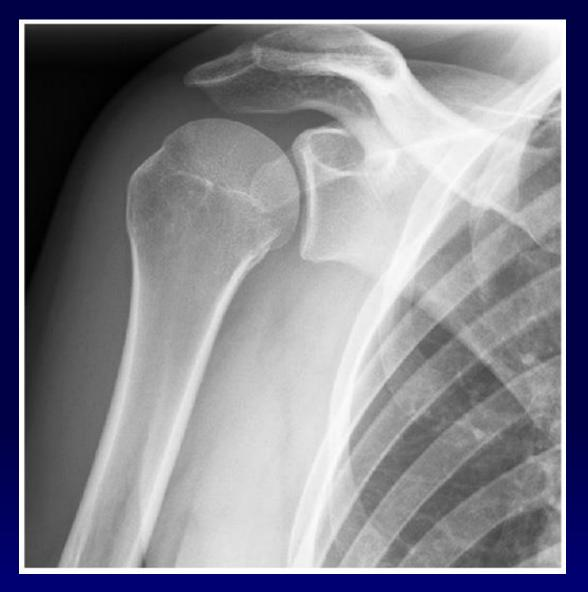



- Any other studies?
- Diagnosis?



Adhesive Capsulitis

- Common cause of pain and stiffness
- Posttraumatic
- Diabetic
- Idiopathic
- Pain, stiffness, resolution phases
- Self limiting



Adhesive Capsulitis

Conservative Management Physical Therapy NSAIDs vs. steroids Cortisone injection **Operative Management** Manipulation under anesthesia Arthroscopic capsular release



- 65yo RHD retired male presents with 6 month h/o right shoulder pain
- Localized deep and has associated stiffness as well as grinding sensation
- Pain at end of day
- Difficulty sleeping



Physical Exam

 AROM: FE 140, ER 30, AER 60, AIR 45
 Moderate crepitance
 Slight cogwheeling
 No instability
 Motor exam normal





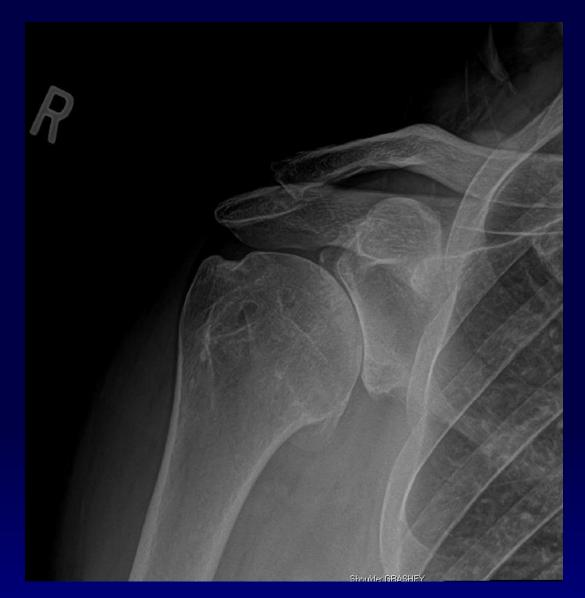



Conservative Management

- NSAIDs
- Physical therapy
- Cortisone injections
- Activity modification





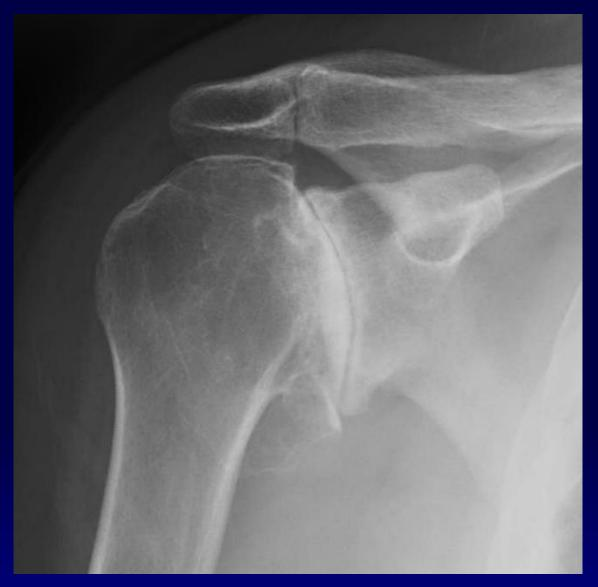



A chance to cut is a chance to cure. The only way to heal is... surgical steel!



Surgical Options

- Arthroscopic debridement
- Meniscal Allograft
- Hemiarthroplasty
- "Ream and Run"
- Total Shoulder Arthroplasty



Arthroscopy

- Limited role in advanced DJD
- Loose body removal
- Debridement of osteophytes
- Short term relief
- Recurrent pain



Meniscal Allograft

- Technically challenging
- Less invasive than arthroplasty
- Partial pain relief
- Does not address humeral side unless combined with hemiarthroplasty

Ball et al. Tech Shoulder Elbow Surg, 2001.



Meniscal Allograft

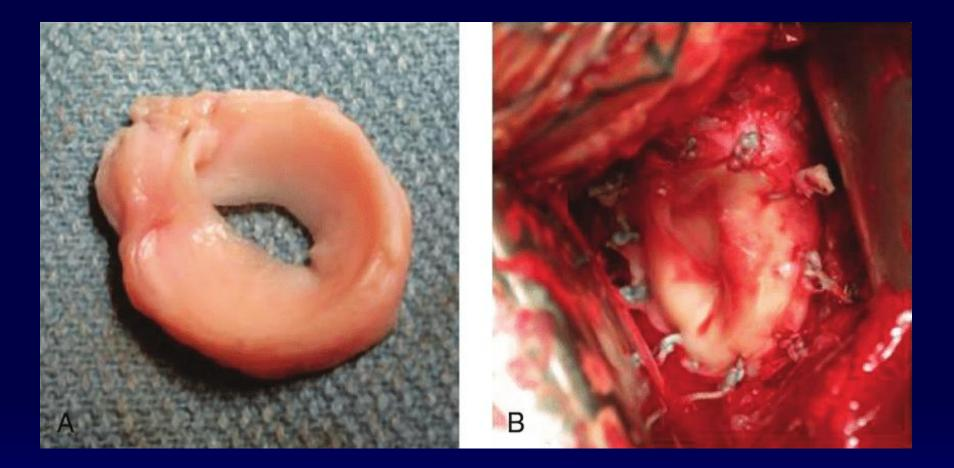



Hemiarthroplasty

- Resurface humeral side
- Easier, less invasive than TSA
- Lower complication rate
- Doesn't address glenoid side
- Higher reoperation rate vs. TSA Aldinger et al. Int Orthop, 2010.



Hemiarthroplasty

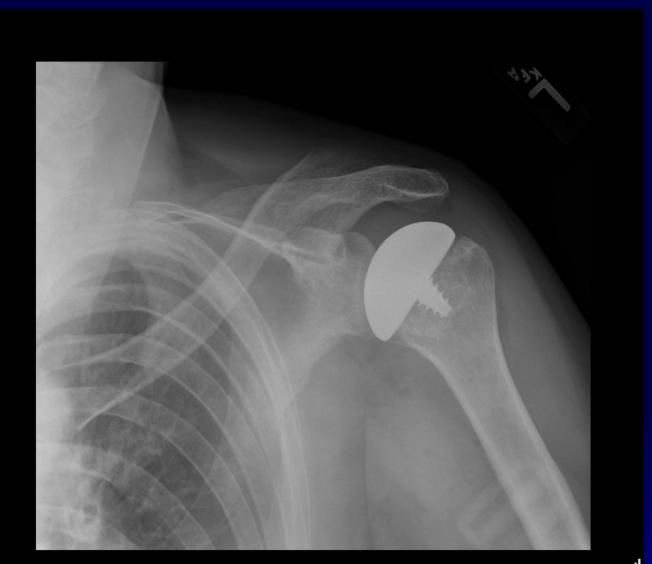



Ream and Run

- Hemiarthroplasty
- Ream glenoid to remove cartilage, spurs
- Creates smooth concavity
- Option for higher demand Pts

Matsen et al. Int Orthop, 2019



Ream and Run

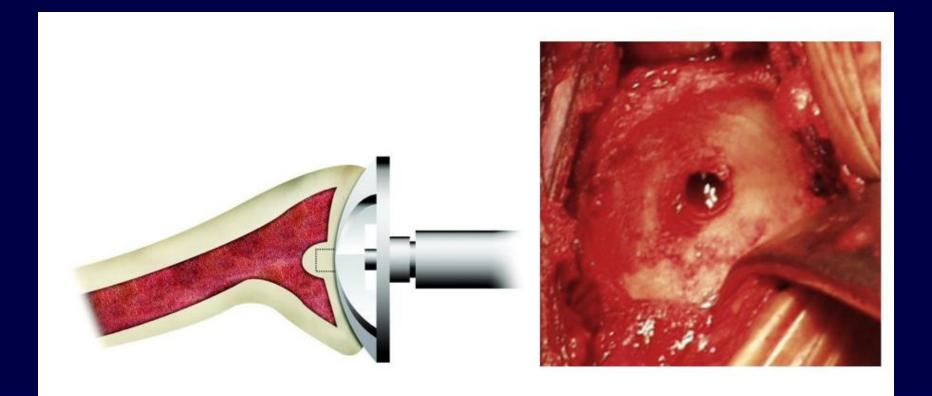



Total Shoulder Arthroplasty

- Remains gold standard for advanced DJD
- Best pain relief
- Glenoid loosening concerns



Total Shoulder Arthroplasty

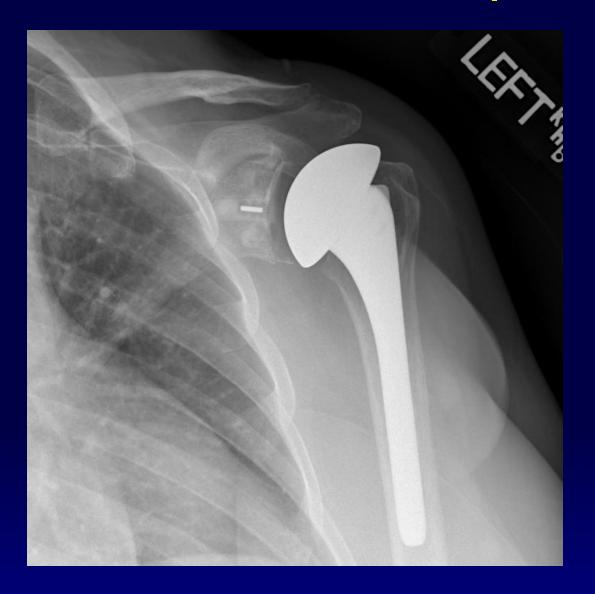



Questions?



Thank You! bensencv@gmail.com 828-773-9227