# Hand Trauma Essentials

Nicole Schwensow, MPAS, PA-C, DFAAPA

Mary Lanning Hospital, Hastings, Nebraska

### Disclosures

Non-Declaration Statement: I have no relevant relationships with ineligible companies to disclose within the past 24 months. (Note: Ineligible companies are defined as those whose primary business is producing, marketing, selling, re-selling, or distributing healthcare products used by or on patients.)

# Objectives

At the conclusion of this session, the learner will be able to:

- Review important hand anatomy.
- Summarize the key components of a good hand examination.
- Discuss several common hand injuries and the initial emergency management of these injuries.
- Identify important potential complications of these common hand injuries.

# Hand Trauma Background <sup>3</sup>

- 11 20 % of all ED visits in the US.
- Contusions and fractures are the most common hand injury.
- Of all work accidents in the US, the most common are lacerations and fractures of the fingers.
- Cost of injury is quite high.

### Relevant History

- Dominant hand.
- Mechanism of injury.
- Hazardous material exposure.
- History of immunocompromise.
- Smoking history.
- Prior injury to the hand.
- Tetanus immunization status if applicable.

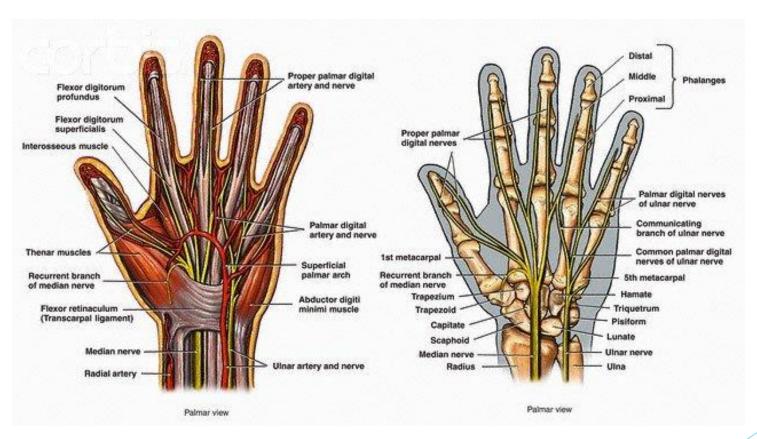

https://www.quora.com/What-peculiarities-of-the-anatomy-of-hands-should-be-taken-into-focus-for-improving-the-drawing-of-hands

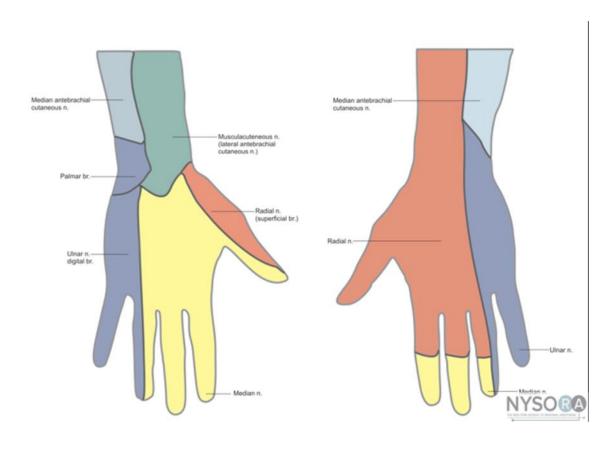

	Motor supply	Sensory territory
MEDIAN	Thenar muscles:  abductor pollicis brevis flexor pollicis brevis (with ulnar) opponens pollicis lumbricals to index and middle fingers	
ULNAR	Flexor carpi ulnaris Flexors of distal phalanx of ring and little fingers  All intrinsic hand muscles except the thenar group above	My CM
RADIAL	Triceps Brachioradialis Supinator  All extensors of wrist, thumb and fingers	M

https://www.pinterest.com/ pin/511088257685499377/

## **Hand Examination**

Key components of a good hand examination

### **Hand Examination**

- Inspection
- Palpation
- Neurovascular examination
  - Sensation
  - Motor
  - Vascular
- Special tests
  - ► <a href="https://www.orthobullets.com/hand/6008/physical-exam-of-the-hand">https://www.orthobullets.com/hand/6008/physical-exam-of-the-hand</a>

### **Hand Examination**

#### Inspection

- Skin
- Circulation
- Deformity
- Muscular atrophy
- Swelling

#### **Palpation**

- Masses
- Tenderness to palpation
- Joint effusion
- Temperature

### Hand Examination: Neurovascular

#### ► Radial nerve

- Sensory
- Motor: extension of wrist and digits
  - ► Thumb IP joint extension against resistance

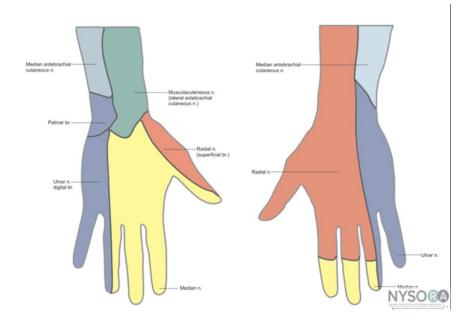

### Hand Examination: Neurovascular

#### Median Nerve

- Sensory
- Motor: recurrent motor branch
- Motor: anterior interosseous branch

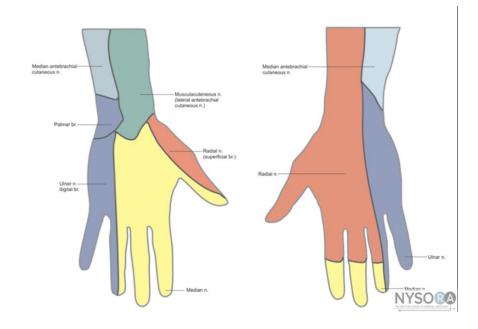

### Hand Examination: Neurovascular

#### ► Ulnar Nerve

- Sensory
- ► Motor: cross the fingers OR
- Motor: abduct fingers against resistance

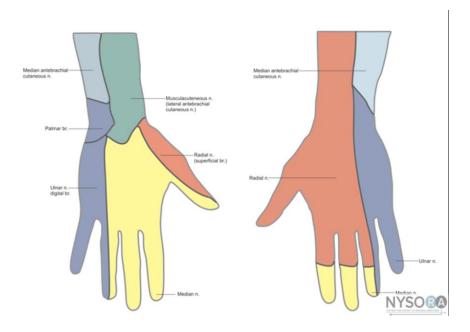

### Hand Examination: Wounds

- Anesthetize!
  - Local
  - Digital block
  - Avoid epinephrine on the fingers
- Explore to bloodless base.

# Digital Block

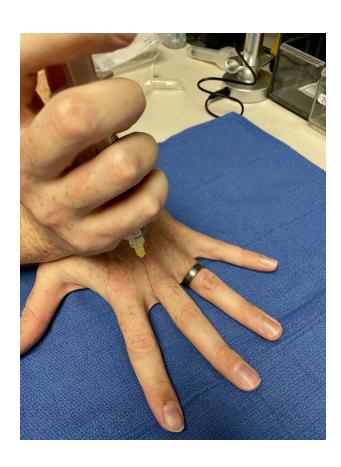

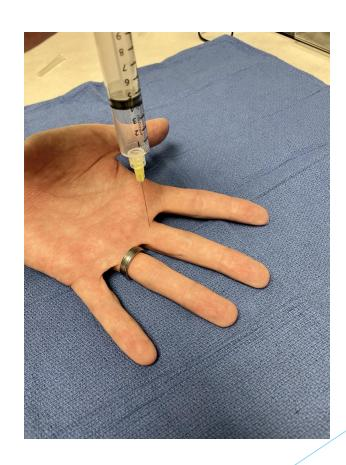

# Common Hand injuries

### **Common Hand Injuries**

- Fractures and dislocations
- Subungual hematoma
- Lacerations
- Foreign bodies
- High pressure injection injuries
- Avulsion, amputation and degloving injuries
- Compartment syndrome
- Burns

### Hand Fractures and Dislocations

- Closed fracture
- Open fracture
- Dislocation

## Radiology Pearls

- Ideally get more than one view for Xray.
- If you're unsure, see if you can get a radiologist to read.
- Compare to old films if available.
- ▶ If there's bony tenderness and you don't see a fracture, consider splinting.
- Always advise your patients that additional films may be indicated.

### Closed Fracture Hand

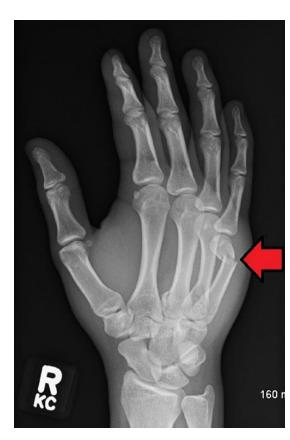

https://en.wikipedia.org/wiki/Boxer%27s\_fracture

#### **Closed Fracture**

#### Initial Management

- Pain management.
- Reduce fracture if indicated.
- Splint.
- ► RICE
- Follow up with orthopedist.

#### Potential Acute Complications

- Neurovascular compromise.
- Compartment syndrome.
- Refer to hand specialist.

# Open Fracture Hand <sup>5</sup>

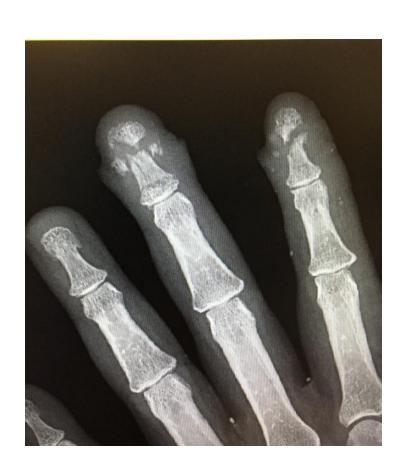

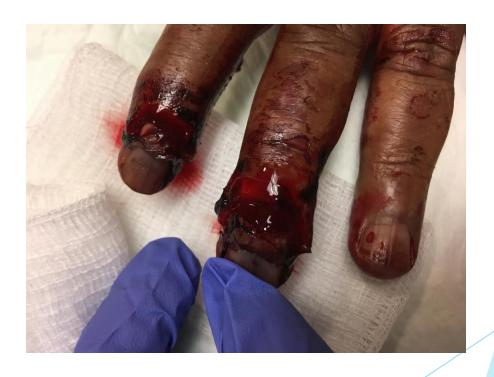

# Open Fracture Hand <sup>5</sup>

#### Initial Management

- Update Tdap as indicated.
- Pain control.
- Antibiotics.
- Close and splint as indicated.

#### Potential Acute Complications

- Neurovascular compromise.
- Non healing wounds, loss of digit.
- Osteomyelitis.
- Refer to hand specialist.

### Dislocation Phalanx

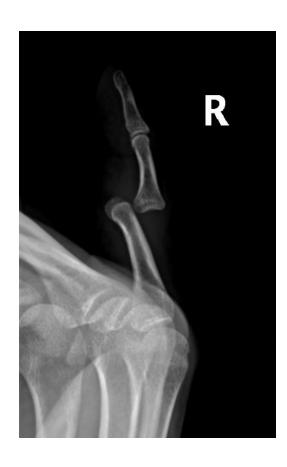

- Pain control.
- Reduce dislocation.
- Splint.
- RICE.
- Follow up with orthopedics.
- Neurovascular compromise.
- Compartment syndrome.
- Refer to hand specialist.

<u>"File:Dislocated Finger XRay.png"</u> by <u>Mdumont01</u> is licensed under CC BY-ND 2.0

# Subungual Hematoma Finger <sup>1</sup>

- Very painful due to pressure that builds up under the nail.
- Initial management
- Potential acute complications
  - Nail avulsion
  - Permanent nail deformity
  - Infection
  - Refer to hand specialist.

## Subungual Hematoma Trephination

- Indicated for acute presentation.
- Anesthesia?
- Clean area. Avoid alcohol or chlorhexidine if using cautery.
- Cautery vs 18 gauge needle.
- Dry dressing.
- Follow up with PCP.
- Potential acute complications: pain, infection, bleeding.

# **Laceration Finger**

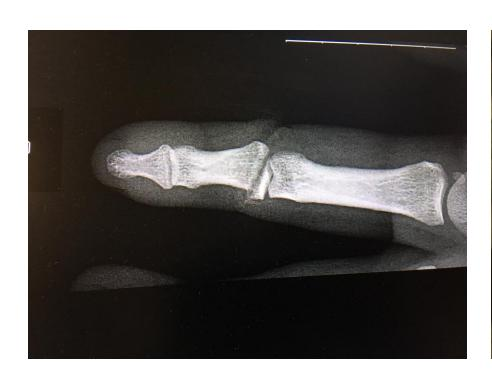

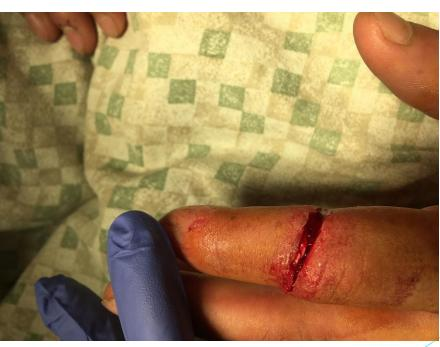

### Lacerations of the Hand

#### Initial Management

- Pain control.
- Explore to bloodless base.
- Xray if indicated.
- Tdap
- Wound closure.
- Splint if necessary.

#### Potential Acute Complications

- Dehiscence of wound.
- Infection.
- Neurovascular compromise.
- Refer to hand specialist.

# Foreign Bodies of the Hand



https://www.saltstrong.com/articles/100-reasons-to-replace-your-treble-hooks/



https://www.youtube.com/watch?v=cF4cpty7L3k

# Foreign Body - Fish Hook

#### Immediate Management

- Pain control.
- Tdap
- Image if necessary.
- Remove foreign body.
- Antibiotics if indicated.

#### Potential Acute Complications

- Neurovascular compromise.
- Infection.
- Refer to hand specialist.

# Foreign Body of the Hand

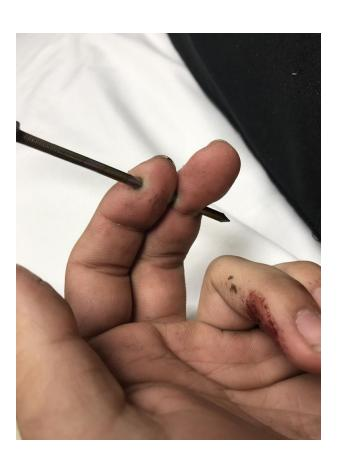

# Hand High Pressure Injection Injuries

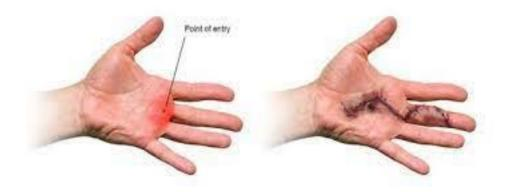

https://www.jseasy-safety-software.com/us/hydraulic-safety

### High Pressure Injection Injuries

#### Initial Management

- Pain control.
- Tdap.
- Hand or ortho consultation.
- Imaging of hand.
- ► IV antibiotics.

#### Potential Acute Complications

- Neurovascular compromise.
- Infection.
- Compartment syndrome.
- Refer to hand specialist.

# Avulsion, Amputation, and Degloving Injuries of the Hand

#### Initial Management

- Pain control.
- ► Tdap.
- Wound dressing for simple avulsion.
- Specialty consultation for degloving or amputation.
- Possible transfer to higher level of care.

#### Potential Acute Complications

- Neurovascular compromise.
- Deformity.
- Disability.
- Wound infection.
- Refer to hand specialist.

# **Avulsion and Amputation Injury**

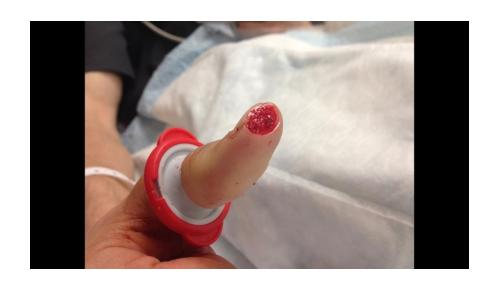

https://www.youtube.com/watch?v=0i7jYg2x\_D0

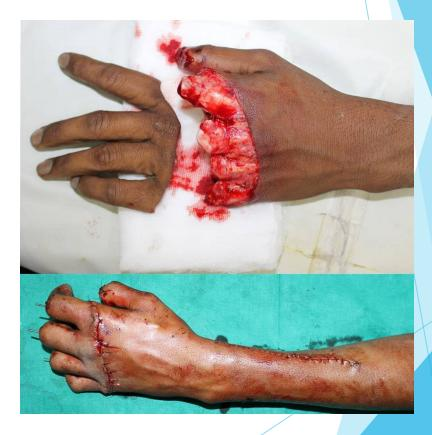

https://www.reddit.com/r/medizzy/comments/8kz ph4/finger\_amputation\_injury/

# Near Avulsion Injury

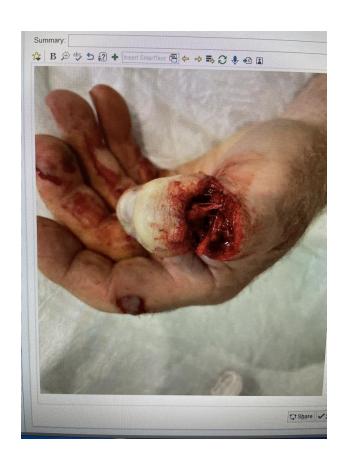

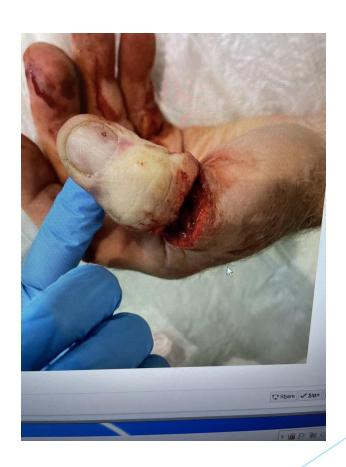

# Degloving Injury of the Hand

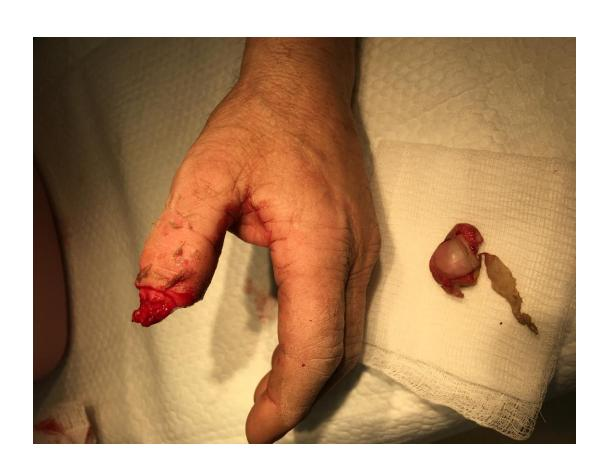

### **Hand Trauma**

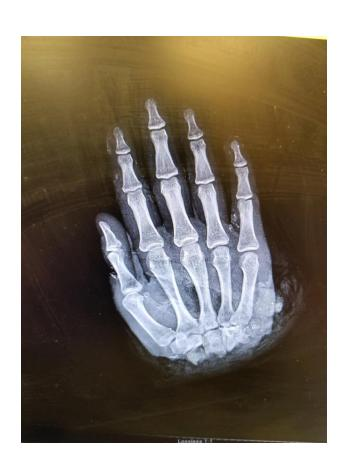

- What's your diagnosis?
- What are your next steps?

# Compartment Syndrome Hand

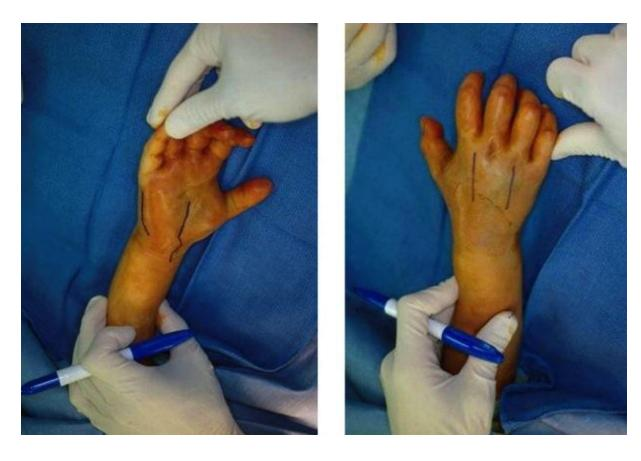

https://www.orthobullets.com/trauma/1064/hand-and-forearm-compartment-syndrome

### Compartment Syndrome Hand

#### Immediate Management

- Pain control.
- Tdap.
- Specialty consultation.
- Imaging as indicated.

#### Potential Acute Complications

- Neurovascular compromise.
- Loss of function.
- Muscle necrosis leading to required amputation.
- Disability.
- Refer to hand specialist.

### Burns of the Hand

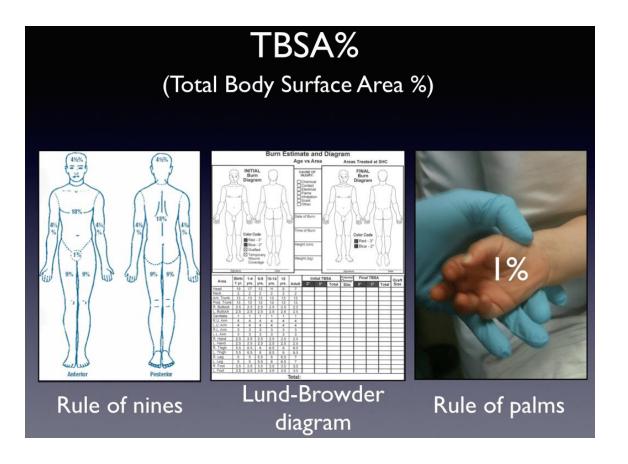

https://lacerationrepair.com/other-topics/burns/burns-part-ii-tbsa-assessment-burn-apps/

### Burns of the Hand 8

#### Immediate Management

- Cooling.
- Pain control.
- Tdap.
- Burn center consultation.
- Burns suspicious for abuse:
  - Scald burn with clear demarcation.
  - Burns in the shape of an object.

#### Potential Acute Complications

- Secondary infection.
- Disability.
- Higher risk for comorbid conditions.
- Refer to burn specialist / burn center.

#### Take Home Points

- Always perform a complete history and physical examination and look for risk factors for complications.
- Always consider performing a radiograph if indicated. 2-3 views are better than a single view.
- Many hand injuries can be treated in the acute setting but always consider referral to a specialist due to high risk of disability with hand injuries.
- Always consider potential complications and provide good follow up instructions for patients with injuries discussed in this lecture.

#### References

- 1. Fastle, Rebecca K and Bothner, Joan MD. (Jan 2022) Subungual Hematoma. Retrieved on 2.27.2022 from UpToDate.com
  <a href="https://www.uptodate.com/contents/subungual-hematoma?search=subungual%20hematoma&source=search\_result&selectedTitle=1~26&usage\_type=default&display\_rank=1#H3">https://www.uptodate.com/contents/subungual-hematoma?search=subungual%20hematoma&source=search\_result&selectedTitle=1~26&usage\_type=default&display\_rank=1#H3</a>
- 2. Gragossian, A. et al. (March 20,2017). The Hand: An Expedited Examination and Key Points Regarding ED Diagnoses. *EM Docs*. Retrieved on 9.23.2020 from http://www.emdocs.net/hand-expedited-examination-key-points-regarding-ed-diagnoses/
- Junqueira, G. et al. (Nov-Dec 2017). Incidence of Acute Trauma on Hand and Wrist: A Retrospective Study. *Acta Ortopedica Brasileira*. Retrieved on 9.24.2020 from https://www.ncbi.nlm.nih.gov/pmc/articles/PMC5782866/
- 4. Saladino, Richard A et al. (Feb 27, 2019). Management of Fingertip Injuries. Retrieved on 11.11.202 from UpToDate.com. <a href="https://www.uptodate.com/contents/management-of-fingertip-injuries?search=nail%20bed%20laceration&source=search\_result&selectedTitle=1~9&usage\_type=default&display\_rank=1">https://www.uptodate.com/contents/management-of-fingertip-injuries?search=nail%20bed%20laceration&source=search\_result&selectedTitle=1~9&usage\_type=default&display\_rank=1">https://www.uptodate.com/contents/management-of-fingertip-injuries?search=nail%20bed%20laceration&source=search\_result&selectedTitle=1~9&usage\_type=default&display\_rank=1">https://www.uptodate.com/contents/management-of-fingertip-injuries?search=nail%20bed%20laceration&source=search\_result&selectedTitle=1~9&usage\_type=default&display\_rank=1">https://www.uptodate.com/contents/management-of-fingertip-injuries?search=nail%20bed%20laceration&source=search\_result&selectedTitle=1~9&usage\_type=default&display\_rank=1">https://www.uptodate.com/contents/management-of-fingertip-injuries?search=nail%20bed%20laceration&source=search\_result&selectedTitle=1~9&usage\_type=default&display\_rank=1">https://www.uptodate.com/contents/management-of-fingertip-injuries?search=nail%20bed%20laceration&source=search\_result&selectedTitle=1~9&usage\_type=default&display\_rank=1">https://www.uptodate.com/contents/management-of-fingertip-injuries.nail%20bed%20laceration&source=search\_result&search\_resu
- 5. Schmitt, Steven K MD. (Jan 2022). Osteomyelitis Associated with Open Fractures in Adults. Retrieved on 2.27.2022 from UpToDate.com. <a href="https://www.uptodate.com/contents/osteomyelitis-associated-with-open-fractures-in-adults?search-open%20fracture%20antibiotics&sectionRank=1&usage\_type=default&anchor=H7&source=machineLearning&selectedTitle=2~150&display\_rank=2#H7</a>
- Sheth, U. (2016). Physical Exam of the Hand. *Ortho Bullets*. Retrieved on 9.24.2020 from https://www.orthobullets.com/hand/6008/physical-exam-of-the-hand
- 7. Stone, C.K and Humphries, R.L. *Current Diagnosis & Treatment: Emergency Medicine* (8<sup>th</sup> edition). McGraw Hill Education. 2017. (pp 442-465).
- 8. Wiktor, Arek ME et al. Treatment of Minor Thermal Burns. Retrieved on 11.10.2020 from UpToDate.com.

  https://www.uptodate.com/contents/treatment-of-minor-thermalburns?search=burn%20hand&sectionRank=1&usage type=default&anchor=H3&source=machineLearning&selectedTitle=1~150&display rank=1#H4

# Questions?

Thank you for your attention.